CORRECTION Open Access



Correction to: Sirtuin 3 deficiency aggravates contrast-induced acute kidney injury

Qinghai Zhang^{1,2}, Xun Liu², Na li¹, Jihong Zhang², Jianmin Yang^{1*} and Peili Bu^{1*}

Correction to: J Transl Med (2018) 16:313

https://doi.org/10.1186/s12967-018-1690-5

The authors of the original article [1] have found out after publication that an incorrect panel was used in Fig. 2a. This affected the image of Sirt3-KO+loversol ($40 \times$).

These changes don't affect any conclusions of the original paper. The Correct and incorrect figures are shown in this correction article (Figs. 1 and 2). The original article has been updated.

The original article can be found online at https://doi.org/10.1186/s12967-018-1690-5

*Correspondence: yangjianminsdu@163.com; bupeili@medmail.com.cn

¹ The Key Laboratory of Cardiovascular Remodeling and Function
Research, Chinese Ministry of Education, Chinese National Health
Commission and Chinese Academy of Medical Sciences, The State
and Shandong Province Joint Key Laboratory of Translational
Cardiovascular Medicine, Department of Cardiology, Qilu Hospital
of Shandong University, Jinan, China
Full list of author information is available at the end of the article



© The Author(s) 2021. **Open Access** This article is licensed under a Creative Commons Attribution 4.0 International License, which permits use, sharing, adaptation, distribution and reproduction in any medium or format, as long as you give appropriate credit to the original author(s) and the source, provide a link to the Creative Commons licence, and indicate if changes were made. The images or other third party material in this article are included in the article's Creative Commons licence, unless indicated otherwise in a credit line to the material. If material is not included in the article's Creative Commons licence and your intended use is not permitted by statutory regulation or exceeds the permitted use, you will need to obtain permission directly from the copyright holder. To view a copy of this licence, visit http://creativecommons.org/licenses/by/4.0/. The Creative Commons Public Domain Dedication waiver (http://creativecommons.org/publicdomain/zero/1.0/) applies to the data made available in this article, unless otherwise stated in a credit line to the data.

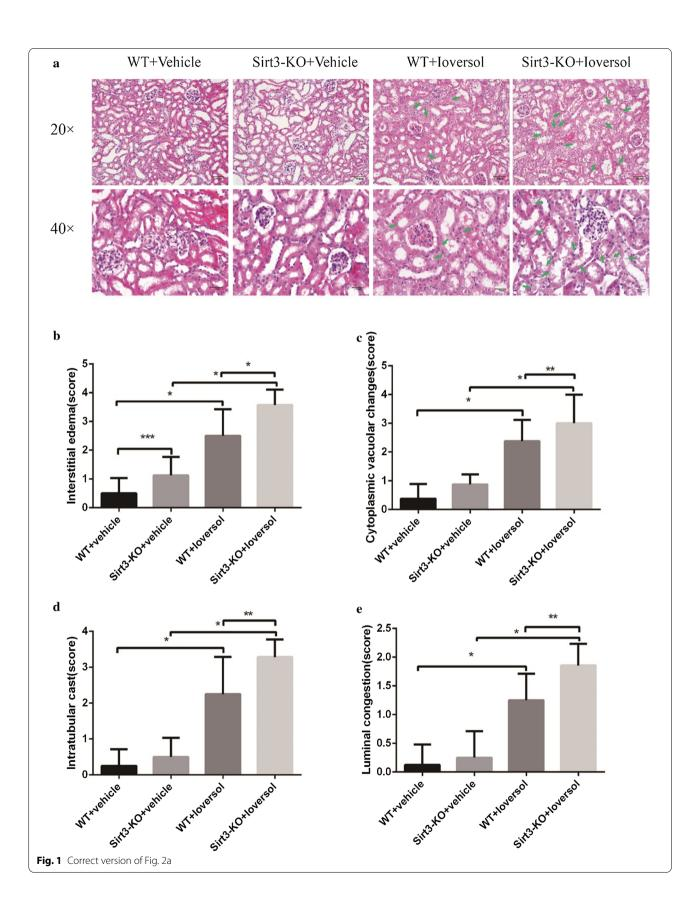

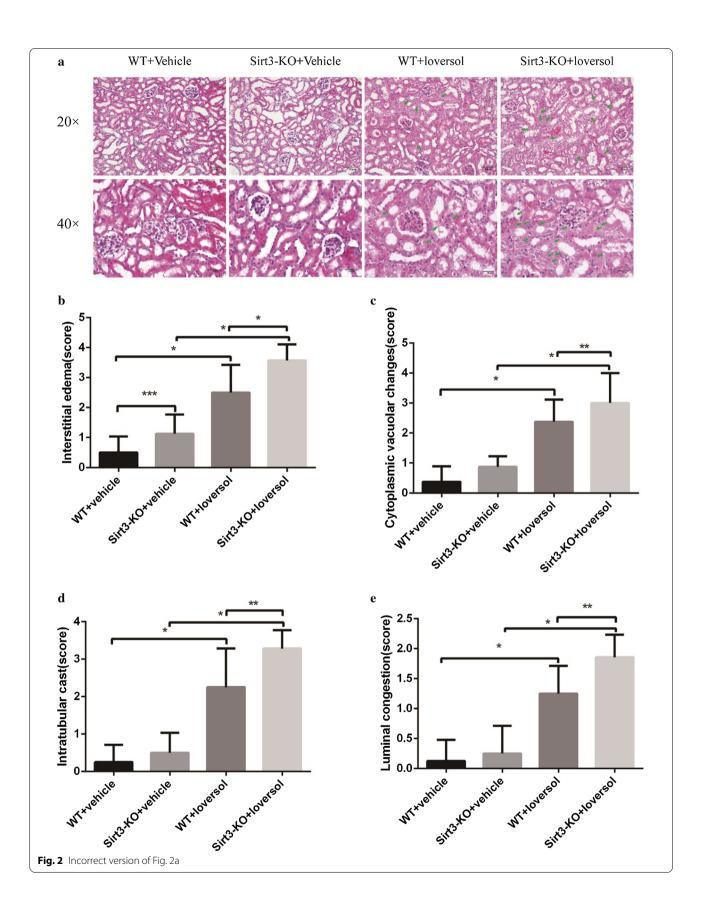

Author details

¹The Key Laboratory of Cardiovascular Remodeling and Function Research, Chinese Ministry of Education, Chinese National Health Commission and Chinese Academy of Medical Sciences, The State and Shandong Province Joint Key Laboratory of Translational Cardiovascular Medicine, Department of Cardiology, Qilu Hospital of Shandong University, Jinan, China. ²Intensive Care Unit, Weifang People's Hospital, Weifang, Shandong, China.

Published online: 28 January 2022

Reference

 Zhang Q, Liu X, Zhang J, Yang J, Bu P. Sirtuin 3 deficiency aggravates contrast-induced acute kidney injury. J Transl Med. 2018;16:313. https://doi.org/10.1186/s12967-018-1690-5.

Publisher's Note

Springer Nature remains neutral with regard to jurisdictional claims in published maps and institutional affiliations.