RESEARCH ARTICLE

Open Access



The gastro protective effects of *Cibotium barometz* hair on ethanol-induced gastric ulcer in Sprague-Dawley rats

Nahla Saeed AL-Wajeeh¹, Maryam Hajerezaie¹, Suzita Mohd Noor¹, Mohammed Farouq Halabi¹ Nawal Al-Henhena¹, Ainnul Hamidah Syahadah Azizan³, Sareh Kamran¹, Pouya Hassandarvis 1², Abdrabuh N. Shwter¹, Hamed karimian¹, Hapipah Mohd Ali³ and Mahmood Ameen Abc¹ulla.*

Abstract

Background: *Cibotium barometz* is a medical herb used traditionally in the Malaysk D peninsula for several ailments, including gastric ulcer. The aim of this study was assessment the anti-ulcer effect of *Cibometz* hair on ethanol-induced stomach hemorrhagic abrasions in animals. Seven groups of Sprague Dawley (SD) us were administered 10% Tween 20 in the normal control and ulcer control groups, and omeprazole 20 kg/ms and 62.5, 125, 250, and 500 mg/kg of *C. barometz* hair extract in the experimental groups. After 60 min, the normal control group of rats was orally administered 10% Tween 20, while absolute ethanol was orally administered to the groups of ulcer control, omeprazole and experimental groups. Stomachs of the rats well examined macroscopically and histologically. Homogenates of stomachs were used to evaluate endog nous antioxidant enzyme activities.

Results: Rats pre-fed with plant extract presented a significate decrease in the sore area, increased pH of gastric contents and preserved stomach wall mucus compared to the ulcer group. Histologically, rats pre-fed with *C. barometz* hair extract showed mild to moderate disruptions of the surface epithelium while animals pre-fed with absolute ethanol showed severe disruptions. The stomach epithelium with edema and leucocyte penetration of the submucosal layer. A Periodic acid Sch^{CF} (PAS) spining revealed that each rat pre-treated with the plant extract displayed an intense uptake of stoma n epithelial glycoprotein magenta color compared to the ulcer control group. Immunohistochemical analysis revealed that rais pre-fed with the plant extract showed an up-regulation of the heat shock protein 70 (HSP70) and down-regulation of Bax proteins compared to ulcer control rats. Homogenates of the stomach tissue demonstrated signification of *C. barometz* hair extract compared with the ulcer control rats. In acute toxicity, the liver and kidne revealed no hepatotoxic or nephrotoxic effects histologically.

Conclusions: The gasta sytop otective action of *C. barometz* hair extract might be attributed to antioxidants, an increase in gasta pH, ston, ch mucus preservation, increased endogenous antioxidant enzymes, decreased lipid peroxidation, up-reculation of HSP70 and down-regulation of Bax proteins.



* Correspondence: ammeen@um.edu.my

¹Department of Biomedical Science, Faculty of Medicine, University of Malaya, 50603 Kuala Lumpur, Malaysia

Full list of author information is available at the end of the article



© The Author(s). 2017 **Open Access** This article is distributed under the terms of the Creative Commons Attribution 4.0 International License (http://creativecommons.org/licenses/by/4.0/), which permits unrestricted use, distribution, and reproduction in any medium, provided you give appropriate credit to the original author(s) and the source, provide a link to the Creative Commons license, and indicate if changes were made. The Creative Commons Public Domain Dedication waiver (http://creativecommons.org/publicdomain/zero/1.0/) applies to the data made available in this article, unless otherwise stated.

Background

Stomach ulcers are the common gastrointestinal and global disorders [1]. It occurs mainly due to the imbalance between the destructive and offensive factors of the mucosal barrier [2]. The destructive factors include stomach hydrochloric acid (HCl), mucosal hypoperfusion, free oxygen radicals, ethanol, *Helicobacter pylori* and excessive ingestion of non-steroidal anti-inflammatory drugs (NSAIDs) that promote the gastric mucosal injury and contribute to gastric ulceration [3].

The prevention or treatment of gastric ulcers is a medical challenge [4]. Gastric ulcer therapy has major disadvantages, including limited efficacy of drugs against the gastric illness and severe side effects [5]. Therefore, medicinal plants may be a viable alternative therapy that has fewer side effects and contains a wide variety of antioxidants. Medicinal plants are also promising alternative medications for the development of new drugs to control gastrointestinal diseases, which has been reviewed extensively in the literature [2, 6–12].

Cibotium barometz hair (family Dicksoniaceae) is known traditionally as "golden hair dog fern". Cibotium is a tropical native medicinal plant in the Malaysian Peninsula and parts of China. It is an anti-inflammatory plant and is used in contradiction of rheumatic and menstruation problems, as well as herniated discs and hyperosteogeny [13, 14]. There are many pholic. compounds in Cibotium that are potent ar wide ts and strong chelators. The rhizomes are co. prised of approximately β -sitosterol, caffeic acid, dau sterol, 5-hydroxymethyl-2-fu ancarboxalc chyde, alternariol, (3R)-des-O-methyl lasiodiplodin, protoratechui : aldehyde, (24R)-stigmast-4-ene-3-one, onitin, 24 of lenecycloar tanol, protocatechuic acid, n-b -d fructopyranoside, palmitic acid, 1-monopalmitin, a glace e and 30% starch [15]. It has been confirmed that C barometz obstructs osteoclast creation with ne crocks on cell viability [16]. The hairof Ciboti am is a staple ingredient in the ointments that are ap 'ied in ratural treatments, such as to stop bleedir, [17]. he objective of our study was to evaluate he stomack-protective effect of C. barometz

hair ethanol extracts on ethanol-induced stomach ulcers in rats.

Results

Antiulcer study

Gross estimations

The results that pre-treated with *C. barometz* bar ethanol extract of male SD rats shown significant duted of the ulcer area with compared to the ulcer rowps (Table 1, Fig. 1) at four different doses in the pre-treated animals groups (62.5 mg\kg, 125 ng\k_2 250 mg\kg, 500 mg\kg) that were induced by ethanol 5%. However, the significant inhibition is created of the ulcer area increased in rats presteated on *C. barometz* hair at doses of 62.5 rag\kg, 50 mg\kg, 125 mg\kg, and 500 mg\kg by or %, 74.7%, 75.6%, and 78.5% respectively.

Gastric mucus c. te. acidity

The outcomes that shown in Table 1, the ulcerated SD rat group $r_{\rm e}$ duced the lowest gastric mucosa mucus content, vlale animal groups pre-treated with G7 (500 mg/kg and G6 (250 mg/kg) of *C. barometz* hair exnul, d significant increasing in the mucus weight (g) with espect to G2 (ulcer control rats). However, pretratinent with *C. barometz* hair (G4 to G7) produced a significant increase in the pH of the stomach contents compared to the ulcer control rats (G2).

Histological protocol of evaluation the stomach injuries Hematoxylin and eosin and Periodic Acid Schiff (PAS) stainings

Histology revealed comprehensive damage to the stomach mucosa in the ulcer control rats. Moreover, the ulcerated rat control group had necrotic lesions in the deep gastric mucosa that demonstrated extensive leucocyte infiltration and edema of the submucosal layer, as shown in Fig. 2. Conversely, the animals pre-fed with *C. barometz* hair extract in the G4 - G7 groups presented relatively enhanced protection of the stomach mucosa with a depression in or lack of infiltration of leucocytes

Table Effect of the C. barometz hair extracts on the mucus weight, pH of stomach content, ulcer area, and % inhibition of ulcer area in the store ach

Anim. roups	No group	Pre-treatment 5 ml/kg	Mucus weights (g)	PH (acidity)	Ulcer area (mm2)	Inhibition %
Normal control	G1	10% Tween20	$2.28 \pm 0.37^{*}$	7.16 ± 0.94 [*]	-	-
Ulcer control	G2	10% Tween20	0.75 ± 0.37	2.76 ± 0.69	802.71 ± 87.32	-
Omeprazole	G3	20 mg/kg	$1.92 \pm 0.15^{*}$	$5.71 \pm 1.20^{*}$	95.71 ± 50.02 [*]	88.1*
C. barometz hair extract	G4	(62.5 mg/kg)	$1.86 \pm 0.27^{*}$	$4.27 \pm 0.91^{*}$	$253.20 \pm 74.05^{*}$	68.5*
	G5	(125 mg/kg)	$1.87 \pm 0.12^{*}$	$4.52 \pm 1.15^{*}$	$202.80 \pm 32.01^{*}$	74.7*
	G6	(250 mg/kg)	$2.00 \pm 0.57^{*}$	$5.12 \pm 1.35^{*}$	195.60 ± 34.50 [*]	75.6*
	G7	(500 mg/kg)	$2.17 \pm 0.51^{*}$	$4.56 \pm 1.26^{*}$	172.80 ± 53.10 [*]	78.5*

^{*}The values are expressed as the mean \pm SEM. Indicates significance at p < 0.05 compared to the ulcerated group

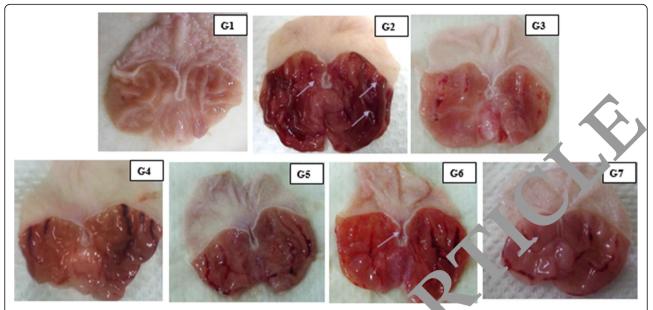

Fig. 1 The effect of *C. barometz* hair on the macroscopic appearance of the stomach mucosa in alcombinduced stomach mucosal injuries in male SD rats. G1 (Normal control group) exhibited no injuries to the gastric mucosa, G. the control group) had severe injuries to the stomach mucosa, G3 (Omeprazole) showed mild disruptions of the surface epithelium in the gastric muco. G4 (62.5 mg/kg), G5 (125 mg/kg), G6 (250 mg/kg), G7 (500 mg/kg) doses of *C. barometz* hair extract had moderate to mild disruptions of the surface epithelium in the gastric mucosa in a dose-dependent manner. Black arrow points to the hemorrhagic bande

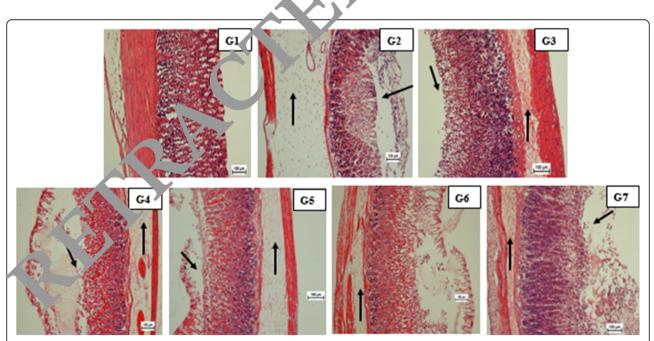

Fig. 2 The effect of *C. barometz* on the histology (H and E staining) of ethanol-induced stomach mucosa damage in male SD rats. G1 (Normal control group) had intact surface mucosal epithelium with no lesions; G2 (Ulcer control group) had a severe distraction of the surface epithelium and necrotic lesions; G3 (Omeprazole) had a mild distraction of the surface epithelium and reduction in the submucosal edema with inflammatory cells infiltration. The animals pretreated with *C.* barometz extract in G4 (62.5 mg/kg), G5 (125 mg/kg), G6 (250 mg/kg) and G7 (500 mg/kg) groups revealed a moderate to mild disruption of the surface epithelium, a reduction in submucosal edema and inflammatory cells infiltration in a dose-dependent manner as shown by lowering in or absence of the ulcer area (white arrow), submucosal edema and inflammatory cells infiltration (blue arrow). (Scale bar = 100 μ m)

and edema (Fig. 2). *C. barometz* hair extracts revealed defending effects in a dose-dependent manner and showed remarkably improved protection of the stomach epithelium. The gastric mucosa in the pre-treated experimental groups, depending on the dose, exhibited a gradual increase in PAS staining intensity, indicated by the accumulation of the magenta color in the mucosal cell layer compared to the ulcer control group (Fig. 3). Additionally, this magenta staining was reduced and was not plentiful in the gastric mucosa of the ulcer group where the ulcer was induced with ethanol.

Immunohistochemistry

In the gastric mucosa, the expression of the HSP70 protein was down-regulated in the ulcerated group (G2), but significantly up-regulated in the animals pre-treated with omeprazole (G3) and with *C. barometz* hair extract (G4 to G7), as displayed in Fig. 4. Additionally, the immunohistochemical staining of the Bax proteins (Fig. 5) in the gastric mucosa revealed up-regulation in the ulcerated group while a significant down-regulation was demonstrated in rats pre-treated with *C. barometz* extract.

Measurement of antioxidant enzymes and membrane lipid peroxidation (MDA) of stomach

A significant reduction was observed in endogenous chuoxidants enzymes (SOD, CAT and GPx) activities or the ulcer group of male SD rats. However, the rats restricted with *C. barometz* hair displayed an elevation of a antioxidant activities with respect to the (G2) ulcer group as shown in Figs. 6a, b, and c. The SOD enzyme activities were significantly higher at doses for G5 of *C. barometz* than G2 (Fig. 6a). The CAT enzyme activities illustrate the significant increases in G4, G5, G6 groups compared to G2 as shown in Fig. 6b. The GPx enzyme activities for gastric mucosal homogenates revealed significant increasing in the rats pre-fed with four doses of *C. b.n. meta* hair ethanol extract with respect to G2 as shown in Fig. 6c. Additionally, the MDA level of *C. baron* '*tz* hair extract in G4, G5, G6 and G7 were significant hower than is the G2 ulcerated control group as seen in Fig. 6d.

Acute toxicity test of C. barch. tz ha

All SD rats that were treated w. *C. barometz* hair ethanol extract demonstrate ono morpality and toxic signs in the experiment. There were no signs of hepatotoxic or nephrotoxic effects, which were evaluated histologically and biochemica or (2007). Additionally, there were no body weight variations or abnormal physiological or behavioral on the sat 2 g/kg and 5 g/kg doses during the 14 days, compared to the control group that was given 10% Tween 20.

Antio, dants activities of ethanol extract of *C. barometz*

Fe ric reducing antioxidant power (FRAP) Test

C. barometz hair antioxidant activity in vitro was measured totally using the FRAP test. Fig. 8 revealed the

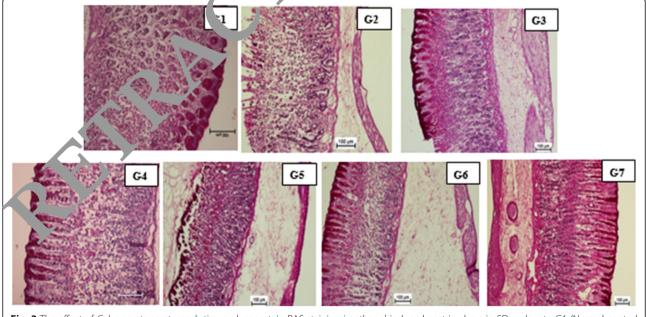

Fig. 3 The effect of *C. barometz* on stomach tissue glycoprotein PAS staining in ethanol-induced gastric ulcers in SD male rats. G1 (Normal control group) had no accumulation of the magenta color in the mucosal cell layer; G2 (Ulcer control group) had decreased levels of the magenta color, G3 (Omeprazole), G4 (62.5 mg/kg), G5 (125 mg/kg), G6 (250 mg/kg), and G7 (500 mg/kg) showed increases in PAS staining intensity in mucosal cells layer compared to the ulcerated group, independent of dose. The red arrow indicates the PAS staining of glycoprotein. (Scale bar = 100 μm)

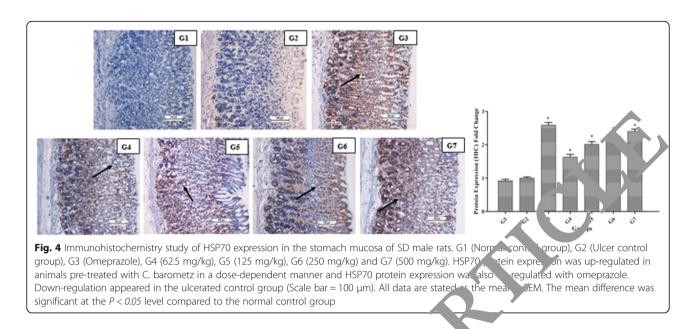

decline of ferric to ferrous ions that indicated a higher FRAP value for *C. barometz* hair (756.0 ± 0.038 µmol Fe (II)/g) than BHT (261.0 ± 0.015 µmol Fe (II)/g) and ascorbic acid (457.7 ± 0.009 µmol Fe (II)/g). However, the value was less than for quercetin (1544.3 ± 0.021 µmor Fe (II)/g) and gallic acid (1774.3 ± 0.003 µmol Fe ($V_{I/P}$) standards.

The Scavenging of diphenyl - picrylhydrazyl ra sal activity (DPPH) test

C. barometz hair scavenging of DPPF, free radicals was assessed using the DPPH test. Fig. 1 demon trated the inhibition% of the DPPH free-radical superging activity of *C. barometz* hair that was 54 curvith an IC₅₀ value of $45.6 \pm 0.038 \ \mu\text{g/mL}$. It was associated to the standards

BHT, as c_1 , acid, quercetin and gallic acid. The % inhibition of *DPr* 1 free-radicals scavenging activities of the standar ls was 51.63, 64.11, 87.52, and 55.47% with an c_0 value of 9.1 ± 0.01 µg/mL, 4.9 ± 0.02 µg/mL, 1.8 ± 0.00 µg/mL, 1.4 ± 0.02 µg/mL, respectively.

D³ scussion

Traditional medicine has become an important type of alternative medicine in many countries. Several medicinal plants have been used to protect the stomach from a number of ulcerative agents. One type of medicinal plant is *C. barometz* leaves, which are used to stop bleeding [13]. In this study, the results of acute toxicity experiment revealed no signs of toxicity or mortality in vivo and no variations in kidney and liver on

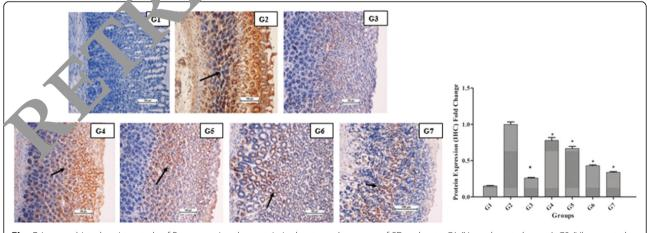

Fig. 5 Immunohistochemistry study of Bax expression the protein in the stomach mucosa of SD male rats. G1 (Normal control group), G2 (Ulcer control group), G3 (Omeprazole), G4 (62.5 mg/kg), G5 (125 mg/kg), G6 (250 mg/kg) and G7 (500 mg/kg). Bax protein expression was down-regulated in rats pre-treated with omeprazole and *C. barometz* in a dose-dependent manner. Bax was up-regulated in the ulcerated control group. (Scale bar = 100 μ m). All data are stated as the mean ± SEM. The mean difference was significant at the *P* < 0.05 level compared to the normal control group

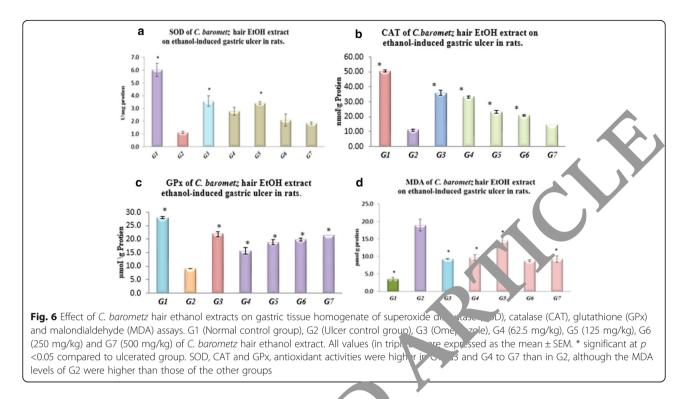

biochemical investigation. Additionally, no differences in body weights were observed for both sex SD rats. These findings corroborate previous studies [18-20]. Or data suggest that C. barometz hair extract has high hereradicals scavengings and antioxidant activity in vitro Our results agree with a previous report that I licated that the consumption of medicinal plants that contain natural antioxidants can reduce free radic ls and protect biological molecules from oxidative injury 11 2. barometz hair is one of the medicinal p.a. that have medicinal properties and natural antioxidar ts 117 . C. barometz hair displays good free-radical avenging activity and ferricdecreasing antioxidan provin a Fe³⁺-dependent hydroxyl-radical eneration assay [22]. This outcome agrees with eraic studies of C. barometz, in which it showed a grater and vidant activity [23]. Our data indicate that sign cicant protection of stomach wall mucosa and decrea s in lcer area are observed in rats pre-fed with baron z extract. Our observation is consistent w. the findings of several other studies [4, 12, 24].

We also observed a significant elevation of stomach mucus content and pH in rats pre-fed with *C. barometz* hair extract compared to category of the ulcer control rats. This shows the extracted plant of *C. barometz* is able to protect the mucosal layer of the stomach from destructive causes. These results are similar to those previously reported by others [25–30]. A severe distraction of the gastric mucosa layer, edema and leucocyte penetration of submucosal layers were apparent in the ulcer control rats compared with rats pre-fed with *C.*

baron etz hair extract. The rats treated with C. barometz ir .xtract displayed a mild distraction of stomach epithelium and reduced edema and inflammatory cell penetration of the submucosal layers. Similarly, many studies have also observed mild distraction of stomach mucosa, mild edema and penetration of inflammatory cells in the submucosal layers [31-35]. Additionally, the condensing of the submucosal layer was detected in the ulcerated group where there was edema and hemorrhagic abrasions in the mucosal layer, which is an indicator of ethanol damage. Absolute ethanol harshly damages the stomach glandular epithelium leading to augmented neutrophils access into the disrupted stomach mucosa. The presence of oxygen free radicals resulting from the penetration of neutrophils in the wounded gastric wall can damage stomach gastric mucosa in rats [34, 36]. Neutrophils are the main sources of inflammatory mediators and can release the potent reactive oxygen species, which are cytotoxic and can promote tissue injury [37]. Furthermore, neutrophils that congregate in the stomach mucosa have been exposed to irritation through the microcirculatory defect [38]. The present study illustrated strong staining of glycoprotein discharge of stomach glandular epithelium in rats pre-fed with C. barometz extract. Mucus released from the stomach epithelium performs one of the vital mechanism of stomach mucosal barrier resistance against absolute ethanol [39, 40]. Mucus and bicarbonate liberation may have a considerable role in ulcer development because the mucus/bicarbonate layers guards newly produced

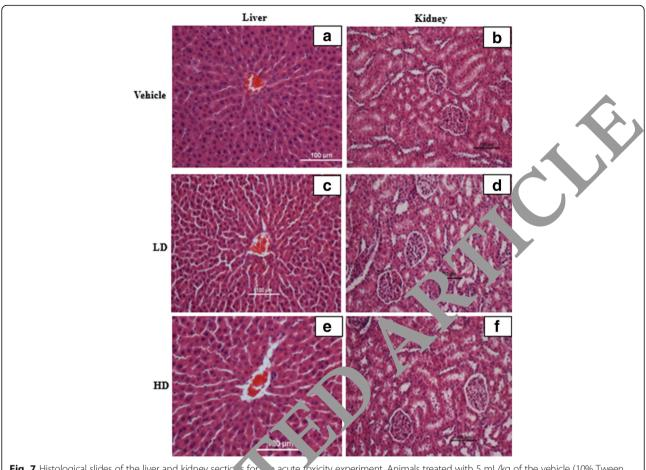

Fig. 7 Histological slides of the liver and kidney sections for an acute toxicity experiment. Animals treated with 5 mL/kg of the vehicle (10% Tween 20) **a** and **b**. Animals treated with 2000 mg/kg (2 mL, g) of the *si arometz* hair extract **c** and **d**. Animals treated with 5000 mg/kg (5 mL/kg) of the *C*. *barometz* hair extract **e** and **f**. No significant changes were observed in the structures of the liver and kidney among the treated and control groups (hematoxylin and eosin stain; scale bar = 100 µr

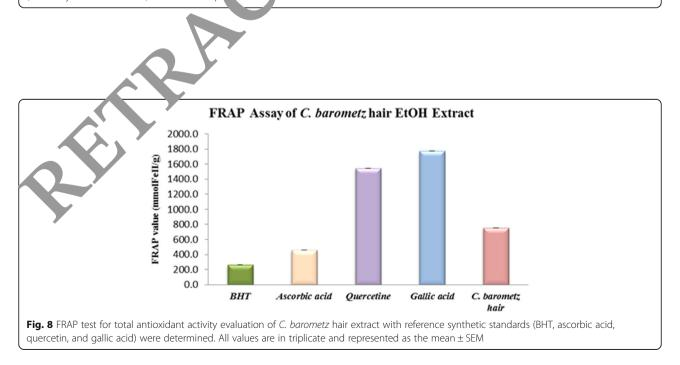

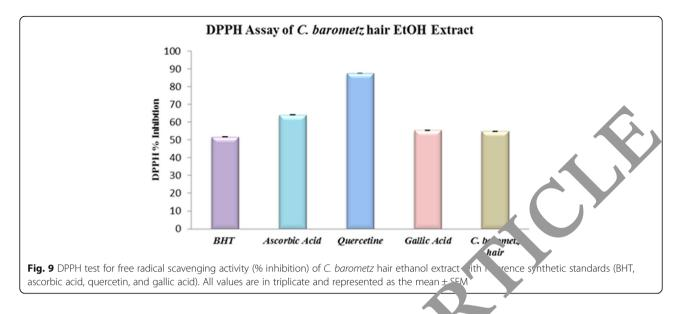

cells from acidic and peptic damage [9, 41, 42]. The amplified production of mucus in the present work was an indicator of local mucosal defense in the stomach and can be described as the possible cytoprotective mechanism. Numerous studies have suggested that the gastroprotective defense is due to increased mucosal resistance, and a decline in aggressive factors, prim my acid and pepsin [43–45].

The consequences of the present immunohicashe. try experiments indicate that rats pre-fed yn C. bare metz hair displayed an up-regulation of H. P70 roteins that contributed to the protection of comach cell from heat shock, oxidative stress, and dov -regula ion of the Bax proteins. Earlier studies reported until 2re was up-tracts [28, 34]. However, the covin-rigulation of Heat shock protein expression are eared in the ulcer control animals as a gastric inju. motor This is consistent with the results from other st. 'ies [20, 46]. Up-regulation of HSP70 proteir in he storlach wall mucosa in animals pre-fed with baro baro baro hair extract may stop the initiation of / maye to the gastric epithelium upon exposure to absolute coho [23, 32]. The HSP70 protein protected mitoc. ndria nd delayed a stress-induced apoptotic pr vra mor [47]. Our data suggest that Bax immunestain. r confirmed that rats fed with C. barometz hair extract displayed increased an expression of the Bax protein. Thus, these results demonstrate that C. barometz hair extract is a protective agent and prevents alcohol-induced damage to the rat stomach, which is associated with decreased expression of the Bax protein. Similarly, many amendments have been described by many investigators [18, 48]. Animals pre-fed with C. barometz hair extract displayed decreased expression of the Bax protein. On the other hand, up-regulation of Bax was observed in the ulcer control grou_F Bax is a key protein that is linked to apoptosis a significant role in the disruption of stomach mucosal integrity that is observed after ethanol administration [11, 12].

results from the present work demonstrated that rats p e-fed with C. barometz displayed an increase in e ctivity of endogenous antioxidant enzymes (SOD, G. x, CAT) and a decrease in MDA levels in the stomach compared to the ulcer control rats. These findings are consistent with observations from other studies [7, 32]. Therefore, the elevation of SOD and GPx enzymatic activities leads to increased scavenging of superoxides, hydrogen peroxide, hydroxyl and lipid peroxyl radicals, resulting in a reduction in tissue damage [9, 49]. Additionally, increases in CAT enzymatic antioxidant activity rapidly converted the peroxyl radicals into biologically safe substance, such as water [1]. In contrast, the low levels of MDA reduced lipid peroxidation and ROS (reactive oxygen species) which are products of oxidative gastric damage [8]. Taken together, our observations suggest that C. barometz hair facilitates gastric mucosa protection due to its scavenging of free radicals and anti-inflammatory effects [5, 6].

Conclusion

Our study demonstrates that *C. barometz* hair has beneficial and dose-dependent anti-ulcer effects against ethanol-induced acute stomach hemorrhagic injuries in SD rats. The gastro-protective effects of this effective medicinal plant could be associated with free radicals scavenging activities, elevated levels of pH and gastric mucus glycoprotein, increases in the cellular endogenous enzymes activity of SOD, CAT and GPx antioxidants, and a reduction in MDA levels. Additionally, these effects may be due to HSP70 up-regulation and Bax protein down-regulation. Thus, *C. barometz* hair is a promising gastro-protective agent that can potentially be used to treat gastric ulcers.

Methods

Plant extraction

C. barometz hair was identified and collected by the Herbarium of Rimba Ilmu, University of Malaya, Kuala Lumpur voucher No KLU 48648. One hundred grams of dried plants were soaked for five days in 900 ml of 95% ethanol and stirred daily in a laboratory glass bottle (1 L). Next, filter papers (Whatman No. 1) were used to filter the mixture and the ethanol (EtOH) extraction and distillation of C. barometz was accomplished under reduced pressures in a Buchi Rotary Evaporator R-215 (Chemoph-arm Sdn. Bhd., Switzerland). The C. barometz hair extract produced a 1.79% solution (dark-yellow; w/w). For acute toxicity, C. barometz extracst were diluted in 10% Tween 20 and administered to experimental rats orally at doses of 2 g/kg and 5 g/kg [50]. For anti-ulcer activity against ethanol-induced stomach mucosal damage, it was diluted in 10% Tween 20 at doses of 62.5, 125, 250, and 500 mg/kg body weight for oral administration as previously described [46].

Gastric ulcer test Omeprazole

Omeprazole was purchasdd from the Univer v Malay Medical Centre (UMMC) Pharmacy to use as a ference standard medication for gastric ulcers. For oral administration, omeprazole was dissolved in 10% ween 20 and fed to animals at a dose of 20 mg/kg body weig. (5 - 1.1/kg) [18].

Ethanol-induced gastric ulceration

The healthy adult males rats (181-208 g) were obtained from the Experimer -1 Arimal House, Faculty of Medicine at the University of Malaya. The animals were distributed into ven groups (n = 6 per group). Each animal was a sted for 24 h and fasted from water for 2 h prior to he experiment. The animals were housed in wire-botto. d ca es to prevent coprophagy. Group 1 (vehic, grou, and Group 2 (ulcer group) were orally au in tored 10% Tween 20 (5 mL/kg). Group 3 (reference ontrol group) was fed 20 mg/kg of omeprazole orally. G oups 4, 5, 6 and 7 were orally administered the doses of 62.5, 125, 250, and 500 mg/kg of C. barometz hair extract, respectively. After one hour, Group 1 rats were administered 10% Tween 20 (5 mL/kg), and groups 2-7 rats were given the absolute alcohol (5 mL/kg) (Golbabapour et al.,[14]). Then, all animals were an overdose anesthetized using xylazine and ketamine (150 and 15 mg/kg), and after one hour, a cervical dislocation was performed for direct excision of their stomachs.

Measurement of the stomach juice acidity and mucus contents

The stomach of each rat was untied alongside the greater curvature. The stomach contents were measured for the hydrogen ion concentrations using a pH meter titration with 0.1 N NaOH. The acid contents were expressed as meq/l. For each rat, the mucosa of stomach wasscraped slightly using the histological second ondes, and the mucus in each stomach was weighed using the electronic balance [24].

Gross stomach injury evaluation

Ulcers of the stomach mu osa poper d as extended hemorrhagic bands of abr sio, parallel to the long axis in the gut. In each growthe lenger and width of ulcers (mm) were measured using the plan meter ($10 \times 10 \text{ mm}^2 = \text{ulcer}$ and under a dissecting microscope (1.8x). The ulcer area was estimated by calculating number of the small guares, $2 \text{ mm} \times 2 \text{ mm}$, including the length a lowidth of alcer bands. For each stomach, the sum of the accur of all lesions was applied in the ulcer area (UA) alculations with the sum of small squares \times $... 8 = UA \text{ (mm}^2)$, as previously reported by Rahim et al. [51]. The following equation in the calculation of heinhibition percentage was used in this study as previoubly described by Indran et al. [43]:

Inhibition% = [(UA control-UA treated)/UA control] \times 100

Histological evaluation of stomach injuries Hematoxylin and eosin staining

For each rat, the stomach wall specimens were put in 10% buffered formalin for fixation, processed in machine of tissue-processing (Leica, Germany) and paraffinembedded. For histological assessments, slides of the stomach sections were prepared at a 5 μ m thickness and stained with staining of hematoxylin and eosin (H and E) [52].

Mucosal glycoprotein staining

To assess the mucus productions in the stomach, selected slides were put in the staining of Periodic Acid-Schiff (PAS), following the manufacturer's instructions (Sigma Commercial Kits). The glandular portions of tissues were stained with this type of staining to visualize the production of mucus and changes in the basic and acidic glycoproteins. The light microscope (Nikon, Japan) was used to photograph then to observe any of the mucus produced (Nikon, Japan) [53].

Immunohistochemistry staining

Animal Research Kit (ARKTM) was used to detect the immunohistochemical localization proteins of HSP70 (1:100) and Bax (1: 200) on the study slides. Both antibodies were bought from Santa Cruz Biotechnology, Inc., California, USA. Briefly, the slides of each tissue were put in a hot air oven (60°C) for 25 min (Venticell, MMM, Einrichtungen, Germany). Each tissue slides was de-paraffinized by xylene and re-hydrated by graded alcoholism solutions. The antigens retrieval were achieved using the microwave boiling of each samples in sodium citrate buffer (10 mM). After that, the endogenous peroxidase enzymes were blocked via hydrogen peroxide (0.03%) containing sodium azides then each tissue sections was put gently in the rinsing buffer. The slides were incubated with HSP70 (1: 100) or Bax (1: 200) biotinylated first antibodies for 15 min. Next, they were rinsed with the rinse buffer to put them in the buffer bath. Each slide was kept in the humidified chambers. For 15 min, the sections of immunohistochemistry slides were incubated through streptavidin conjugated to horseradish peroxidase in PBS containing an anti-microbial agent (streptavidin-HRP). They were put again in the rinsing buffer then in the buffer bath before incubation with diaminobenzidine substrates chromagen for 5 min. the slides of this experiment were washed, counterstained with hematoxylin (5 s), dipped in 0.037 M/L of weak ammonia for 10 times. The washing through distilled yeter j. important before the mounting of the slides yach cover slips. Affirmative identification of this imm ostainin was observed in the brown coloration of ussue octions under the light microscope. Protein expression levels were quantitated by the NIH image J softvare programs. The data are shown by mean ± SD and statical significance was expressed as P < 0.05.

Antioxidants activity of Jas ic hor ogenate Preparations of stomach inor condites

For each stomach tissue, the samples were washed comprehensively by the ice cold potessium buffer phosphate (PBS). Each stomach homogenetes (10% (w/v) was prepared with the ice-cold 10 mM (PBS) (pH 7.4) using the tissue homogeniz. (Poly ron, Heidolph RZR 1, Germany). They were contrifuged for 15 min at 10,000 rpm (4 °C) using refine rate to centrifuge Rotofix 32 (Hettich Zentrifugen, Germany). Next, the supernatants were used for the evaluation of antioxidants activity and lipid peroxidation levels.

Evaluation of antioxidant activities of gastric homogenate The commercial kits of Cayman Chemical Company, Ann Arbor, USA were purchased for assessment the SOD, CAT and GPx activities of the stomach tissues. The manufacturer's procedures were used for the determination of antioxidants activities in the gastric tissue supernatants of each sample.

Measurements of lipid peroxidation (MDA) levels of stomach homogenates

Lipoperoxidation of the mucus membrane in the gastric epithelium was determined by purchasing the commercial kit from (Cayman Chemical Company, Ann Arbor, USA.

Antioxidant activity in vitro

Ferric-reducing antioxidant power (FRAP) assess. In brief, FRAP reagents were used using freshly reparing from acetate buffer (pH 3.6), 10 r 4 TPTZ) 2,4,6-Tri(2-pyridyl)- s-triazine] solution in HCL 40 m.A), and 20 mM Fe (III) chloride solution in proporticus of 10:1:1 (v/v), correspondingly. Butylated vydroxy oluene (BHT), ascorbic acid, quercetin, an gali d were used as controls of the test. Ten mici 'iters of each plant extract, standard and con. Is were put into 300 μ L of the FRAP reagent (in triplicate and left in a dark place for 4 min. Then the above bance was recorded at 593 nm via a power wave \times 10 To \times Reader (Bio-Tek Instruments, Inc., Winooski, V. USA). The standard curve was constructed in. v (R2 = 0.998) between 100 and 1000 M FeSO₄. The outcomes were expressed as M Fe (II)/g dry weight of the extract.

Scave ging of diphenyl-picrylhydrazyl radical activity

A stock solution (1 mg/1 mL) of the extracted medicinal plant was prepared then diluted to produce five different concentrations (50, 25, 12.5, 6.25, 3.125, 1.56 µg/mL), and the antioxidant ascorbic acid was used as the standard. 5 µL of *C. baromtz* and standard were mixed with 195 µL DPPH (40× dilution) in triplicate. After that, each mixture was incubated at 37°C. The absorbance value was measured for 2 h at 20 min intervals using a spectrophotometer of power wave × 340 on the ELISA Reader (Bio-Tek Instruments, Inc., Winooski, VT, USA) at 515 nm.

The radical scavenging activity was estimated using this formula:

% inhibition = $\{(AB-AA)/AB\} \times 100$

AB is the absorption of the blank sample; AA is the absorption of the tested samples. The inhibitory concentration 50% was determined besides the kinetics of scavenging reactions of DPPH. BHT, ascorbic acid, quercetin, and gallic acid were also verified against DPPH as positive controls [22].

Acute toxicity and experimental SD rats

Adult Sprague Dawley rats (male and female, 6–8 weeks old), were attained from the Animal House, Faculty of Medicine, University of Malaya, Kuala Lumpur (Ethic no.PM/30/05/2012/NSIAW (R). The body weight of the rats was between 166–190 g. Each rat was fed standard

animal pellets and tap water. The acute toxicity test was performed to determine the nontoxic dose of C. barometz hair. Thirty six SD rats (18 males and 18 females) were randomly separated equally into three categories each labeled as vehicle (10% Tween 20), 2 g/kg, and 5 g/kg of C. barometz hair preparation [25, 50, 54, 55]. The animals were fasted overnight before dosing (food but not water), and then the diet was withdrawn for an additional three to four hours after dosing. SD rats were observed for 30 min and 2, 4, 8, 24 and 48 h after feeding at the beginning of toxicological assessments. Mortality was documented over a period of 14 days. On the 15th day, the animals were injected with an overdose of anesthesia (xylazine with ketamine) then blood, kidneys and liver were obtained. Histology and serum biochemical parameters were assessed according to the OECD guidelines [56].

Statistical analysis

The statistically significant differences among the groups were measured by the SPSS statistical program software version 20. A one-way analysis of variance (ANOVA) was used with Tukey's multiple comparison post hoc test. All data were reported as the mean \pm SEM. A value of *P* < 0.05 was reflected significant.

Acknowledgements

Not applicable.

Funding

The present study was sponsored by the University of Mai, va Gr (PG054-2012B) and High Impact Research Grant F0000-21001

Availability of data and materials

All the data supporting your findings is contained which the nanuscript.

Authors' contributions

Conceived and designed the experiments: N A MAA dMA SMN. Performed the experiments: NSA PH MH MF, \sim SA SK , nalysed the data: NSA NA ANS SK. Contributed reagents/mat_cals/ar alysis tor s: NSA HK MH MFH. Wrote the manuscript: NSA MH. Pevise and $\sigma_{\rm PH}$ wed the manuscript: NAS SK SMN MAA.

Competing interes s

The authors declared that the have no competing interests.

Consent for P

Not apprable.

Eth. Pre- and consent to participate

licatio

All exp mental protocols were approved by the ethics committee with Ethic No w/30/05/2012/NSIAW (R) for animal experimentation of the Faculty of Medicine, University of Malaya, Malaysia.

Author details

¹Department of Biomedical Science, Faculty of Medicine, University of Malaya, 50603 Kuala Lumpur, Malaysia. ²Department of Microbiology, Faculty of Medicine, University of Malaya, 50603 Kuala Lumpur, Malaysia. ³Department of Chemistry, Faculty of Science, University of Malaya, 50603 Kuala Lumpur, Malaysia.

Received: 3 December 2015 Accepted: 13 January 2017 Published online: 19 January 2017

References

- Laloo D, Prasad SK, Krishnamurthy S, Hemalatha S. Gastroprotective activity of ethanolic root extract of *Potentilla fulgens* Wall. ex Hook. J Ethnopharmacol. 2013;146(2):505–14.
- Chen H, Liao H, Liu Y, Zheng Y, Wu X, Su Z, et al. Protective effects of pogostone from *Pogostemonis Herba* against ethanol-induced gastric ulcer in rats. Fitoterapia. 2015;100:110–7.
- Vonkeman HE, Klok RM, Postma MJ, Brouwers JR, van de Laar MA: Direct medical costs of serious gastrointestinal ulcers among users of vSAIDs. Drugs Aging. 2007;24(8):681–90.
- Jesus NZT, Falcão HS, Lima GRM, Caldas Filho MRD, Sales IRP, G. et al. *Hyptis suaveolens* (L.) Poit (Lamiaceae), a medicinal plant protective stomach against several gastric ulcer models. J Ethern harmacol 2013;150(3):982–8.
- Boligon AA, de Freitas RB, de Brum TF, Wacruk EP, Klimac, and CV, de Ávila DS, et al. Antiulcerogenic activity of *rutia buxifolia* or gastric ulcers induced by ethanol in rats. Acta Pharmace, ica Sinica, 2014;4(5):358–67.
- Shaker E, Mahmoud H, Mnaa S. Arc. flamm. A read anti-ulcer activity of the extract from Alhagi mauror of (car. thorn). Food and Chemical Toxicology. 2010;48(10):2785-10. http://dx.oi.org/10.1016/j.fct.2010.07.007.
- Abdulla MA, Noor S, Worg K+, Ni HM. Effect of culinary-medicinal lion's mane mushroom, *Hericium erina*, (Bull.: Fr.) Pers. (Aphyllo phoromycetideae) on chanol-indu ed gastric ulcers in rats. Int J Med Mushrooms. 20110:4.
- Bharti S, Wahane L, Kuman J, Protective effect of *Calotropis procera* latex extracts on experime. W induced gastric ulcers in rat. J Ethnopharmacol. 2010;12 140–4.
- Wasman S, Mr. A, Chua LS, Alshawsh MA, Hamdan S. Antioxidant and gastre notective activities of *Andrographis paniculata* (Hempedu Bumi) in *Sprague Vawley* rats. Indian J Exp Biol. 2011;49(10):767–72.
 - ha MME, salga MS, Ali HM, Abdulla MA, Abdelwahab SI, Hadi AHA. G. roprotective activities of *Turnera diffusa* Willd. ex Schult. revisited: Role of butin. J Ethnopharmacol. 2012;141(1):273–81.
 - Antonisamy P, Dhanasekaran M, Ignacimuthu S, Duraipandiyan V, Balthazar JD, Agastian P, et al. Gastroprotective effect of epoxy clerodane diterpene isolated from *Tinospora cordifolia* Miers (Guduchi) on indomethacin-induced gastric ulcer in rats. Phytomed. 2014;21(7):966–9.
- Hajrezaie M, Salehen N, Karimian H, Zahedifard M, Shams K, Al Batran R, et al. Biochanin a gastroprotective effects in ethanol-induced gastric mucosal ulceration in rats. PloS One. 2015;10(3):e0121529.
- Sidahmed HMA, Hashim NM, Abdulla MA, Ali HM, Mohan S, Abdelwahab SI, et al. Antisecretory, gastroprotective, antioxidant and anti-*Helicobcter pylori* activity of Zerumbone from *Zingiber Zerumbet* (L.) Smith. PloS One. 2015;10(3):e0121060.
- Zhao X, Wu Z-X, Zhang Y, Yan Y-B, He Q, Cao P-C, et al. Anti-osteoporosis activity of *Cibotium barometz* extract on ovariectomy-induced bone loss in rats. J Ethnopharmacol. 2011;137(3):1083–8.
- Wu Q, Yang X-W. The constituents of Cibotium barometz and their permeability in the human Caco-2 monolayer cell model. J Ethnopharmacol. 2009;125(3):417–22.
- Cuong NX, Minh CV, Kiem PV, Huong HT, Ban NK, Nhiem NX, et al. Inhibitors of osteoclast formation from rhizomes of *Cibotium barometz*. J Nat Prod. 2009;72(9):1673–7.
- Ong H, Nordiana M. Malay ethno-medico botany in Machang, Kelantan Malaysia. Fitoterapia. 1999;70(5):502–13.
- Ismail IF, Golbabapour S, Hassandarvish P, Hajrezaie M, Abdul Majid N, Kadir FA, et al. Gastroprotective activity of *Polygonum chinense* aqueous leaf extract on ethanol-induced hemorrhagic mucosal lesions in rats. Evid Based Complementary Altern Med. 2012; 9. http://dx.doi.org/10. 1155/2012/404012.
- Adjei S, Amoateng P, Osei-Safo D, Ahedor B, N'guessan B, Addo P, et al. Biochemical and haematological changes following an acute toxicity study of a hydro-ethanolic whole plant extract of *Synedrella nodiflora* (L) Gaertn in male Sprague-Dawley rats. J Med Biomed Sci. 2014;3(1):31–7.
- Rouhollahi E, Moghadamtousi SZ, Hamdi OAA, Fadaeinasab M, Hajirezaie M, Awang H, et al. Evaluation of acute toxicity and gastroprotective activity of Curcuma purpuasrascens Bl. rhizome against ethanol-induced gastric mucosal injury in rats. BMC Complement Altern Med. 2014;14:378.
- Qader SW, Abdulla MA, Chua LS, Najim N, Zain MM, Hamdan S. Antioxidant, total phenolic content and cytotoxicity evaluation of selected Malaysian plants. Molecules. 2011;16(4):3433–43.

- 22. Awah FM, Uzoegwu PN, Oyugi JO, Rutherford J, Ifeonu P, Yao X-J, et al. Free radical scavenging activity and immunomodulatory effect of *Stachytarpheta angustifolia* leaf extract. Food Chem. 2010;119(4):1409–16.
- Lai H, Lim Y. Evaluation of antioxidant activities of the methanolic extracts of selected ferns in Malaysia. Wounds. 2011;10:11.
- Halabi MF, Shakir RM, Bardi DA, Al-Wajeeh NS, Ablat A, Hassandarvish P, et al. Gastroprotective activity of Ethyl-4-[(3, 5-di-tert-butyl-2-hydroxy benzylidene) Amino] benzoate against ethanol-induced gastric mucosal ulcer in rats. PloS One. 2014;9(5):e95908.
- 25. AlRashdi AS, Salama SM, Alkiyumi SS, Abdulla MA, Hadi AHA, Abdelwahab SI, et al. Mechanisms of gastroprotective effects of ethanolic leaf extract of *Jasminum sambac* against HCI/ethanol-induced gastric mucosal injury in rats. Evid Based Complement Alternat Med. 2012;2012:1.
- da Silva LM, Allemand A, Mendes DAG, dos Santos AC, André E, de Souza LM, et al. Ethanolic extract of roots from Arctium lappa L. accelerates the healing of acetic acid-induced gastric ulcer in rats: Involvement of the antioxidant system. Food Chem Toxicol. 2013;51:179–87.
- Abdelwahab SI, Taha MME, Abdulla MA, Nordin N, Hadi AHA, Mohan S, et al. Gastroprotective mechanism of *Bauhinia thonningii* Schum. J Ethnopharmacol. 2013;148(1):277–86.
- Nordin N, Salama SM, Golbabapour S, Hajrezaie M, Hassandarvish P, Kamalidehghan B, et al. Anti-ulcerogenic effect of methanolic extracts from *Enicosanthellum pulchrum* (King) heusden against ethanol-induced acute gastric lesion in animal models. PloS One. 2014;9(11):e111925.
- Amaral GP, de Carvalho NR, Barcelos RP, Dobrachinski F, Portella RDL, da Silva MH, Lugokenski TH, Dias GRM, da Luz SCA, Boligon AA, Athayde ML, Villetti MA, Antunes SFA, Fachinetto R. Protective action of ethanolic extract of *Rosmarinus officinalis* L. in gastric ulcer prevention induced by ethanol in rats. Food Chem Toxicol. 2013;55:48–55.
- Mishra V, Agrawal M, Onasanwo SA, Madhur G, Rastogi P, Pandey HP, Palit G, Narender T. Anti-secretory and cyto-protective effects of chebulinic acid isolated from the fruits of *Terminalia chebula* on gastric ulcers. Phytomedicine. 2013;20:506–11.
- Jainu M, Mohan KV, Devi CSS. Gastroprotective effect of *Cissus* quadrangularis extract in rats with experimentally induced ulcer. Int Med Res. 2006;123:799–806.
- Ibrahim IAA, Qader SW, Abdulla MA, Nimir AR, Abdelwahab S, Al-bayaty Effects of *Pithecellobium jiringa* ethanol extract against ethan induced gastric mucosal injuries in *Sprague-Dawley* rats. Molecules. 2006;1, 2796–811

L

- Qader SW, Abdulla MA, Chua LS, Sirat HM, Hamdan S, ring macologic mechanisms underlying gastroprotective activities of the fractions obtained from *Polygonum minus* in *Sprague Dawley* rats. Intel Mol Sci. 201 2;13:1481–96.
- Al Batran R, Al-Bayaty F, Al-Obaidi MMU, Abdualkade, M, Hard HA, Ali HM, et al. In vivo antioxidant and antiulcer action of *Parkia speciosa* ethanolic leaf extract against ethanol-induced gastric up and parking plos one. 2013;8(5):e64751.
- Ketuly KA, Hadi AH, Golbabapour S, Hajre ai, M, Hussandarvish P, Ali HM, et al. Acute toxicity and gastrop. action studies with a newly synthesized steroid. PLoS One. 2013;8(1):55929.
- Kobayashi T, Ohta Y, Yoshino Makoz, S. Teprenone promotes the healing of acetic acid-induced or mic gastric ulcers in rats by inhibiting neutrophil infiltration and lipid periodiation in ulcerated gastric tissues. Pharmacol Res. 1001;45 – -30.
- Fard AA, Hajrezaie M, Kaono A, Sefideh FA, Salama SM, Al-Najar ZA, et al. The efforts of combined Adiponectin-Metformin on glucose and lipids levels in homenand ac te toxicity and anti-ulcerogenic activity of Adiponectine air cethanol-induced gastric mucosal injuries in rat. Mole ules. 201, o:9534–52.

osal lesions in rats. Life Sci. 2000;67:2647–53.

- Lima P, Bonamin F, Calvo TR, Vilegas W, Santos LC, Rozza AL, et al. Effects of the ethyl acetate fraction of *Alchornea triplinervia* on healing gastric ulcer in rats. Pharmaceuticals. 2011;4:1423–33.
- Salga MS, Ali HM, Abdella MA, Abdelwabab SI. Gastroprotective activity and mechanisms of novel dichlorido-zinc(II)-4-2-(5- methoxybenzylidene amino)ethyl) piperazin-I-iumphenolate complex on ethanol-induced gastric ulceration. Chem Biol Interact. 2012;195:144–53.
- Abdelwahab SI, Moham S, Abdulla MA, Sukari MS, Abdel AB, Taha MME, et al. The methanolic extract of *Boesenbergia rotunda* (L) Mansf and its major compound pintostrobin induced anti-ulcerogenic property in vivo: Possible involvement of indirect antioxidant action. J Ethnopharmacol. 2011; 137:963–70.

- 42. Salga MS, Ali HM, Abdulla MA, Abdelwahab SI, Hussain PD, Hadi AHA. Mechanistic Studies of the anti-ulcerogenic activity and acute toxicity evaluation of Dichlorido-Copper (II)-4-(2-5-Bromobenzylideneamino) ethyl) Piperazin-1-ium Phenolate complex against ethanol-induced gastric injury in rats. Molecules. 2011;16:8654–69. doi:10.3390/molecules16108654.
- Indran M, Mahmood AA, Kuppusamy UR. Protective effect of *Carica papaya* L leaf extract against alcohol induced acute gastric damage and blood oxidative stress in rats. West Indian Med J. 2008;57(4):323–6.
- 44. Sidahmed HMA, Hashim NM, Amir J, Abdulla MA, Hadi AHA, Ab delwahab SI, et al. Pyranocycloartobiloxanthone A, a novel gastroprotective compound from *Artocarpus obtusus* Jarret, against ethanol-induced acute gastic ulce in vivo. Phytomed. 2013;20(10):834–43.
- 45. Moghadamtousi SZ, Rouhollahi E, Karimian H, Fada asab M, Abdub MA, Kadir HA. Gastroprotective activity of *Annona muricate* aves ag inst ethanol-induced gastric injury in rats via Hsr 707bax involument. Drug Des Dev Ther. 2014;8:2099–111.
- 46. Golbabapour S, Hajrezaie M, Hassandarvish S, Abdul M, jid N, Hadi AHA, Nordin N, et al. Acute toxicity and a stropped stive size of *M. pruriens* in ethanol-induced gastric mucosa injunction rats. bioMed Res Int 2013: 13. http://dx.doi.org/10.1155/2011/974185.
- Rokutan K. Role of heat shock toteins in g stric mucosal protection. J Gastroenterol Hepatol. 200;15, 9.
- Dhiyaaldeen SM, Ar. TA, Darvish, J. Mustafa IF, Jamil MM, Rouhollahi E, et al. Protective effect of (1-(4-hydroxy-phenyl)-3-m-tolylpropenone chalcone in indo. the conducedgastric reosive damage in rats. BMC Vet Res. 2014;10:961.
- Sownd Chain K, Kans SC. Protective effect of ethyl acetate fraction of *Acacia fc rug.* DC against ethanol-induced gastric ulcer in rats. J Ethnopher nacor 2013;148(1):175–81.
- 50. Hor SY, Ahmad M, Farsi E, Lim CP, Asmawi MZ, Yam MF. Acute and hybehronic ral toxicity of *Coriolus versicolor* standardized water extract in *gue-Dawley* rats. J Ethnopharmacol. 2011;137(3):1067–76.
- 1. Rai m NA, Hassandarvish P, Golbabapour S, Ismail S, Tayyab S, Abdulla MA. Gastroprotective effect of ethanolic extract of *Curcuma xanthorrhiza* leaf against ethanol-induced gastric mucosal lesions in *Sprague-Dawley* rats. BioMed Res Int. 2014; http://dx.doi.org/10.1155/2014/416409
- Hajrezaie M, Golbabapour S, Hassandarvish P, Gwaram NS, Hadi AHA, et al. Acute toxicity and gastroprotection studies of a new Schiff base derived Copper (II) Complex against thanol induced acute gastric lesions in rats. PloS One. 2012;7(12):e51537.
- Abdulla MA, Ali HM, Abdul-Aziz AK, et al. Evaluation of the anti-ulcer activities of *Morus alba* extracts in experimentally-induced gastric ulcer in rats. Biomed Res-India. 2009;20(1):35–9.
- Thanabhorn S, Jaijoy K, Thamaree S, Ingkaninan K, Panthong A. Acute and subacute toxicity study of the ethanol extract from Lonicera japonica Thunb. J Ethnopharmacol. 2006;107(3):370–3.
- Mahmood AA, Mariod AA, Al-Bayaty F, Abdel-Wahab SI. Anti-ulcerogenic activity of Gynura procumbens leaf extract against experimentally-induced gastric lesions in rats. J Med Plants Res. 2010;4(8):685–91.
- 56. OECD D. OECD Guideline for testing of chemicals. Env Med J. 2005

Submit your next manuscript to BioMed Central and we will help you at every step:

- We accept pre-submission inquiries
- Our selector tool helps you to find the most relevant journal
- We provide round the clock customer support
- Convenient online submission
- Thorough peer review
- Inclusion in PubMed and all major indexing services
- Maximum visibility for your research

Submit your manuscript at www.biomedcentral.com/submit

