CASE REPORT Open Access

# Docosahexaenoic acid in ARSACS: observations in two patients



Ivana Ricca<sup>1</sup>, Alessandra Tessa<sup>1</sup>, Rosanna Trovato<sup>1</sup>, Giacomo Maria Bacci<sup>2</sup> and Filippo Maria Santorelli<sup>1\*</sup>

# Abstract

**Background:** Spastic ataxia of Charlevoix-Saguenay is a neurodegenerative condition due to mutations in the SACS gene and without a cure. Attempts to treatments are scarce and limited to symptomatic drugs.

**Case presentation:** Two siblings harboring biallelic variants in SACS underwent oral supplementation (600 mg/die) with docosahexaenoic acid (DHA), a well-tolerated dietary supplement currently used in SCA38 patients. We assessed over a 20 month-period clinical progression using disease-specific rating scales.

**Conclusions:** DHA was safe over a long period and well-tolerated by the two patients; both showed a stabilization of clinical symptoms, rather than the expected deterioration, warranting additional investigations in patients with mutations in *SACS*.

Keywords: ARSACS, Sacsin, 6-min-walking test (6MWT)

# **Background**

Autosomal recessive spastic ataxia of Charlevoix-Saguenay (ARSACS) is a relatively common early-onset inherited disorder characterized by the combination of cerebellar ataxia, pyramidal signs, peripheral neuropathy and retinal involvement [1]. ARSACS is due to mutations in SACS, which encodes sacsin, a molecular chaperone involved in protein quality control, mitochondrial network dynamics and neurofilament homeostasis. The pathological mechanisms underlying neurodegeneration in sacsin-mutated neurons are not fully understood. A recent study in neuronal models of sacsin depletion suggests that loss of the protein could selectively impair mitophagy, leading to accumulation of damaged mitochondria and subsequent bioenergetic dysfunction, increased levels of oxidative stress products, and peroxidation of membrane phospholipids [2]. The hypothesis of bioenergetic and autophagy dysfunction in ARSACS pathogenesis suggests a potential therapeutic role for agents targeting these pathways.

Docosahexaenoic acid (DHA) is a well-tolerated dietary supplement able to cross the blood-brain barrier. It is the main component of brain phospholipids and is essential for normal central nervous system development. DHA derives mainly from diet and liver metabolism, while production within the brain itself is limited [3]. DHA has several neurobiological effects. It has neuroprotective properties, promoting neuronal survival and repair through neurotrophic, antiapoptotic and antiinflammatory signaling [4]. By blocking mTOR signaling, DHA also stimulates the autophagic pathway [5]. It is used in other neurodegenerative disorders characterized by cerebellar and pyramidal tract involvement, such as in patients with spinocerebellar ataxia 38 [6, 7] and in mouse models of Friedreich's ataxia [8]. DHA is usually safe and well-tolerated, though adverse effects include gastrointestinal discomfort and diarrhea.

# **Case presentation**

We here report clinical observations in two siblings with ARSACS who underwent DHA oral supplementation, 600 mg per day, for 20 months. Their full clinical and molecular data have been described elsewhere [9].

Full list of author information is available at the end of the article



© The Author(s). 2020 **Open Access** This article is licensed under a Creative Commons Attribution 4.0 International License, which permits use, sharing, adaptation, distribution and reproduction in any medium or format, as long as you give appropriate credit to the original author(s) and the source, provide a link to the Creative Commons licence, and indicate if changes were made. The images or other third party material in this article are included in the article's Creative Commons licence, unless indicated otherwise in a credit line to the material. If material is not included in the article's Creative Commons licence and your intended use is not permitted by statutory regulation or exceeds the permitted use, you will need to obtain permission directly from the copyright holder. To view a copy of this licence, visit http://creativecommons.org/licenses/by/4.0/. The Creative Commons Public Domain Dedication waiver (http://creativecommons.org/publicdomain/zero/1.0/) applies to the data made available in this article, unless otherwise stated in a credit line to the data.

<sup>\*</sup> Correspondence: filippo3364@gmail.com

<sup>&</sup>lt;sup>1</sup>Molecular Medicine, IRCCS Fondazione Stella Maris, via dei Giacinti 2- 56128 Calambrone-, Pisa, Italy

Ricca et al. BMC Neurology (2020) 20:215 Page 2 of 4

**Table 1** SPRS, SARA, DSI-ARSACS, 10MWT and 6MWT scores in patients 1 and 2 before starting DHA and after 6, 12 and 20 months of DHA treatment

	P1				P2			
	TO	6 mo	12 mo	20 mo	T0	6 mo	12 mo	20 mo
SPRS	16	17	15.5	13	12	9.5	10	10
SARA	7	8.75	11.5	8	9	7.5	11	8
DSI-ARSACS	11	9.5	7.5	9.5	9	9.5	8.5	9.5
10MWT (sec)	15.8	14.2	13.8	15.4	9.9	9.2	9.6	9.8
6MWT (m)	252	253	264	250	400	475	434	434.5

Briefly, P1 is a 41-year-old woman affected by ataxicspastic signs, evident from the age of 15 years. Her clinical evaluation before starting DHA supplementation (T0, 39 years) showed moderate spastic-ataxic gait, mild dysarthria, mild diffuse leg weakness and dysmetria, bilateral Babinski sign, pes cavus and hammertoes. She scored 16/52 and 7/40 on the Spastic Paraplegia Rating Scale (SPRS) [10] and the Scale for the Assessment and Rating of Ataxia (SARA) [11], respectively. Her diseasespecific severity index (DSI-ARSACS) [12] score was 11/ 32. She completed the 10-m walking test (10MWT) [13] in 15.8 s and covered a distance of 252 m on the 6-min walking test (6MWT) [13]. Electroneurography showed severe sensorimotor axonal and demyelinating polyneuropathy. Brain MRI documented mild cerebellar atrophy, prominent in the cerebellar vermis, and hypointense stripes in the pons. Spine MRI was normal. Her 40-yearold brother (case P2) displayed a similar neurological phenotype, present from the age of 16. Before starting DHA, his SPRS, SARA and DSI-ARSACS scores were 12/52, 9/40 and 9/32, respectively. He performed the 10MWT in 9.9 s and walked 400 m on the 6MWT. MRI showed slight atrophy of the superior cerebellar vermis, corpus callosum thinning, and cervical spinal cord atrophy. Neurophysiological examinations were consistent with sensorimotor axonal polyneuropathy.

Over the 20-month period, DHA was safe and welltolerated by the two patients; both showed an overall stabilization of clinical symptoms, as measured by SARA, SPRS, DSI-ARSACS, 6MWT and 10MWT (Table 1; Fig. 1), rather than the expected deterioration [14, 15]. After DHA supplementation, P1 had SPRS, SARA, and DSI-ARSACS scores of 13/52, 8/40 and 9.5/32, respectively. She showed a mild improvement in lower limbs functions (DSI-ARSACS items 5-7) and a mild deterioration of the upper right limb dexterity (SARA items 5 and 7; DSI-ARSACS item 3). She performed the 10MWT in 15.4 s and walked 250 m on the 6MWT. Her brother's scores were SPRS 10/52, SARA 8/40, and DSI-ARSACS 9.5/52. He showed mild improvement in speech (SARA item 4; DSI-ARSACS item 1) and in lower limb functions (DSI-ARSACS items 5 and 7) and a mild deterioration of right limbs dexterity (SARA items 5 and 8; DSI-ARSACS item 3). He did the 10MWT in 9.8 s and walked 434.5 m on the 6MWT. In both P1 and P2 the health-related guality of life scores assessed through the EQ-5D-3 L [16]

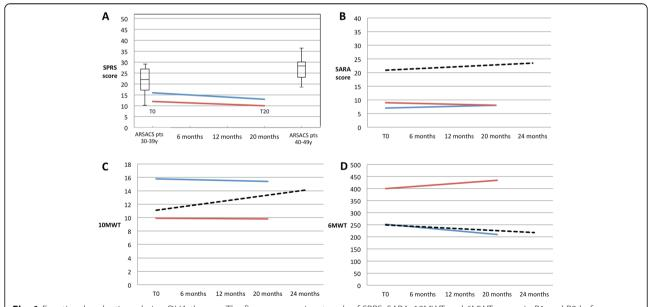

**Fig. 1** Functional evaluations during DHA therapy. The figure summarizes trends of SPRS, SARA, 10MWT and 6MWT scores in P1 and P2 before starting DHA (T0) and after 20 months of treatment. The SPRS (**a**) and SARA (**b**) scores, time taken to perform the 10MWT (seconds) (**c**), and meters covered on the 6MWT (**d**) are reported for both patients (P1, blue lines; P2, red lines). The box-plots in (**a**) display the SPRS scores of ARSACS patients in the age groups 30–39 and 40–49 (derived from [15]). The dashed lines in (**b**), (**c**) and (**d**) represent the motor performance trends reported in the literature in aged-matched ARSACS patients with spastic-ataxic diseases measured by SARA, 10MWT and 6MWT (reported in [14])

Ricca et al. BMC Neurology (2020) 20:215 Page 3 of 4

questionnaire were unchanged. However, at 20 months of therapy, serum low-density lipoprotein (LDL) and total cholesterol levels in P1 were found, by chance, to be raised (241 [normal < 100] and 282 mg/dL [normal < 200], respectively). These findings may indicate familial hypercholesterolemia (FH). Indeed, the patients' neurologically-healthy father had died at the age of 40 of myocardial infarction linked to severe hypercholesterolemia. Reviewing blood tests previously performed in P1, we noticed that her basal LDL and total cholesterol levels were already high at T0 (177 and 241 mg/ dL, respectively). HDL cholesterol levels were in the normal range at T0 (50 mg/dL) and low after 20 months (30 mg/dL [normal > 40). Triglycerides levels were always in the normal range (62 mg/dL at T0 and 54 mg/ dL after 20 months [normal < 150]). Informed of the cardiovascular risks related to dyslipidaemia, because of lack of sufficient data about the safety of DHA administration in subjects with LDL cholesterol elevation and/ or FH, both patients chose to interrupt treatment.

# **Discussion and conclusion**

Description of pharmacological management in rare neurodegenerative conditions is useful to advice patients in case of self-administration and use of over-the-counter drugs, especially when no cures are seen over the horizon [17]. The reported data suggest that DHA supplementation in ARSACS patients seems to be safe and well tolerated and a promising add-on therapy in the complex treatment of this condition. Nevertheless, our anecdotal report should be read in view of future investigations in larger groups of subjects also to confirm long-term safety.

DHA supplementation is associated with modifications in lipids profile and some studies suggest that DHA down-regulates expression of LDL receptors and LDL-cholesterol clearance [18]. Therefore during DHA administration, lipoprotein pools in plasma should be monitored, especially in subjects with FH.

## Abbreviations

SPRS: Spastic Paraplegia Rating Scale; SARA: Scale for the Assessment and Rating of Ataxia; DSI-ARSACS: Disease-specific severity index for adults with autosomal recessive spastic ataxia of Charlevoix-Saguenay (ARSACS); 10MWT: 10-m-walking test; 6MWT: 6-min-walking test; P1 / P2: Patient 1 / patient 2; DHA: Docosahexaenoic acid; T0: Before treatment;; 6 mo / 12 mo / 20 mo: After 6 / 12 / 20 months of treatment

## Acknowledgments

We thank Catherine J. Wrenn for expert editorial assistance and useful discussion.

### Authors' contributions

IR designed the study, served as study investigator, enrolled patients, and collected and assembled the data. AT, RT, GMB, and FMS analyzed and interpreted the data. IR and FMS prepared, revised, and reviewed the manuscript; and approved the final manuscript for publication. All authors read and approved the final manuscript.

### **Funding**

This study was partially supported by the Italian Ministry of Health-Ricerca Finalizzata RF-2016-02361610 (to FMS), and the E-RARE-3 Joint Transnational Call grant "Preparing therapies for autosomal recessive ataxias" (PREPARE) (MoH; project 3398 to FMS). The funding body did not have roles in the design of the study and data collection, analysis, and interpretation and did not play any role in writing the manuscript.

### Availability of data and materials

All data generated or analyzed during this study are included in this published article.

### Ethics approval and consent to participate

The study was approved by the Institutional Ethic Committee. Written consent was obtained from all study participants patients for this study.

### Consent for publication

Written consent was obtained from study participants for publication of the

### Competing interests

The authors declare that they have no competing interests.

### **Author details**

<sup>1</sup>Molecular Medicine, IRCCS Fondazione Stella Maris, via dei Giacinti 2- 56128 Calambrone-, Pisa, Italy. <sup>2</sup>Pediatric Ophthalmology Unit, Meyer Children's Hospital, University of Florence, Florence, Italy.

Received: 13 January 2020 Accepted: 21 May 2020 Published online: 28 May 2020

### References

- Duquette A, Brais B, Bouchard J-P, Mathieu J. Clinical presentation and early evolution of spastic ataxia of Charlevoix-Saguenay. Mov Disord. 2013;28: 2011–4. https://doi.org/10.1002/mds.25604.
- Morani F, Doccini S, Sirica R, Paterno M, Pezzini F, Ricca I, et al. Functional Transcriptome analysis in ARSACS KO cell model reveals a role of Sacsin in autophagy. Sci Rep. 2019;9:11878. https://doi.org/10. 1038/s41598-019-48047-x.
- Rapoport SI, Rao JS, Igarashi M. Brain metabolism of nutritionally essential polyunsaturated fatty acids depends on both the diet and the liver. Prostaglandins Leukot Essent Fat Acids. 2007;77:251–61. https://doi.org/10. 1016/j.plefa.2007.10.023.
- Bazan NG. Neuroprotectin D1-mediated anti-inflammatory and survival signaling in stroke, retinal degenerations, and Alzheimer's disease. J Lipid Res. 2009;50(Supplement):S400–5. https://doi.org/10.1194/jlr.R800068-JLR200.
- Shirooie S, Nabavi SF, Dehpour AR, Belwal T, Habtemariam S, Argüelles S, et al. Targeting mTORs by omega-3 fatty acids: a possible novel therapeutic strategy for neurodegeneration? Pharmacol Res. 2018;135:37–48. https://doi. org/10.1016/j.phrs.2018.07.004.
- Manes M, Alberici A, Di Gregorio E, Boccone L, Premi E, Mitro N, et al. Docosahexaenoic acid is a beneficial replacement treatment for spinocerebellar ataxia 38. Ann Neurol. 2017;82:615–21. https://doi.org/10. 1002/ana.25059.
- Manes M, Alberici A, Di Gregorio E, Boccone L, Premi E, Mitro N, et al. Longterm efficacy of docosahexaenoic acid (DHA) for Spinocerebellar Ataxia 38 (SCA38) treatment: an open label extension study. Parkinsonism Relat Disord. 2019;63:191–4. https://doi.org/10.1016/j.parkreldis.2019.02.040.
- Abeti R, Uzun E, Renganathan I, Honda T, Pook MA, Giunti P. Targeting lipid peroxidation and mitochondrial imbalance in Friedreich's ataxia. Pharmacol Res. 2015;99:344–50. https://doi.org/10.1016/j.phrs.2015.05.015.
- Ricca I, Morani F, Bacci GM, Nesti C, Caputo R, Tessa A, et al. Clinical and molecular studies in two new cases of ARSACS. Neurogenetics. 2019;20:45– 9. https://doi.org/10.1007/s10048-019-00564-7.
- Schüle R, Holland-Letz T, Klimpe S, Kassubek J, Klopstock T, Mall V, et al. The spastic paraplegia rating scale (SPRS): a reliable and valid measure of disease severity. Neurology. 2006;67:430–4. https://doi.org/10.1212/01.wnl. 0000228242.53336.90.
- 11. Schmitz-Hübsch T, du Montcel ST, Baliko L, Berciano J, Boesch S, Depondt C, et al. Scale for the assessment and rating of ataxia: development of a new

Ricca et al. BMC Neurology (2020) 20:215 Page 4 of 4

- clinical scale. Neurology. 2006;66:1717–20. https://doi.org/10.1212/01.wnl. 0000219042.60538.92.
- Gagnon C, Brais B, Lessard I, Lavoie C, Côté I, Mathieu J. Development and validation of a disease severity index for ataxia of Charlevoix-Saguenay. Neurology. 2019;93:e1543–9. https://doi.org/10.1212/WNL. 0000000000008313.
- Lessard I, Brais B, Côté I, Lavoie C, Synofzik M, Mathieu J, et al. Assessing mobility and balance in autosomal recessive spastic Ataxia of Charlevoix-Saguenay population: validity and reliability of four outcome measures. J Neurol Sci. 2018;390:4–9. https://doi.org/10.1016/j.jns.2018.03.033.
- Gagnon C, Lessard I, Lavoie C, Côté I, St-Gelais R, Mathieu J, et al. An exploratory natural history of ataxia of Charlevoix-Saguenay. Neurology. 2018;91:e1307–11. https://doi.org/10.1212/WNL.00000000000006290.
- Gagnon C, Brais B, Lessard I, Lavoie C, Côté I, Mathieu J. From motor performance to participation: a quantitative descriptive study in adults with autosomal recessive spastic ataxia of Charlevoix-Saguenay. Orphanet J Rare Dis. 2018;13:165. https://doi.org/10.1186/s13023-018-0898-z.
- Scalone L, Cortesi PA, Ciampichini R, Mantovani G, Cesana GML. Health Related Quality of Life norm data of the general population in Italy: results using the EQ-5D-3L and EQ-5D-5L instruments. Epidemiol Biostat Public Heal. 2015;12:e 1 1 4 5 7/1 –e 1 1 4 5 7/1 5.
- Bellofatto M, De Michele G, Iovino A, Filla A, Santorelli FM. Management of Hereditary Spastic Paraplegia: a systematic review of the literature. Front Neurol. 2019;10:3. https://doi.org/10.3389/fneur.2019.00003.
- Jacobson TA, Glickstein SB, Rowe JDSP. Effects of eicosapentaenoic acid and docosahexaenoic acid on low-density lipoprotein cholesterol and other lipids: a review. J Clin Lipidol. 2012;6(1):5–18.

### **Publisher's Note**

Springer Nature remains neutral with regard to jurisdictional claims in published maps and institutional affiliations.

# Ready to submit your research? Choose BMC and benefit from:

- fast, convenient online submission
- thorough peer review by experienced researchers in your field
- rapid publication on acceptance
- support for research data, including large and complex data types
- gold Open Access which fosters wider collaboration and increased citations
- maximum visibility for your research: over 100M website views per year

# At BMC, research is always in progress.

Learn more biomedcentral.com/submissions

