Open Access

Check for updates

Correction to: Ultra-high field MR angiography in human migraine models: a 3.0 T/7.0 T comparison study

Casper Emil Christensen¹, Samaira Younis¹, Ulrich Lindberg², Vincent Oltman Boer³, Patrick de Koning⁴, Esben Thade Petersen^{3,5}, Olaf Bjarne Paulson⁶, Henrik Bo Wiberg Larsson², Faisal Mohammad Amin^{1†} and Messoud Ashina^{1*†}

Correction to: J Headache Pain https://doi.org/10.1186/s10194-019-0996-x

After publication of the original article [1], the authors have notified us that an updated version of Figures 1, 2 and 3 should have been published. The incorrect and revised figures can be found below.

Incorrect figures:

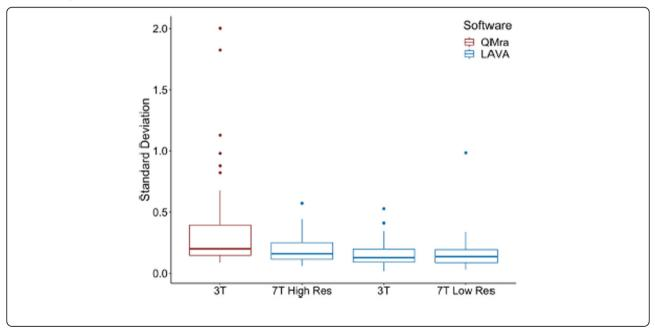

* Correspondence: ashina@dadInet.dk

The original article can be found online at https://doi.org/10.1186/s10194-019-0996-x

[†]Faisal Mohammad Amin and Messoud Ashina contributed equally to this work. ¹Danish Headache Center and Department of Neurology, Rigshospitalet Glostrup, Faculty of Health and Medical Sciences, University of Copenhagen, Valdemar Hansens Vej 5, 2600 Glostrup, Denmark

Full list of author information is available at the end of the article



© The Author(s). 2019 Open Access This article is distributed under the terms of the Creative Commons Attribution 4.0 International License (http://creativecommons.org/licenses/by/4.0/), which permits unrestricted use, distribution, and reproduction in any medium, provided you give appropriate credit to the original author(s) and the source, provide a link to the Creative Commons license, and indicate if changes were made.

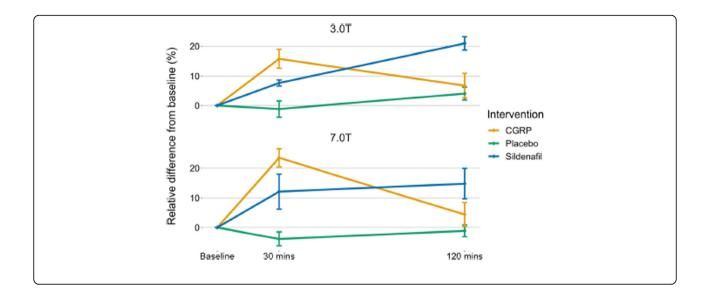

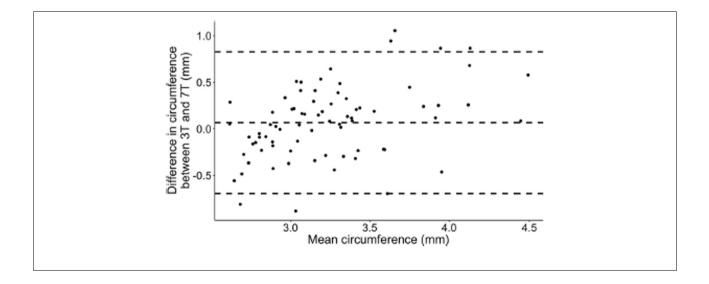

Revised figures:

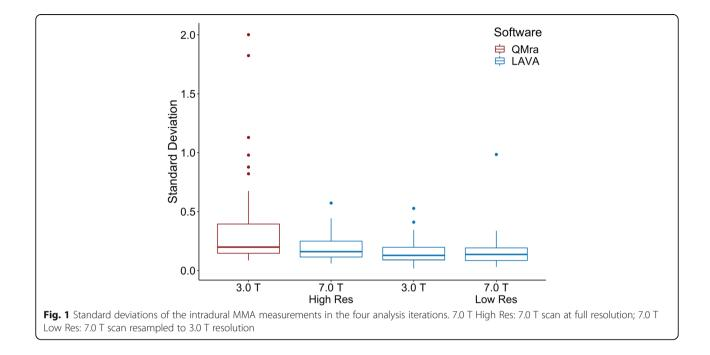

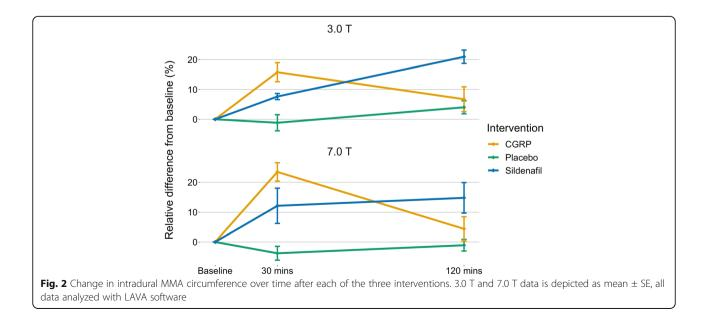

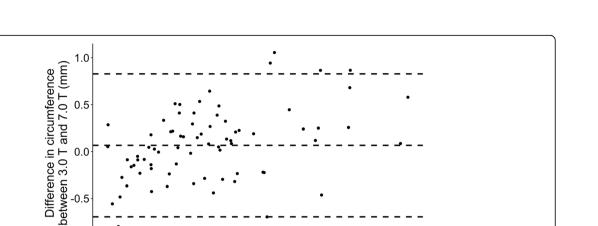

Fig. 3 Bland-Altmann plot depicting agreement between circumference measurements of intradural MMA 3.0 T vs 7.0 T within subject, within drug, within time point analyzed with LAVA software. Each point represents difference in circumference between 3.0 T and 7.0 T as a function of mean of the two measurements, Dashed lines are overall mean of differences ±2SD

The original article has been corrected.

Author details

¹Danish Headache Center and Department of Neurology, Rigshospitalet Glostrup, Faculty of Health and Medical Sciences, University of Copenhagen, Valdemar Hansens Vej 5, 2600 Glostrup, Denmark. ²Functional Imaging Unit, Department of Clinical Physiology, Nuclear Medicine and PET, Rigshospitalet, Faculty of Health and Medical Sciences, University of Copenhagen, Copenhagen, Denmark. ³Danish Research Centre for Magnetic Resonance, Centre for Functional and Diagnostic Imaging and Research, Amager and Hvidovre Hospital, Copenhagen, Denmark. ⁴Division of Image Processing, Department of Radiology, Leiden University Medical Center, Leiden, Netherlands. ⁵Center for Magnetic Resonance, Department of Health Technology, Technical University of Denmark, Kgs Lyngby, Denmark. ⁶Neurobiology Research Unit, Department of Neurology, Rigshospitalet Blegdamsvej, Faculty of Health and Medical Sciences, University of Copenhagen, Copenhagen, Denmark.

Received: 13 May 2019 Accepted: 13 May 2019 Published online: 28 May 2019

Reference

 Christensen et al (2019) Ultra-high field MR angiography in human migraine models: a 3.0 T/7.0 T comparison study. J Headache Pain 20:48. https://doi. org/10.1186/s10194-019-0996-x