

**CASE REPORT**

**Open Access**

# Spontaneous dural tear leading to intracranial hypotension and tonsillar herniation in Marfan syndrome: a case report

Aqueel H Pabaney<sup>1</sup>, Farhan A Mirza<sup>\*2</sup>, Nadir A Syed<sup>1</sup> and Humera Ahsan<sup>3</sup>

## Abstract

**Background:** We describe the case of a 38 year old male with Marfan syndrome who presented with orthostatic headaches and seizures.

**Case Presentation:** The patient was diagnosed with Spontaneous Intracranial Hypotension secondary to CSF leaks, objectively demonstrated by MR Myelogram with intrathecal contrast. Epidural autologous blood patch was administered at the leakage site leading to significant improvement.

**Conclusion:** Our literature search shows that this is the second reported case of a Marfan patient presenting with symptomatic spontaneous CSF leaks along with tonsillar herniation.

## Background

Spontaneous intracranial hypotension (SIH) is an under diagnosed entity that was first described by Schaltenbrand in 1938 [1]; however, a more objective description of SIH was later proposed as a "decrease in CSF pressure to less than 60 mm H<sub>2</sub>O associated with occipital headaches [2,3]". An emergency department based study estimated the annual incidence of SIH to be 5 per 100,000 [4]; this condition is twice as common in females [5].

A traumatic event and generalized connective tissue disorders (CTDs) are amongst the commonest etiologies for SIH. Among the CTDs, Marfan,[6-8] Ehlers-Danlos type II [9] and autosomal dominant polycystic kidney disease [10] are associated with spontaneous CSF leaks leading to SIH.

SIH can present in a variety of ways including *orthostatic* headache, diplopia, tinnitus, photophobia, hyperacusis and vomiting [11-13]. On clinical examination, bradycardia, nystagmus, Abducens nerve palsy and neck stiffness are common findings [14,15]. Radiologically, there are 5 characteristic features of SIH on MR imaging: 1. Subdural fluid collections; 2.Enhancement of pachymeninges; 3. Engorgement of venous structures; 4. Pitu-

itary hyperemia; 5. Sagging of the brain (acronym: **SEEPS**) [16]. MR Myelography with intrathecal contrast is considered the imaging modality of choice to accurately locate the CSF leak [3].

We present a case of intracranial hypotension secondary to a spontaneous dural tear in an adult patient with Marfan syndrome.

## Case Presentation

Our patient, a 38 year old male, diagnosed case of Marfan's syndrome, presented with complaints of orthostatic headaches and one episode of seizure. His current illness started 15 days ago with bilateral neck pain, which progressed to a holocranial headache which would get markedly worse on sitting, standing or bending forward and relieved by lying down. These symptoms progressed over the past 2 weeks and on the day of presentation he suffered a generalized tonic - clonic seizure which prompted admission. There was no history of trauma.

On examination, our patient was hemodynamically stable and afebrile. He displayed characteristic marfanoid features including micrognathia, tall and lean stature, disproportionately long limbs and joint hypermobility. On detailed neurological examination, he was drowsy but arousable to vocal commands and had no signs of meningeal irritation. Cranial nerves, motor, sensory and cere-

\* Correspondence: farhan.amirza@gmail.com

<sup>2</sup> Medical College, Aga Khan University Hospital, Stadium Road, P.O. Box 3500, Karachi, Pakistan

Full list of author information is available at the end of the article

bellar examination was unremarkable except for bilaterally up going plantars.

Routine blood tests were normal. MRI brain with contrast revealed pachymeningitis (Figure 1a), atlanto-axial subluxation, cerebellar tonsillar herniation and flattening of pontine surface (Figure 1b). Since the clinico-radiological findings were suggestive of spontaneous intracranial hypotension probably secondary to a dural tear, an MR myelogram study with intrathecal contrast was performed that demonstrated expansion of thecal sac, more marked in the lumbosacral region with multiple dilated out-pouchings in the sacral regions, S1-3, representing dural ectasias (Figure 2a). Accumulation of fluid in the posterior para-spinal muscles was also observed (Figure 2b), further strengthening the suspicion of CSF leaks.

An autologous epidural blood patch using 25 ml of blood was applied at L4/5 level. This procedure resulted in marked improvement and almost complete resolution of his symptoms over the next 96 hours. In the first 48 hours after the procedure, strict recumbent position was maintained. He was then discharged with instructions to gradually resume sitting posture from complete bed rest by adding one to two pillows under his head every day. This was continued until he was able to stand upright without headaches.

He was followed up regularly as an outpatient for the next 6 months with no evidence of any complications or

recurrence and returned to normal baseline activity and lifestyle.

## Discussion

Spontaneous intracranial hypotension (SIH) is increasingly recognized as a clinically variable syndrome caused by non-traumatic CSF leaks. Connective tissue disorders (CTDs) like Marfan syndrome are the most important predisposing conditions.

There is only one case report in the literature that links spontaneous CSF leak complicated by tonsillar herniation in a Marfan patient [17]. This complication was also seen in our patient.

Tonsillar herniation is considered a part of the SIH complex and has been labeled as "acquired Chiari - Malformation I (CM-I)" [17]. Lack of awareness or erroneous diagnoses has been reported to lead to unnecessary surgical intervention such as suboccipital craniectomy for posterior fossa decompression in an attempt to treat intractable headaches thought to be caused by tonsillar herniation; only later was it realized that the real cause of headaches was SIH secondary to CSF leaks [17].

Amongst the major abnormalities detected on an MRI study, thickening of pachymeninges and engorgement of venous sinuses occur as a result of vascular dilation to compensate for the reduced CSF volume in accordance with the Monro-Kellie hypothesis [18].

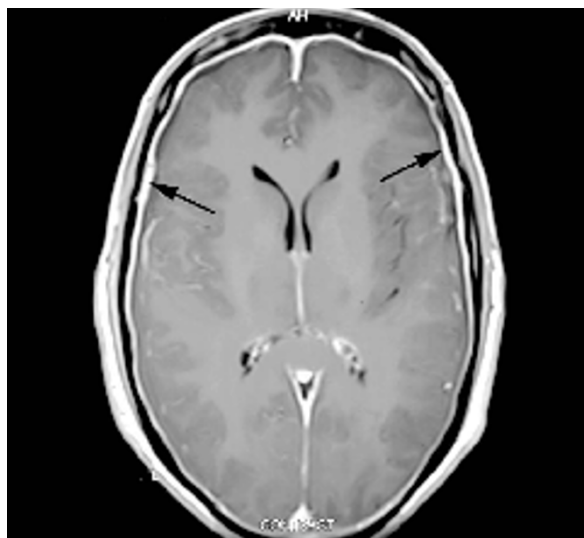

A



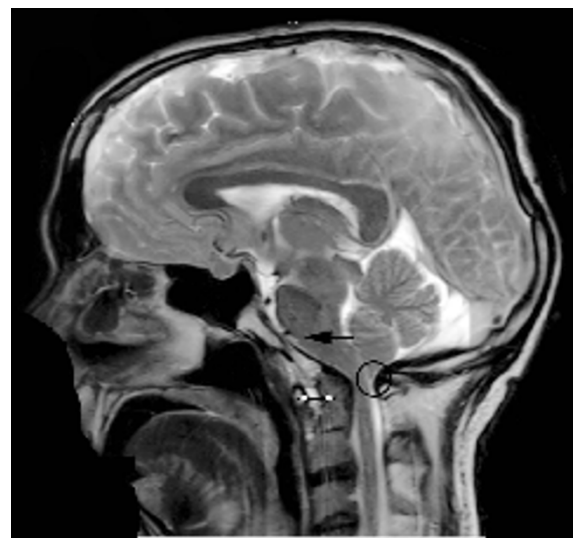

B

**Figure 1 MRI Brain.** a. Axial T1 weighted post contrast image; significant meningeal enhancement (black arrows) suggestive of pachymeningitis is shown. b. Sagittal T2 weighted image; showing characteristics of Spontaneous Intracranial Hypotension: flattening of pons (white arrow) and inferior orientation of cerebellar tonsils (encircled). Atlanto-axial subluxation (white double arrow), is also demonstrated.



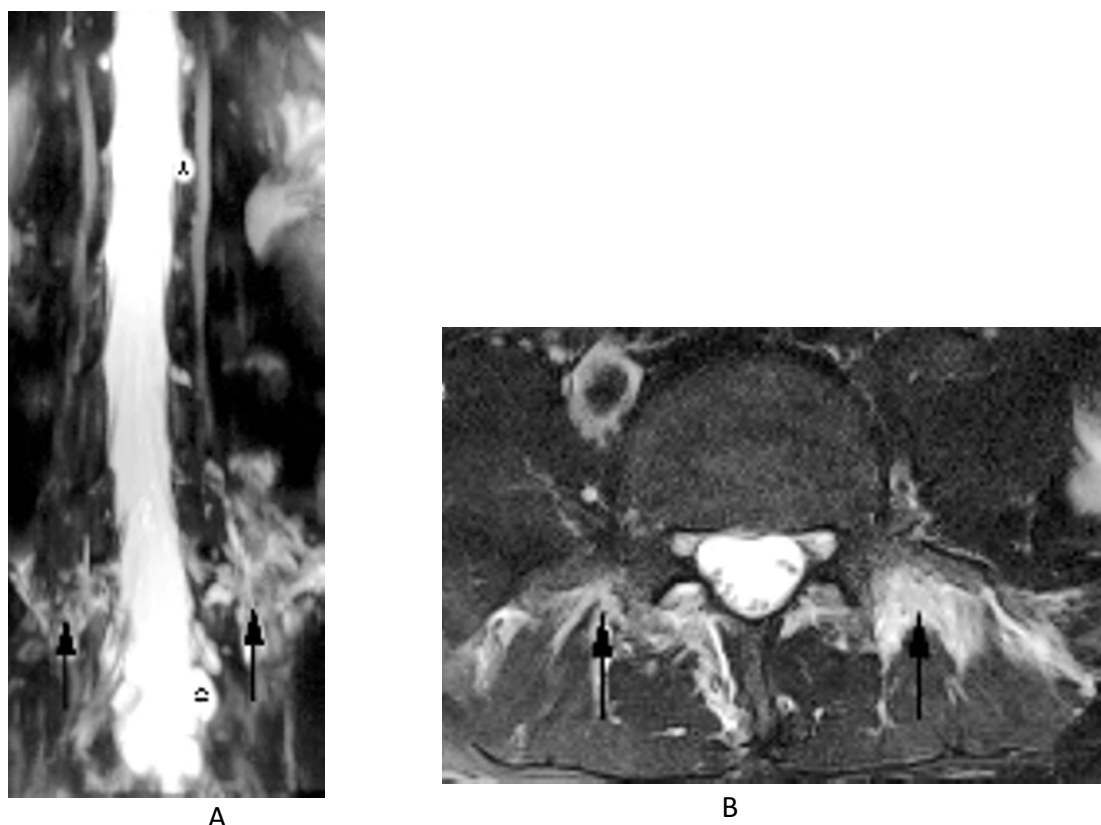

**Figure 2** a. Time of Flight MR Myelogram of Lumbosacral Spine revealing multiple dural out pouchings representing dural ectasias (black asterisks) and b MRI Lumbar spine. a. Also seen is CSF fluid in para-spinal muscles (black arrows). b. T1 weighted post contrast Image, revealing leakage of Cerebrospinal fluid into the adjacent paraspinal musculature (white arrows) from dural ectasias (not shown here).

A spectrum of treatment method exists to manage SIH. It is reported that bed rest relieves headache of ICH through reduced CSF pressure at the site of leakage allowing rapid healing of the meningeal defects [19]. Although widely accepted, this concept has been challenged by other investigators [20].

Attempts to increase CSF volume include oral and intravenous rehydration, increased salt intake and steroid therapy. Although there has been some clinical improvement in patients with these modes of therapies, conclusive studies proving efficacy are still awaited; in fact some studies have shown these measures to be of questionable use [21].

Epidural blood patches are generally considered a safe and effective option after bed rest and conservative management. It has been found that the procedure success rate is higher if it is performed at or within one interspace of the leak [22].

Surgical correction is required only when all the other measures have failed and a meningeal defect has been demonstrated. Simple ligation of the meningeal diverticula can achieve complete resolution of symptoms in 100% of patients [23].

## Conclusion

Spontaneous intracranial hypotension is now being recognized as a fairly rare entity but is more commonly seen in settings of connective tissue disorders. However, general physicians and neurologists should be aware of this condition while providing consultations to patients with postural headaches. Proper education to physicians regarding the diagnosis, evaluation and management of SIH can save patients from embarking on invasive surgical procedures.

## Abbreviations

SIH: Spontaneous intracranial hypotension; CTDs: connective tissue disorders; MRI: Magnetic Resonance Imaging; ICH: Intracranial Hypotension; CSF: Cerebrospinal Fluid.

## Competing interests

The authors declare that they have no competing interests.

## Authors' contributions

AHP conceptualized the study, collected patient data and drafted the manuscript. FAM collected patient data and drafted the manuscript. NAS and HA proofread the draft and provided expert opinion in contextualizing the data. All authors have read and approved the final manuscript.

## Acknowledgements

Written consent was obtained from the patient for publication of this study.

#### Author Details

<sup>1</sup>Department of Neurology, Aga Khan University Hospital, Stadium Road, P.O. Box 3500, Karachi, Pakistan, <sup>2</sup>Medical College, Aga Khan University Hospital, Stadium Road, P.O. Box 3500, Karachi, Pakistan and <sup>3</sup>Department of Neuroradiology, Aga Khan University Hospital, Stadium Road, P.O. Box 3500, Karachi, Pakistan

Received: 4 November 2009 Accepted: 28 June 2010  
Published: 28 June 2010

#### Pre-publication history

The pre-publication history for this paper can be accessed here:  
<http://www.biomedcentral.com/1471-2377/10/54/prepub>

doi: 10.1186/1471-2377-10-54

**Cite this article as:** Pabaney et al., Spontaneous dural tear leading to intracranial hypotension and tonsillar herniation in Marfan syndrome: a case report *BMC Neurology* 2010, **10**:54

#### References

- Schaltenbrand V: **Neuere Anschauungen zur Pathophysiologie der Liquorzirkulation.** *Zbl Neurochir* 1938, **3**:290-295.
- Rando TA, Fishman RA: **Spontaneous intracranial hypotension: report of two cases and review of the literature.** *Neurology* 1992, **42**:481-487.
- Schievink WI, Meyer FB, Atkinson JLD: **Spontaneous spinal cerebrospinal fluid leaks and intracranial hypotension.** *J Neurosurg* 1996, **84**:598-605.
- Schievink WI, Roiter V: **Epidemiology of cervical artery dissection.** In *Handbook of Cerebral Artery Dissection* Edited by: Baumgartner RW, Bogouss-lavsky J, Caso V, et al. Basel, Germany: Karger; 2005:12-15.
- Schievink WI: **Misdiagnosis of spontaneous intracranial hypotension.** *Arch Neurol* 2003, **60**:1713-1718.
- Fukutake T, Sakakibara R, Mori M, Araki M, Hattori T: **Chronic intractable headache in a patient with Marfan's syndrome.** *Headache* 1997, **37**:291-305.
- Rosser T, Finkel J, Vezina G, Majid M: **Postural headache in a child with Marfan syndrome: case report and review of the literature.** *J Child Neurol* 2005, **20**:153-155.
- Milledge JT, Ades LC, Cooper MG, Jaumees A, Onikul E: **Severe spontaneous intracranial hypotension and Marfan syndrome in an adolescent.** *J Paediatr Child Health* 2005, **41**:68-71.
- Schievink WI, Gordon OK, Tourje J: **Connective tissue disorders with spontaneous spinal cerebrospinal fluid leaks and intracranial hypotension: a prospective study.** *Neurosurgery* 2004, **54**:65-70.
- Schievink WI, Torres VE: **Spinal meningeal diverticula in autosomal dominant polycystic kidney disease.** *Lancet* 1997, **349**:1223-1224.
- Capobianco DJ, Kuczler FJ Jr: **Case report: primary intracranial hypotension.** *Milit Med* 1990, **155**:64-66.
- Lipman IJ: **Primary intracranial hypotension. The syndrome of spontaneous low cerebrospinal fluid pressure with traction headache.** *Dis Nerv Syst* 1977, **38**:212-213.
- Teng P, Papatheodorou C: **Primary cerebrospinal fluid hypotension.** *Bull LA Neurol Soc* 1968, **33**:121-128.
- García-Albea E, Cabrera F, Tejero J: **Delayed postexertional headache, intracranial hypotension and racket sports.** *J Neurol Neurosurg Psychiatry* 1992, **55**:975. Letter
- Horton JC, Fishman RA: **Neurovisual findings in the syndrome of spontaneous intracranial hypotension from dural cerebrospinal fluid leak.** *Ophthalmology* 1994, **101**:244-251.
- Atkinson JL, Weinshenker BG, Miller GM, Piepgras DG, Mokri B: **Acquired Chiari I malformation secondary to spontaneous spinal cerebrospinal fluid leakage and chronic intracranial hypotension syndrome in seven cases.** *J Neurosurg* 1998, **88**:237-242.
- Puget S, Kondageski C, Wray A, Boddaert N, Roujeau T, Di Rocco F, Zerah M, Sainte-Rose C: **Chiari-like tonsillar herniation associated with intracranial hypotension in Marfan syndrome.** *J Neurosurg* 2007, **106**(1 Suppl):48-52. Case report
- Fishman RA, Dillon WP: **Dural enhancement and cerebral displacement secondary to intracranial hypotension.** *Neurology* 1993, **43**:609-611.
- Nosik WA: **Intracranial hypotension secondary to lumbar nerve sleeve tear.** *JAMA* 1955, **157**:1110-1111.
- Teece S, Crawford I: **Bed rest after lumbar puncture.** *Emerg Med J* 2002, **19**:432-3.
- Mokri B, Piepgras DG, Miller GM: **Syndrome of orthostatic headaches and diffuse pachymeningeal gadolinium enhancement.** *Mayo Clin Proc* 1997, **72**:400-413.
- Davenport RJ, Chataway SJ, Warlow CP: **Spontaneous intracranial hypotension from a CSF leak in a patient with Marfan's syndrome.** *J Neurol Neurosurg Psychiatry* 1995, **59**:516-519.
- Lay C, Campbell K, Mokri B: **Low cerebrospinal fluid headache.** In *Headache* Edited by: Goatsby PJ, Silberstein SD. Boston: Butterworth-Heinemann; 1997:355-367.

**Submit your next manuscript to BioMed Central and take full advantage of:**

- Convenient online submission
- Thorough peer review
- No space constraints or color figure charges
- Immediate publication on acceptance
- Inclusion in PubMed, CAS, Scopus and Google Scholar
- Research which is freely available for redistribution

Submit your manuscript at  
[www.biomedcentral.com/submit](http://www.biomedcentral.com/submit)

