REVIEW

The role of MRI in axillary lymph node imaging in breast cancer patients: a systematic review

V. J. L. Kuijs • M. Moossdorff • R. J. Schipper • R. G. H. Beets-Tan • E. M. Heuts • K. B. M. I. Keymeulen • M. L. Smidt • M. B. I. Lobbes

Received: 16 December 2014/Revised: 25 February 2015/Accepted: 25 February 2015/Published online: 24 March 2015 © The Author(s) 2015. This article is published with open access at Springerlink.com

Abstract

Objectives To assess whether MRI can exclude axillary lymph node metastasis, potentially replacing sentinel lymph node biopsy (SLNB), and consequently eliminating the risk of SLNB-associated morbidity.

Methods PubMed, Cochrane, Medline and Embase databases were searched for relevant publications up to July 2014. Studies were selected based on predefined inclusion and exclusion criteria and independently assessed by two reviewers using a standardised extraction form.

Results Sixteen eligible studies were selected from 1,372 publications identified by the search. A dedicated axillary protocol [sensitivity 84.7 %, negative predictive value (NPV) 95.0 %] was superior to a standard protocol covering both the breast and axilla simultaneously (sensitivity 82.0 %, NPV 82.6 %). Dynamic, contrast-enhanced MRI had a lower median sensitivity (60.0 %) and NPV (80.0 %) compared to non-enhanced T1w/T2w sequences (88.4, 94.7 %), diffusionweighted imaging (84.2, 90.6 %) and ultrasmall superparamagnetic iron oxide (USPIO)- enhanced T2*w sequences (83.0, 95.9 %). The most promising results seem to be achievable when using non-enhanced T1w/T2w and

V. J. L. Kuijs · R. J. Schipper · R. G. H. Beets-Tan · M. B. I. Lobbes (⊠) Department of Radiology and Nuclear Medicine, Maastricht University Medical Center+, PO Box 5800, 6202 AZ Maastricht, The Netherlands e-mail: marc.lobbes@mumc.nl

V. J. L. Kuijs · M. Moossdorff · R. J. Schipper · E. M. Heuts · K. B. M. I. Keymeulen · M. L. Smidt Department of Surgery, Maastricht University Medical Center+, PO Box 5800, 6202 AZ Maastricht, The Netherlands

M. Moossdorff \cdot R. J. Schipper \cdot R. G. H. Beets-Tan \cdot M. L. Smidt \cdot M. B. I. Lobbes

GROW - School for Oncology and Developmental Biology, PO Box 616, 6200 MD Maastricht, The Netherlands

USPIO-enhanced T2*w sequences in combination with a dedicated axillary protocol (sensitivity 84.7 % and NPV 95.0 %). *Conclusions* The diagnostic performance of some MRI protocols for excluding axillary lymph node metastases approaches the NPV needed to replace SLNB. However, current observations are based on studies with heterogeneous study designs and limited populations.

Main Messages

- Some axillary MRI protocols approach the NPV of an SLNB procedure.
- Dedicated axillary MRI is more accurate than protocols also covering the breast.
- T1w/T2w protocols combined with USPIO-enhanced sequences are the most promising sequences.

Keywords Breast cancer \cdot MRI \cdot Axilla \cdot Lymph nodes \cdot Neoplasm metastases

Introduction

Some 15 years ago, sentinel lymph node biopsy (SLNB) replaced axillary lymph node dissection (ALND) for nodal staging in clinically node-negative breast cancer patients. Although less invasive compared to ALND, the SLNB is still associated with non-neglible morbidity. For example, lymph oedema is reported in 5–8 % of patients after an SLNB [1, 2]. Other common complications are pain, paresthesia, decreased arm strength and shoulder stiffness [3]. Sixty percent of newly diagnosed breast cancer patients are pathologically node negative and consequently do not benefit from SLNB. Nonetheless, these patients are at risk of its complications.

As a result, there is a continuous search for novel, noninvasive nodal staging techniques that can accurately identify lymph node-negative breast cancer patients. Hypothetically, a non-invasive technique with high sensitivity and negative predictive value (NPV) could replace SLNB, eliminating its morbidity risk. Very small metastases will be hard to detect with any imaging technique, but recent studies have shown that these small metastases, such as isolated tumour cells (i.e., N0i+, <0.2 mm) and micrometastases (i.e., N1mi, 0.2–2.0 mm), do not influence overall survival. Consequently, sensitivity for detecting very small metastases is less important [4], creating a window of opportunity for (non-invasive) imaging techniques that might be able to perform axillary staging of breast cancer patients.

In recent years, many non-invasive imaging modalities, such as ultrasound or PET-CT, have been suggested for this purpose. We opted to systematically review the current evidence of axillary staging using MRI, since it appears to have several advantages over other imaging modalities, such as the lack of ionising radiation (compared to PET/CT) or less intraand interobserver variation (common in ultrasound examinations).

The aim of this systematic review is to determine whether the diagnostic performance of MRI is sufficient to confidently exclude axillary lymph node metastasis in breast cancer patients, preventing node-negative patients from undergoing unnecessary invasive staging procedures such as SLNB.

Materials and methods

Search strategy

For this systematic review, the guidelines of Preferred Reporting Items for Systematic Reviews and Meta-Analyses (PRISMA) were followed [5]. A literature search was performed in the Cochrane Library, Embase and PubMed databases up to July 2014. Search terms used were breast or mamma combined with the terms neoplasms, malignancy, cancer, carcinoma and adenocarcinoma. Terms for intervention were magnetic resonance imaging, MRI, MR mammography, MR, and magnetic resonance. Terms for the reference test were axilla, axillary, lymph, node, nodal, stage, status, staging, lymph nodes, lymphatic metastases, sentinel lymph node biopsy, lymph node excision, axillary lymph node dissection, ALND, SLNB, sentinel lymph node, SN and sentinel node. Outcome terms were sensitivity, specificity, negative predictive value, NPV, positive predictive value, PPV and accuracy. A manual search of the reference lists of retrieved articles was performed for any additional publications.

In- and exclusion criteria

To avoid selection bias, in- and exclusion criteria were established prior to the literature search. Inclusion criteria were (1) diagnostic research, (2) newly diagnosed, histologically proven breast cancer patients, (3) at least 15 patients in the final analysis, (4) patients underwent standard breast MRI or dedicated axillary MRI prior to surgery, (5) minimum magnetic field strength of 1.5 T and (6) pathological examination was based on SLNB or ALND.

Additional exclusion criteria were (1) not addressing nodal staging; (2) studies with patients undergoing any type of neoadjuvant chemo-, immune- or endocrine therapy; (3) patients with a history of axillary surgery or treatment; (4) patients with recurrent axillary disease; (5) studies without >3 of the following diagnostic performance parameters: sensitivity, specificity, PPV, NPV or accuracy; (6) editorials, conference publications, surveys, case reports, reviews, meta-analysis, ex vivo studies and animal studies.

Study selection

Two independent reviewers searched for eligible articles and excluded duplicates. First, irrelevant articles based on the abstract and title were excluded by one reviewer and verified by the second one. Second, predefined in- and exclusion criteria were applied. Third, the full text of the remaining articles was obtained and considered by both reviewers. The study selection process did not apply any time or language restrictions. In the last phase, only two articles were additionally excluded (Spanish and Chinese).

Data extraction and quality assessment

Data from the included studies were extracted by both reviewers in consensus, using a standardised extraction form. The following data were collected: first author, year of publication, study design (retrospective or prospective), population size, mean patient age and range, magnetic field strength, breast MRI (i.e., covering the breast and axilla together) or 'dedicated' axillary MRI (i.e., specifically designed for imaging of the axilla), radiofrequency coil used, imaging sequences acquired, contrast agent used, voxel size, imaging analysis, timing of surgery, breast cancer and nodal stage at inclusion, tumour histology, pathological assessment, prevalence of nodal metastases and diagnostic performance parameters such as sensitivity, specificity, NPV, PPV and accuracy.

Both reviewers assessed the quality of the articles using the Quality Assessment of Diagnostic Accuracy Studies 2 (QUADAS-2) checklist [6]. *P*-values \leq 0.05 were considered statistically significant. As this is a systematic review, no approval from an institutional review board was required.

Results

A total of 1,372 potentially eligible studies were identified in the primary search. After a first selection 1,220 articles were excluded. Of the remaining 152 studies, duplicates between various searches were removed, leaving 98 studies. During a second selection, abstracts of the remaining 98 studies were read and in- and exclusion criteria were applied, leaving 15 studies to be reviewed. One additional study was found in the references of an included article, and after applying the in- and exclusion criteria, it was included in this review. Therefore, a total of 16 articles were selected for this systematic review [7–22]. The search and selection processes are summarised in Fig. 1.

Publication characteristics

Twelve of the 16 included studies (75 %) had a prospective study design [9–11, 13–19, 21, 22]. The included studies

contained a total of 1,591 patients (mean 99 per study, range 18–505). Patient age ranged from 43 to 62 years. Only three articles reported the exact time frame between MRI and surgery (within a mean of 6.7 days, range 1–14 days) [18, 19, 22].

Technical MRI details

In all but one study a 1.5-T MRI was used; in the remaining study both a 1.5- and a 3.0-T MRI system was used [12]. Unenhanced T1w or T2*w imaging was used in three studies [10, 14, 16], seven studies used dynamic contrast-enhanced T1w imaging sequences [7, 9, 11, 12, 17, 20, 21], six studies used diffusion-weighted imaging (DWI) [8–10, 13, 15, 19]

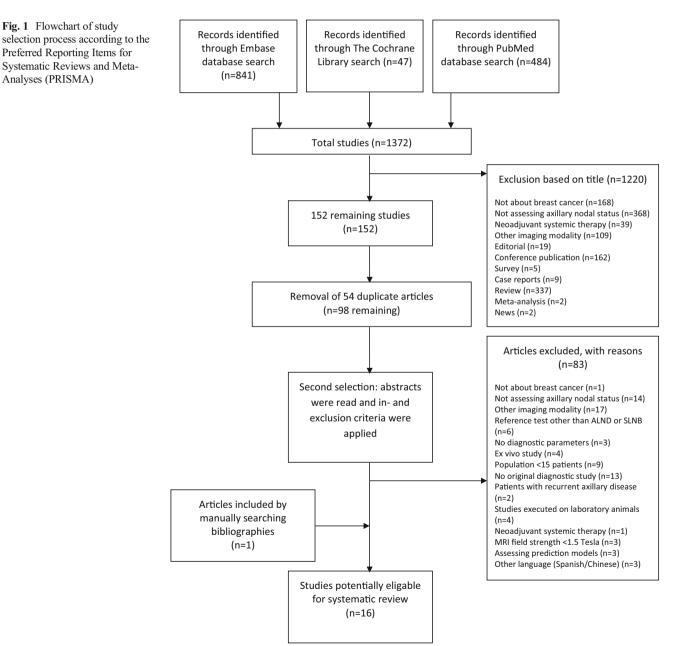

and two studies used ultrasmall superparamagnetic iron oxide (USPIO) enhanced T2*w imaging sequences [18, 22]. Only 5 studies used a protocol dedicated to the axilla [11, 14, 16, 18, 22]; the other 11 used a coil covering both the breast and axilla [7-10, 12, 13, 15, 17, 19-21]. Intravenous contrast administration was used in 12 studies; agents used were gadodiamide [11, 21], gadobenate dimeglumine [7-9, 20], gadoterate meglumine [19], gadobutrol [12] and USPIO ferumoxtran-10 [18, 22]. In two studies, the type of contrast was not reported[15, 17]. Criteria for distinguishing positive from negative nodes varied to a large extent; size, short/long axis ratio, lymph nodes >4 mm, short axis diameter >5 or >10 mm, shape, irregular margins, lobulated margins, presence of fatty hilum, cortical thickening, cortical thickness >3 mm, asymmetric cortex, unclear margins, perinodular oedema, matting, anatomical location of the lymph node, signal intensity time curves, heterogeneous uptake of USPIO, lack of USPIO uptake, T2* values, high signal intensity on DWI, early stage enhancement, apparent diffusion coefficient (ADC) values, visual inspection of DWI and ADC and detectability on DWI.

Reference test

Eight studies reported the method of their pathologic analysis of the lymph nodes [7, 9, 12, 14, 16, 18, 19, 22], which consisted of sectioning of the long or short axis or both, sectioning of parallel slices of 2–4 mm thickness, H&E staining, conventional microscopic examination, the position of the lymph nodes, examination of the residual fatty tissue to detect any small lymph nodes and immunohistochemical assay. Five studies did not further specify the used pathologic examination ("histopathological examination", "pathology was reviewed", "analysed and examined by pathologist" and "histopathologic evaluation") [10, 11, 13, 20, 21], and three studies did not report anything about the used analysis [8, 15, 17].

Pooling of the acquired data in meta-analyses was averted because of the very large heterogeneity of breast cancer stage and subtypes, as well as imaging techniques and pathological assessments used. Instead, descriptive statistics were used. Detailed information of the selected studies is presented in Tables 1 and 2.

Quality of included studies

Quality assessment of the included studies is summarised in Table 3. A significant risk of bias was observed in three included studies [9, 15, 17]. The following items scored poorly or unclear overall: the patient selection, conduct or interpretation of the index test, conduct or the interpretation of the reference standard, and flow and timing of the study.

Diagnostic performance of MRI in axillary lymph node staging: Dedicated to the axilla versus covering the breast and axilla

Of the five studies that used a dedicated axillary coil, the three studies with T1w, T2w or dynamic contrast-enhanced (DCE) imaging sequences had a median sensitivity of 88.4 % (range 79–94.6 %) and NPV of 94.7 % (range 87–95 %) [11, 14, 16]. Two studies using T2*w imaging sequences with USPIO, had a lower median sensitivity (83.0 %; range 73.0–86.4 %), but a slightly higher NPV (95.9 %; range 78.0–98.0 %) compared to the previously mentioned three studies [18, 22]. Overall, the median sensitivity of the five studies together was 84.7 % (range 73–94.6 %) with an NPV of 95.0 % (range 78.0–98.0 %).

A coil covering both the breast and axilla was used in 11 studies [7–10, 12, 13, 15, 17, 19–21], which were divided in two groups that used different imaging sequences. For the studies using T1w, T2w or DCE, median sensitivity was 60.0 % (range 33.3–97.0 %) with an NPV of 80.0 % (range 1.9–99.5 %). For the studies using DWI, median sensitivity was 84.2 % (range 53.8–97.0 %) with an NPV of 90.6 % (range 77.8–99.4 %) [7–10, 12, 13, 15, 17, 19–21]. Overall sensitivity and NPV were 82.0 % (range 33.3–97.0 %) and 82.6 % (range 1.9–95.7 %), respectively. More detailed study results for articles comparing a dedicated axillary coil versus a breast and axillary coil are summarised in Table 4.

Diagnostic performance of MRI in axillary lymph node staging: Studies using T1w/T2w, DCE, DWI and T2*w USPIO imaging sequences

Seven studies using dynamic, contrast-enhanced MR imaging reported a median sensitivity of 60.0 % (range 33.3–97.0 %) and NPV of 80.0 % (range 1.9–99.5 %) [7, 9, 11, 12, 17, 20, 21]. The remaining three imaging sequences reported a more comparable median sensitivity and NPV of 88.4 % (range 79.0–94.6 %) and 94.7 % (range 87.0–95.0 %) for nonenhanced T1w/T2w, 84.2 % (range 53.8–97.0 %) and 90.6 % (range 77.8–99.4 %) for DWI and 83.0 % (range 73.0–86.4 %) and 95.9 % (range 78.0–98.0 %) for T2*w USPIO [8–10, 13–16, 18, 19, 22]. More detailed results for different imaging sequences are summarised in Table 5.

To summarise, the most promising results seem to be achievable when using non-enhanced T1w/T2w and USPIO-enhanced T2*w sequences in combination with a dedicated axillary protocol, sensitivity 84.7 % and NPV 95.0 %.

Discussion

Recent studies have shown that every single axillary metastasis may not require surgery. For example, Giuliano et al. (2011) showed in the ACOSOG Z011 trial that the 5-year overall

Technical MRI details	etails								
Author	Year	Study design	Field strength	Dedicated vs. covering*	Coil	Imaging sequences	Contrast used	Voxel size	Image analysis
Yoshimura et al.	1999	ط	1.5 T	Dedicated	3-Inch circular SC	Tlw	None	1.3×0.6×3.0 mm3	Short and long axis ratio and morphology
Kvistad et al.	2000	٩	1.5 T	Dedicated	BC and extension to axilla	T1 w, dynamic T1 w	Gadodiamide	2.0×1.0×4.0 mm3	Normal diameter 2–3 mm, signal intensity time curves, morphology
Michel et al.	2002	<u>م</u>	1.5 T	Dedicated	Cardiac SC	T1w, T2w, T2*w	Ferumoxtran-10	T1w 0.9×0.9×3.5, T2w 0.4×0.4 ×3.5, T2*w 0.9×0.9×2.0 mm3	Size, shape, long-shirt axis ratio, USPIO uptake patterns
Harada et al.	2007	٩	1.5 T	Dedicated	Cardiac surface coil	T1w, T2*w, dynamic T2*w	Ferumoxtran-10	0.63×1.25×0.5 mm3	Pre contrast: short axis >5 or >10 mm, replacement fatty hilum, irregular margins. USPIO: heterogeneous uptake or lack of uptake
Orgue et al.	2012	Р	1.5 T	Breast and axilla	Not reported	T2w, dynamic T1w	Not reported	Not reported	Size, SI time curves
Fornasa et al.	2012	٩	1.5 T	Breast and axilla	4-Channel phased array coil	T1w, T2w, dynamic T1w, DWI (b-value 0/800)	Gadoterate meglumine	T2w 1.3×1.3×4.0; T1w 1.1×1.3 ×4.0; dynamic T1w 1.4×1.4 ×1.8; DW1 5.3 ×5.3×4.0 mm3	Lymph node area, ADC
He et al.	2012	۵.	1.5 T	Breast and axilla	8-Channel BC	T1w, dynamic T1w, T2w, DWI (b-value 0/500/800)	Gadopente-tate dimeglumine	Dynamic T1w 1.1 ×1.1×2 mm3; DWI 2.7×2.7×4 mm3; T1w not reported (only ST: 5 mm)	SI time curve, shape, margin, diameter, long'short axis ratio, node anatomical location, ADC values, high SI on DWI, early stage enhancement
Scaranelo et al.	2012	۵.	1.5 T	Breast and axilla	8-Channel BC	T1w, T2w, DWI (b-value 0/50/300/ 700/1000)	None	T1 0.7×0.9×1.2 mm3; (T2 not reported; DWI only ST: 4 mm)	Shape, presence of faity hilum, cortex irregular, lobulated margins, visual inspection of DWI and ADC
Hwang et al.	2013	м	1.5 T	Breast and axilla	4-Channel BC	Tlw, T2w, DWI (b-value 750/1000), Dynamic T1w	Gadopente-tate dimeglumine	Not reported (only ST: T1w 3.4, T2w 2.6, DWI 3.4, Dynamic T1w 2.6 mm)	Cortical thickening, irregular or round shape, loss of fatty hilum
Luo et al.	2013	٩	1.5 T	Breast and axilla	8-Channel BC	Tlw, T2w, DWI	None	Tlw 1.0×0.7×1.0, T2w 1.1×1.1×4.03, DWI 1.0×0.7 ×6.0 mm3	Lymph nodes >4 mm, ADC values

 Table 1
 Study characteristics and MRI technical details

Table 1 (continued)	nued)								
Technical MRI details	tails								
Author	Year	Study design	Field strength	Dedicated vs. covering*	Coil	Imaging sequences	Contrast used	Voxel size	Image analysis
Kamitani et al.	2013	R	1.5 T	Breast and axilla	Body coil	Tlw, dynamic Tlw, T2 DWT			
(b-Value 0/1000)	(b-Value 0/1000) Gadopente-tate dimeglumine	T1w 0.93×0.93 ×4.0 mm3; DWI 2.8×4.1 ×5.0 mm3 (T2w not	Short axis, detectability on DWI						
Basara et al.	2013	P	1.5 T	Breast and axilla	8-Channel BC	CE-T1w, T2w, DWI			
(b-Value 0/600)	Not reported	DWI: 0.2×5.0 mm3; other sequences not reported	Size, ADC						
Hieken et al.	2013	R	1.5 T	Breast and axilla	BC	Dynamic Tl w	Gadobenate dimeglumine	Not reported	Cortical thickness >3 mm, asymmetric cortex, shape, unclear margins, perinodular cedema, loss or displacement
Abe et al.	2013	4	1.5 T	Breast and axilla	BC	T2w, dynamic T1w	Gadodiamide	1.0×1.0 mm2, ST not reported	Diffuse and asymmetrical cortical thickening, loss of hilum
Li et al.	2014	Ь	3.0 T	Dedicated	12-Channel	T1w, T2w, T2*w	None	$0.8 \times 0.8 \times 3.0 \text{ mm}3$	T2* values
An et al.	2014	۲	1.5 or 3.0 T	Breast and axilla	BC out out	T2w, T1w, dynamic T1w	Gadobutrol	Both 1.5T and 3.0T; T2w ST 3 mm, dynamic unenhanced and CE T1w FOV 320×320, ST 3 mm	Loss of fatty hilum, cortex thickness of >3 mm, irregular or round shape on T2w

🖄 Springer

208

Author	LN imaging analysis	Time to surgery (days)	и	Prevalence N+	Mean age m years (range)	croot Sup in Asne-1	rustorogic type	Pathologic analysis
Yoshimura et al. Kvistad et al.	N-N V-I	"Preoperative MRI", n.o.s. "Before surgery", n.o.s	202 65	40.0 % 37.0 %	55 (30–86) 59.4 (38–79)	T1-T3 T1-T4	PT, ST, scirrhous, other IDC, ILC, MC, tubular,	Sectioned long-axis Histopathological
							adenocarcinoma	examination n.o.s.
Michel et al.	P-P and N-N	2 days (range 1–6 days)	18	61.1 %	53 (22–76)	T1-T4	NR	LN regarded as positive when tumour cells were present at light microscopy, independent from immunohisochemical staining results.
Harada et al.	N-N	Mean 1.2 days	33	19.0 %	58 (36–77)	T1-T4	PT, ST, scirrhous, medullary, MC, apocrien, SC, spindle cell	Sectioned long-axis, H&E staining, conventional microscopic examination
Orgue et al.	N-N	NR	155	25.8 %	43 (28–76)	NR	NR	NR
Fornasa et al.	One LN/ALND/ patient	14 days	43	44.2 %	58 (39–78)	NR	DC, ILC	Position of the LN and long × short axis
He et al.	Z-Z	"After MRI", n.o.s.	79	12.0 %	44 (20-67)	NR	DCIS, IDC, ILC, lymphoma	Each LN MRI removed, residual fatty tissue examined, LN sliced 4-mm sections, 3-µm-thick slices cut from each section, stained with H&E
Scaranelo et al.	d-4	"After MRI", n.o.s.	61	43.0 %	53 (33–78)	NR	NR	Embedded in paraffin blocks for histopathologic evaluation n.o.s.
Hwang et al.	д-4	"After MRI", n.o.s.	349	26.4 %	51.3 (25–79)	Only T1	IDC, ILC, MC, others	Intraoperative frozen section, H&E staining. Remaining portions SLNB; sectioning and immunohistological assay
Luo et al.	N-N	"Preoperative MRI", n.o.s.	36	57.0 %	53 (30–63)	T1-T3	DCIS, IDC, ILC, other	Analysed and examined by pathologist n.o.s.
Kamitani et al.	P-P and N-N	NR	108	23.6 %	54.9 (34–84)	Tis-T3	DCIS, IDC,ILC, MC, metanlastic	NR
Basara et al.	P-P and N-N	NR	110	24.0 %	Benign 47 (19–73); malignant 43 (29–70)	NR	IDC, ILCEPTEC, IDC +MC, IDC+pleomophic, medullary, malignant phyllodes	NR
Hieken et al.	P-P and N-N	'Preoperative MRI'', n.o.s.	505	30.1 % with N0i+, 27.3 % without N0i+	62 (24-91)	TI-T4	IDC, ILC, mixed mammary carcinoma, other	Pathology was reviewed and the presence and extent of axillary nodal disease was verified n.o.s.
Abe et al.	P-P	NR	50	32.0 %	59.9 (33–83)	T1-T3	IDC, ILC	Pathologically confirmed with SLNB or ALND n.o.s.
Li et al.	N-N	NR	35	42.0 %	NR (30–58)	T1-T2	IDC, ILC, tubular	Parallel slices 2–3 mm thickness and stained with H&E
An et al.	d-d	'Preoperative MRI'', n.o.s.	215	61.4 %	50 (26–83)	T1-T3	IDC, ILC, MC, invasive micro papillary carcinoma, metaplastic, medullary	Sections stained with H&E

 Table 2
 Patient characteristics

 Table 3
 Presentation for QUADAS-2 results

Study			of bias		Appli	cability cor	
	Patient	Index	Reference	Flow and	Patient	Index	Reference
	selection	test	standard	timing	selection	test	standard
Yoshimura <i>et al.,</i> 1999	+	?	?	+	+	+	+
Kvistad <i>et al.,</i> 2000	+	+	+	+	+	+	+
Michel <i>et al.</i> , 2002	+	+	?	+	+	+	+
Harada <i>et al.,</i> 2006	+	+	?	+	+	+	+
Orguc <i>et al.,</i> 2012	?	?	?	?	?	?	?
Fornasa <i>et al.,</i> 2012	+	?	?	+	+	+	+
He <i>et al.,</i> 2012	?	-	-	?	-	+	+
Scaranelo <i>et al.,</i> 2012	+	+	+	+	+	+	+
Hwang <i>et al.</i> , 2013	+	?	?	+	+	+	+
Luo <i>et al.,</i> 2013	?	+	?	?	+	+	+
Kamitani <i>et al.,</i> 2013	+	?	+	?	+	+	+
Basara <i>et al.,</i> 2013	?	?	-	?	-	+	?
Hieken <i>et al.,</i> 2013	+	?	+	?	+	+	+
Abe <i>et al.,</i> 2013	?	+	?	?	+	+	+
Li et al., 2014	+	+	+	+	+	+	+
An <i>et al.,</i> 2014	+	+	+	+	+	+	+

+ Low risk, - High risk, ? Unclear risk

survival of breast cancer patients with limited sentinel lymph node metastasis, treated with breast conservation and systemic therapy, did not decrease when omitting an ALND [92.5 %; 95 % confidence interval (CI), 90.0–95.1 %] compared to ALND (91.8; 95 % CI, 89.1–94.5 %) [23]. Furthermore, the impact of the true pathological lymph node status on adjuvant systemic treatment recommendations appears limited, thereby eliminating the need to detect every single (extremely small) metastasis [24]. These new insights have created a window of opportunity for many other noninvasive (imaging) modalities to be used in axillary lymph node staging.

In this study we systematically reviewed the available literature on MRI's diagnostic performance for axillary nodal staging in breast cancer patients. We aimed to determine whether MRI could sufficiently exclude axillary lymph node metastasis, thereby replacing SLNB, consequently eliminating the risk of its morbidity. For this purpose, we focused on the sensitivity and NPV, as we are mainly interested in the exclusion of axillary metastases in order to omit SLNB.

First author, year		Sensitivity (95 % CI)	Specificity (95 % CI)	NPV (95 % CI)	PPV (95 % CI)	Accuracy (95 % CI)
Dedicated to axilla						
T1w/T2w/DCE						
Yoshimura et al. 1999		79.0 %	93.0 %	87.0 %	89.0 %	88.0 %
Kvistad et al. 2000		83.0 %	90.0%	90.0 %	83.0 %	88.0 %
Li et al. 2014		94.6 %	98.5 %	95.0 %	98.2 %	Not reported
	Median	88.4%	93.0%	94.7%	89.0%	86.5%
	Range	79–94.6%	90–98.5%	87-95%	83.0-98.2%	88.0%
T2*w USPIO						
Michel et al. 2002	Disease based	82.0 %	100 %	78.0 %	100,0%	89.0 %
	Two readers lymph node based	73.0-83.0 %	96.0–97.0 %	97.0–98.0 %	71.0-74.0 %	94.0-95.0 %
Harada et al. 2006	Combined study	86.4 %	97.5 %	96.1 %	91.1 %	95.0 %
	Postcontrast alone	84.7 %	96.8 %	95.6 %	88.5 %	94.0 %
	Median	83.0%	97.0%	95.9%	89.8%	94.3%
	Range	73.0-86.4%	96.0–100%	78.0-98.0%	71.0-100%	89.0-95.0%
	Median	84.7 %	96.8 %	95.0 %	89.0 %	91.5 %
	Range	73-94.6%	90.0 - 100.0%	78.0-98.0%	71.0 - 100%	88.0-95.0%
Covering breast and axilla						
T1w/T2w/DCE						
Orgue et al. 2012		89.0 %	14.0 %	80.0 %*	21.4 %*	Not reported
He et al. 2012	Overall	33.3-86.5 %	95.2–98.2 %	1.9–16.7 %	66.7-82.6 %	Not reported
	Early stage enhancement rate**	97.0 %	73.5 %	99.5 %*	30.5 %*	Not reported
Scaranelo et al. 2012		88.4 % (76–95)	82.4 % (71–90)	94.7 %*	69.4 %*	85.0 % (77–91)
Hwang et al. 2013		47.8 %	88.7 %	82.6 %	60.2 %	77.9 %
Hieken et al. 2013	N0 with N0i+	54.2 % (46.6–61.6)	78.2 % (73.2-82.5)	75.7 % (70.7–80.1)	57.7 % (49.9–65.2)	69.7 %
	N0 without N0i+	57.2 % (49.1–64.9)	78.2 % (73.2-82.5)	78.9 % (74.0-83.2)	56.2 % (48.2–63.9)	71.3 %
Abe et al. 2013		60.0 %	79.0 %	81.0 %	59.0 %	74.0 %
An et al. 2014		67.5 %	78.0 %	79.2 %	65.9 %	74.0 %
	Median	60.0%	78.6%	80.0%	59.0%	74.0%
	Range	33.3-97.0%	14.0-98.5%	1.9–99.5%	21.4-92.6%	69.7-85.0%
DWI						
Fornasa et al. 2012	Cutoff $< 1.09 \times 10^{-3} \text{ mm}^2/\text{s}$	94.7 %	91.7 %	95.7 %	90.0 %	93.0 %
He et al. 2012	Cutoff $< 1.35 \times 10^{-3} \text{ mm}^2/\text{s}$	97.0 %	54.5 %	99.4 %*	20.4 %*	Not reported
Scaranelo et al. 2012	No cutoff value	83.9 % (73–91)	77.0 % (65–86)	90.9 %*	60.5 %	80.0 % (72–86)
Luo et al. 2013	Cutoff $< 0.89 \times 10^{-3} \text{ mm}^2/\text{s}$	82.2 %	82.4 %	77.8 %	86.1%	82.3 %
	ADC ratio***≤1.097	84.4 %	88.2 %	81.1 %	90.5 %	86.1 %

🖄 Springer

ma f fromma and t		Sensitivity (95 % CI)	Specificity (95 % CI)	NPV (95 % CI)	PPV (95 % CI)	Accuracy (95 % CI)
Kamitani et al. 2013 Cutoff <	Cutoff < 1.05×10^{-3} mm ² /s	53.8 %	86.9 %	85.9 %	56.0 %	79.1 %
Cutoff <	Cutoff <1.22 × 10^{-3} mm ² /s	75.6 %	71.1 %	90.2 %	54.3 %	Not reported
Basara et al. 2013 Cutoff <	Cutoff <1.49×10 ⁻³ mm ² /s	95.6 %	30.3 %	95.6 %	30.3 %	Not reported
Median	~	84.2%	79.7%	90.6%	58.3%	82.3%
Range		53.8-97.0%	30.3-91.7%	77.8-99.4%	20.4 - 90.5%	79.1-93.0%
Median	2	82.0 %	78.2 %	82.6 %	59.0 %	79.1 %
Range		33.3-97.0%	14.0-98.5%	1.9–95.7%	30.3-92.6%	69.7 - 93.0%

212

Therefore, the NPV should at least be non-inferior to the NPV of SLNB. A recent meta-analysis showed a false-negative rate of 8.61 % (95 % CI: 8.05-9.2 %) of the SLNB [25]. The calculated NPV of the SLNB in a patient group with a prevalence of 40 % of axillary metastasis equals 94.5 %. In our current observation, the most promising results seem to be achievable when using non-enhanced T1w/T2w and USPIO-enhanced T2*w sequences in combination with a dedicated axillary protocol. These protocols turned out to have a sensitivity and NPV of respectively 84.7 and 95.0 %. These results are promising, as the NPV approaches the NPV of SLNB. However, some restraint in the clinical implementation of axillary MRI should be considered because of the study limitations, such as: the heterogeneous study design, overall limited study populations, inclusion of only single-centre studies and lack of 95 % confidence intervals mentioned in studies. To implement axillary MRI in the clinical setting, these promising results should be confirmed in large, multicentre studies and various readers of the examinations. In addition, a protocol that includes nonenhanced T1w/T2w and USPIO-enhanced T2*w sequences in combination with a dedicated axillary protocol need to be considered as they seem to give the most promising results.

In our observations, a dedicated axillary protocol (for example using a surface radiofrequency coil placed on the axilla) was superior to a more standard protocol covering both the breast and axilla in the same field of view. This is only logical, as the use of surface coils and the reduced distance from the axillary to the coil improves signal-to-noise ratios, enabling the use of higher spatial resolutions. More interestingly, DWI has, despite the use of a protocol covering the breast and axilla together, an almost equal sensitivity (84.2 %), but a lower NPV (90.6 %) when compared with studies using a dedicated protocol (84.7 and 95.0 %). Unfortunately, there are no studies that investigated the use of DWI sequences in a dedicated axillary protocol.

However, the clinical implementation of DWI and USPIOenhanced T2*-weighted imaging might be challenging. Disadvantages of the DWI are high sensitivity to motion artefacts, limited spatial resolution and more pronounced artefacts at higher field strengths. The ADC values used in diffusionweighted imaging are dependent on scanner and *b*-values. The clinical implementation of USPIO-enhanced imaging is hampered by the necessity of administrating the contrast 24– 36 h prior to MRI imaging. Moreover, UPSIO can cause side effects in up to 18 % of the examinations such as rash, pruritus, abdominal and/or lumbar pain, chest pain and an orthostatic reaction[18]. An additional disadvantage of USPIO is that it is not universally available and using USPIO for MR lymphography is 'off-label'. These disadvantages need to be overcome, especially since the NPV approaches the NPV of the SLNB.

Given the evidence from the Z0011 trial, there may be relatively less utility for MRI evaluation of lymph nodal status because a selected number of patients would not necessarily

First author, year	Prevalence N+%		Sensitivity (95 % CI)	Specificity (95 % CI)	NPV (95 % CI)	PPV (95 % CI)	Accuracy (95 % CI)
Imaging sequences T1w/T2w	M						
Yoshimura et al. 1999	40.0%	Tlw	79.0 %	93.0 %	87.0 %	89.0 %	88.0 %
Scaranelo et al. 2012	43.0%	Tlw	88.4 % (76–95)	82.4 % (71–90)	94.7 %*	69.4 %*	85.0 % (77–91)
Li et al. 2014	42.0%	$T2^*w$	94.6 %	98.5 %	95.0 %	98.2 %	Not reported
		Median	88.4%	93.0%	94.7%	89.0%	86.5%
		Range	79.0-94.6%	82.4–98.5%	87.0-95.0%	69.4–98.2%	85.0-88.0%
Imaging sequences DCE							
Kvistad et al. 2000	37.0%		83.0 %	90.0%	90.0 %	83.0 %	88.0 %
Orgue et al. 2012	25.8%		89.0 %	14.0 %	80.0 %*	21.4 %*	Not reported
He et al. 2012	12.0%	Overall	33.3-86.5 %	95.2–98.2 %	1.9–16.7 %	66.7-82.6 %	Not reported
		Early stage enhancement rate**	97.0 %	73.5 %	99.5 %*	30.5 %*	Not reported
Hwang et al. 2013	26.4%		47.8 %	88.7 %	82.6 %	60.2 %	77.9 %
Hieken et al. 2013	30.1%	N0 with N0i+	54.2 % (46.6–61.6)	78.2 % (73.2-82.5)	75.7 % (70.7–80.1)	57.7 % (49.9–65.2)	69.7 %
	27.3%	N0 without N0i+	57.2 % (49.1–64.9)	78.2 % (73.2-82.5)	78.9 % (74.0-83.2)	56.2 % (48.2–63.9)	71.3 %
Abe et al. 2013	32.0%	T1w DCE	60.0 %	79.0 %	81.0 %	59.0 %	74.0 %
An et al. 2014	61.4%		67.5 %	78.0 %	79.2 %	65.9 %	74.0 %
		Median	60.0%	78.2%	80.0%	59.0%	74.0%
		Range	33.3 - 97.0%	14.0-98.2%	1.9-99.5%	21.4-83.0%	69.7-88.0%
Imaging sequences DWI							
Fomasa et al. 2012	44.2%	Cutoff $< 1.09 \times 10^{-3} \text{ mm}^2/\text{s}$	94.7 %	91.7 %	95.7 %	90.0 %	93.0 %
He et al. 2012	12.0%	Cutoff $< 1.35 \times 10^{-3} \text{ mm}^2/\text{s}$	97.0 %	54.5 %	99.4 %*	20.4 %*	Not reported
Scaranelo et al. 2012	43.0%	No cutoff value	83.9 % (73–91)	77.0 % (65–86)	*% 6.06	60.5 %*	80.0 % (72–86)
Luo et al. 2013	57.0%	Cutoff $< 0.89 \times 10^{-3} \text{ mm}^2/\text{s}$	82.2 %	82.4 %	77.8 %	86.1 %	82.3 %
		ADC ratio*** ≤ 1.097	84.4 %	88.2 %	81.1 %	90.5 %	86.1 %
Kamitani et al. 2013	23.6%	Cutoff $< 1.05 \times 10^{-3} \text{ mm}^2/\text{s}$	53.8 %	86.9 %	85.9 %	56.0 %	79.1 %
		Cutoff $< 1.22 \times 10^{-3} \text{ mm}^2/\text{s}$	75.6 %	71.1 %	90.2 %	54.3 %	Not reported
Basara et al. 2013	24.0 %	Cutoff $< 1.49 \times 10^{-3} \text{ mm}^2/\text{s}$	95.6 %	30.3 %	95.6 %	30.3 %	Not reported
		Median	84.2%	79.7%	90.6%	58.3%	82.3%
		Range	53.8 - 97.0%	30.3–91.7%	77.8 - 99.4%	20.4 - 90.5%	79.1-93.0%
Imaging sequences T2*w USPIO	ISPIO						
Michel et al. 2002	61.1%	Disease based	82.0 %	100 %	78.0 %	100.0 %	89.0 %
		Two readers lymph node based	73.0-83.0 %	96.0–97.0 %	97.0-98.0 %	71.0-74.0 %	94.0-95.0 %
Harada et al. 2006	19.0%	Combined study	86.4 %	97.5 %	96.1 %	91.1 %	95.0 %
		Postcontrast	84.7 %	96.8 %	95.6 %	88.5 %	94.0 %
		Median	83.0%	97.0%	95.9%	89.8%	94.3%
		Range	73.0-86.4%	<u>96.0–100%</u>	78.0 - 98.0%	71.0-100%	89.0-95.0%

*Calculated parameters

***ADC ratio = ratio of lymph node ADC value to the primary tumour ADC value **Diagnostic parameter with a combination of the highest sensitivity and NPV

be managed with ALND. The main gain however is that regional treatment with MRI is based on the true absence or presence of lymph node metastases compared to traditional physical examination and/or ultrasound. Axillary ultrasound was never tested for node-to-node evaluation and is not able to predict 'true' nodal status accurately. In combination with the Z0011 results (in which 27 % of nodal metastases remained) created reluctance among many clinicians to implement these results.

Axillary MRI evaluation with a high NPV could induce omission of the SLNB in case of negative findings, which constitute about 65 % of all breast cancer patients. Axillary MRI with high PPV could result in an SLNB in case of limited nodal metastases. Axillary MRI evaluation with high PPV could further induce two pathways when extended nodal disease is observed: axillary lymph node dissection or neoadjuvant systemic therapy and re-evaluation using MRI after completion of all chemotherapy cycles. All this would result in policy based on the true nodal burden instead of estimating it to the best of our ability using ultrasound and the clinician's opinion regarding the Z0011 trial results.

A subgroup of patients (clinical stage T1-2 and N0 undergoing breast conservative therapy and whole-breast radiation) would not necessarily be managed with ALND: hence the utility of preoperative axillary MRI will depend on whether or not the surgeon has adopted omission of ALND in patients with minimal sentinel node disease. In order to define the importance of MRI evaluation of axillary lymph nodes as a replacement for SLNB, differentiation between minimal and more advanced nodal disease (high nodal disease burden being defined as >3 metastatic nodes in the majority of studies) must be clear. None of the selected papers compared pN status with the number of positive lymph nodes at MRI. Only He et al. mentioned a different diagnostic accuracy for nodes from level I and level III. Future studies should strongly consider the use of node-by-node analyses of the axillary lymph nodes to test whether axillary MRI can replace SLNB.

Previously, other non-invasive techniques that were considered to exclude axillary metastases were axillary physical examination (PE), axillary ultrasound (AUS) and positron emission tomography–computed tomography (PET/CT). However, these methods lack sensitivity and NPV. Sensitivity is 25–35.5 % for PE, 43.5–72.3 % for AUS and 56–62.7 % for PET/CT [12, 26]. The NPV is 81.7 % for PE, 81.6–83.3 % for AUS and 79.1 % for PET/CT [11, 12, 27–29]. Concluding, the diagnostic performance of these techniques is insufficient to exclude lymph node metastases and omit SLNB. At this point, MRI seems to be the most promising non-invasive nodal staging technique with a highest median sensitivity of 84.7 % and NPV of 95.0 %.

Based on the QUADAS-2 tool, there was an overall good quality of studies. Three studies were assessed as studies with a low methodical quality and a high risk of bias. In the study of Orgue et al. (2012), introduction of bias was unclear in all domains: the patient selection, index test, reference test, flow and timing [17]. A high risk of bias of the reference test was observed in the studies of He et al. (2012) and Basara et al. (2013). In the study of He et al. (2012), a physician who was in charge of labelling the lymph node samples took part in every MRI examination and in the surgery of every enrolled patient [9]. Basara et al. (2013) used histopathological examination as a reference test for malignant lymph nodes and clinical examination with imaging findings as reference for benign lymph nodes. Furthermore, Basara et al. (2013) and He et al. (2012) both included patients with various indications for a conventional breast MRI, not just patients with breast cancer. This increased our concerns about whether or not this study population is applicable to our research population.

Along with the more limited methodological quality of the three studies mentioned above, we noticed a great variety in the outcome of these studies compared to other (methodologically stronger) articles. Even when these three studies were excluded, the final conclusions of our review did not change.

Study limitations

First, the included studies were very heterogeneous in their study designs. They used different imaging sequences (T1w, T2w, DCE, DWI and T2*w), different radiofrequency coils and different contrast agents (gadolinium-based and USPIO). This stopped us from pooling data and resulted in a more descriptive analysis of the results.

Second, publication and selection bias is a study limitation in every systematic review. The tendency to not publish studies with negative results might lead to an overestimation of our results. By using the PRISMA approach in combination with an extensive search, selection and inclusion, we think that the influence of publication and selection bias is limited.

Conclusion and outlook

In summary, the diagnostic performance of MRI for assessing axillary nodal staging in breast cancer patients is promising, as the NPV approaches the NPV of the SLNB.

However, current observations are based on (single-centre) studies with heterogeneous study designs and limited populations. Thus, these finding should be interpreted with these limitations in mind.

Based on the current findings, most desirable protocol would be a dedicated axillary coil in combination with T1-weighted, T2-weighted and T2*-weighted USPIO. Additionally, DWI combined with a dedicated coil might create the opportunity to achieve even higher diagnostic values compared to the use of a protocol covering the breast and axilla. However, there are no studies that used one of these specific protocols. Future studies should consider the use of these protocols to see whether the diagnostic performance can be increased by this approach. In order to further investigate the clinical use of axillary MRI for staging of breast cancer patients, these studies should be performed in a multicentre study comprising a large number of patients, evaluated by multiple radiologists.

Open Access This article is distributed under the terms of the Creative Commons Attribution License which permits any use, distribution, and reproduction in any medium, provided the original author(s) and the source are credited.

References

- DiSipio T, Rye S, Newman B, Hayes S (2013) Incidence of unilateral arm lymphoedema after breast cancer: a systematic review and metaanalysis. Lancet Oncol 14:500–515
- Ashikaga T, Krag DN, Land SR, Julian TB, Anderson SJ, Brown AM et al (2010) Morbidity results from the NSABP B-32 trial comparing sentinel lymph node dissection versus axillary dissection. J Surg Oncol 102:111–118
- Liu CQ, Guo Y, Shi JY, Sheng Y (2009) Late morbidity associated with a tumour-negative sentinel lymph node biopsy in primary breast cancer patients: a systematic review. Eur J Cancer 45:1560–1568
- 4. Maaskant-Braat AJ, Van de Poll-Franse LV, Voogd AC, Coebergh JW, Roumen RM, Nolthenius-Puylaert MC et al (2011) Sentinel node micrometastases in breast cancer do not affect prognosis: a population-based study. Breast Cancer Res Treat 127:195–203
- Moher D, Liberati A, Altman DG, PRISMA Group (2009) Preferred reporting items for systematic reviews and meta-analyses: the PRIS MA Statement. Open Med 3:e123–130
- Whiting PF, Rutjes AW, Westwood ME, Mallett S, Deeks JJ, Reitsma JB et al (2011) QUADAS-2: a revised tool for the quality assessment of diagnostic accuracy studies. Ann Intern Med 155:529–536
- Hwang SO, Lee SW, Kim HJ, Kim WW, Park HY, Jung JH (2013) The comparative study of ultrasonography, contrast-enhanced MRI, and (18)F-FDG PET/CT for detecting axillary lymph node metastasis in T1 breast cancer. J Breast Cancer 16:315–321
- Kamitani T, Hatakenaka M, Yabuuchi H, Matsuo Y, Fujita N, Jinnouchi M et al (2013) Detection of axillary node metastasis using diffusion-weighted MRI in breast cancer. Clin Imaging 37:56–61
- He N, Xie C, Wei W, Pan C, Wang W, Lv N et al (2012) A new, preoperative, MRI-based scoring system for diagnosing malignant axillary lymph nodes in women evaluated for breast cancer. Eur J Radiol 81:2602–2612
- Scaranelo AM, Eiada R, Jacks LM, Kulkarni SR, Crystal P (2012) Accuracy of unenhanced MR imaging in the detection of axillary lymph node metastasis: study of reproducibility and reliability. Radiology 262:425–434
- Kvistad KA, Rydland J, Smethurst HB, Lundgren S, Fjosne HE, Haraldseth O (2000) Axillary lymph node metastases in breast cancer: preoperative detection with dynamic contrast-enhanced MRI. Eur Radiol 10:1464–1471
- An YS, Lee DH, Yoon JK, Lee SJ, Kim TH, Kang DK et al (2013) Diagnostic performance of 18F-FDG PET/CT, ultrasonography and MRI. Detection of axillary lymph node metastasis in breast cancer patients. Nuklearmedizin 53:89–94
- Luo N, Su D, Jin G, Liu L, Zhu X, Xie D et al (2013) Apparent diffusion coefficient ratio between axillary lymph node with primary tumor to detect nodal metastasis in breast cancer patients. J Magn Reson Imaging 38:824–828

- Yoshimura G, Sakurai T, Oura S, Suzuma T, Tamaki T, Umemura T et al (1999) Evaluation of axillary lymph node status in breast cancer with MRI. Breast Cancer 6:249–258
- Basara I, Orgue S, Coskun T (2013) The role of diffusion weighted imaging in the assessment of axillary lymph nodes. J Breast Health 9: 76–81
- 16. Li C, Meng S, Yang X, Wang J, Hu J (2014) The value of T2* in differentiating metastatic from benign axillary lymph nodes in patients with breast cancer–a preliminary in vivo study. PLoS One 9: e84038
- Orgue S, Basara I, Pekindil G, Coskun T (2012) Contribution of kinetic characteristics of axillary lymph nodes to the diagnosis in breast magnetic resonance imaging. Balkan Med J 29:285–289
- Michel SC, Keller TM, Fröhlich JM, Fink D, Caduff R, Seifert B et al (2002) Preoperative breast cancer staging: MR imaging of the axilla with ultrasmall superparamagnetic iron oxide enhancement. Radiology 225:527–536
- Fornasa F, Nesoti MV, Bovo C, Bonavina MG (2012) Diffusionweighted magnetic resonance imaging in the characterization of axillary lymph nodes in patients with breast cancer. J Magn Reson Imaging 36:858–864
- 20. Hieken TJ, Trull BC, Boughley JC, Jones KN, Reynolds CA, Shah SS et al (2013) Preoperative axillary imaging with percutaneous lymph node biopsy is valuable in the contemporary management of patients with breast cancer. Surgery 154:831–838
- Abe H, Schacht D, Kulkami K, Shimauchi A, Yamaguchi K, Sennett CA et al (2013) Accuracy of axillary lymph node staging in breast cancer patients: an observer-performance study comparison of MRI and ultrasound. Acad Radiol 20:1399–1404
- 22. Harada T, Tanigawa N, Matsuki M, Nohara T, Narabayashi I (2007) Evaluation of lymph node metastases of breast cancer using ultrasmall superparamagnetic iron oxide-enhanced magnetic resonance imaging. Eur J Radiol 63:401–407
- 23. Giuliano AE, Hunt KK, Ballman KV, Beitsch PD, Whitworth PW, Blumencranz PW et al (2011) Axillary dissection vs no axillary dissection in women with invasive breast cancer and sentinel node metastasis: a randomized clinical trial. JAMA 305:569–575
- 24. Van Roozendaal LM, Schipper RJ, Van de Vijver KK, Haekens CM, Lobbes MB, Tjan-Heijnen VC et al (2014) The impact of the pathological lymph node status on adjuvant systemic treatment recommendations in clinically node negative breast cancer patients. Breast Cancer Res Treat 143:469–476
- Pesek S, Ashikaga T, Krag LE, Krag D (2012) The false-negative rate of sentinel node biopsy in patients with breast cancer: a meta-analysis. World J Surg 36:2239–2251
- 26. Cooper KL, Meng Y, Harnan S, Ward SE, Fitzgerald P, Papaioannou D et al (2011) Positron emission tomography (PET) and magnetic resonance imaging (MRI) for the assessment of axillary lymph node metastases in early breast cancer: systematic review and economic evaluation. Health Technol Assess 15:iii–iv, 1–134
- Valente SA, Levine GM, Silverstein MJ, Rayhanabad JA, Weng-Grumley JG, Ji L et al (2012) Accuracy of predicting axillary lymph node positivity by physical examination, mammography, ultrasonography, and magnetic resonance imaging. Ann Surg Oncol 19:1825–1830
- Schipper RJ, Van Roozendaal LM, De Vries B, Pijnappel RM, Beets-Tan RG, Lobbes MB et al (2013) Axillary ultrasound for preoperative nodal staging in breast cancer patients: is it of added value? Breast 22: 1108–1113
- Houssami N, Ciatto S, Macaskill P, Lord SJ, Warren RM, Dixon JM et al (2008) Accuracy and surgical impact of magnetic resonance imaging in breast cancer staging: systematic review and metaanalysis in detection of multifocal and multicentric cancer. J Clin Oncol 26:3248–3258