

A Novel De Novo Mutation of the *TITF1/NKX2-1* Gene Causing Ataxia, Benign Hereditary Chorea, Hypothyroidism and a Pituitary Mass in a UK Family and Review of the Literature

Liana Veneziano · Michael H. Parkinson · Elide Mantuano · Marina Frontali · Kailash P. Bhatia · Paola Giunti

Published online: 15 June 2014

© The Author(s) 2014. This article is published with open access at Springerlink.com

Abstract Benign hereditary chorea (BHC) is a rare autosomal dominant condition characterized by early onset, non-progressive chorea, usually caused by mutations in the thyroid transcription factor-1 gene (*TITF1*). We describe a novel mutation arising de novo in a proband presenting in infancy with delayed walking and ataxia. She later developed chorea, then hypothyroidism and a large cystic pituitary mass. Her daughter presented in infancy with delayed walking and ataxia and went on to develop non-progressive chorea and a hormonally inactive cystic pituitary mass. Mutational analysis of the whole coding region of the *TITF1* gene was undertaken and compared with a population study of 160 control subjects. This showed that both affected subjects have a heterozygous A > T substitution at nucleotide 727 of the *TITF1* gene changing lysine to a stop codon at residue 211. Genetic analysis of parents and siblings of the proband confirmed that the mutation arose de novo in the proband. The mutated lysine is an evolutionarily highly conserved amino acid in the protein homeodomain (HD) where most point mutations associated with BHC are located. The range of mutations in BHC is reviewed with particular emphasis on pituitary abnormalities. Cystic pituitary masses and

abnormalities of the *sella turcica* are reported in just 6.4 % of published cases. This is a new nonsense mutation associated with ataxia, benign chorea and pituitary abnormalities which further extends the phenotype of this condition. Mutational screening of *TITF1* is important in cases of sporadic or dominant juvenile-onset ataxia, with mild chorea where no other cause is found, particularly if pituitary abnormalities are seen on imaging.

Keywords Benign hereditary chorea · Ataxia · Hypothyroidism · Pituitary gland · Thyroid transcription factor 1

Abbreviations

BHC	Benign hereditary chorea
C-AD	C-terminal activation domain
CT	Computerized tomography
HD	Homeodomain
MR	Magnetic resonance
N-AD	N-terminal activation domain
NKX2-1	NK2 homeobox 1 gene
NLS	Nuclear localization signal
PCR	Polymerase chain reaction
RET	Receptor tyrosine kinase gene
SARA	Scale for the assessment and rating of ataxia
SSCP	Single-strand conformation polymorphism
T/EBP	Thyroid-specific enhancer-binding protein
TITF1	Thyroid transcription factor-1 gene
TTF-1	Thyroid-specific transcription factor-1

L. Veneziano · E. Mantuano · M. Frontali
Institute of Translational Pharmacology, National Research Council,
Via Fosso del Cavaliere 100, 00133 Rome, Italy

M. H. Parkinson · P. Giunti (✉)
Department of Molecular Neuroscience, UCL Institute of Neurology,
Room 712, Queen Square, London WC1N 3BG, UK
e-mail: p.giunti@ucl.ac.uk

M. H. Parkinson · K. P. Bhatia · P. Giunti
National Hospital for Neurology and Neurosurgery, Queen Square,
London WC1N 3BG, UK

K. P. Bhatia
Sobell Department of Motor Neuroscience & Movement Disorders,
UCL Institute of Neurology, Queen Square, London WC1N 3BG,
UK

Background

Benign hereditary chorea (BHC) (OMIM 118700) is a rare autosomal dominant movement disorder characterized by a non-progressive form of chorea with a prevalence of around two in 10,000,000 [1] and penetrance estimated to be 100 % in

men and 75 % in women [2]. Affected individuals may also have pulmonary disease and/or congenital hypothyroidism [3]. For this reason, BHC is described as part of the ‘brain-lung-thyroid syndrome’. Age at onset is usually before the age of 5 years, although this can vary from early infancy to late childhood and adolescence [4, 5]. Delayed motor milestones, specifically late walking, clumsiness and frequent falls, characterize affected children [6]. Speech and intellect are normally unaffected or minimally affected, distinguishing BHC from Huntington’s disease. Progression during adulthood is rare, and there may even be improvement in symptoms. Life expectancy is normal [7]. A general therapeutic treatment is not available, although levodopa administration is sometimes effective particularly for gait difficulties [8]. Other successful treatments have included methylphenidate and corticosteroids [9, 10].

The condition shows considerable intra- and inter-familial phenotypic variability. Additional atypical features include dysarthria and gait disturbances [11], mental impairment [12] or axial dystonia and progression in adulthood [13]. Due to the overlapping symptoms and age at onset, differential diagnosis between BHC and myoclonus-dystonia syndrome is particularly difficult [1, 14, 15]. Both conditions share similar age at onset, dominant inheritance with variable penetrance, minimal progression and the possibility of additional dystonia with no other neurological abnormalities [16].

Breedveld and colleagues [5] first identified a de novo deletion on chromosome 14q13, spanning the *TITF1* gene, which segregated with the disease in a small BHC family. Seventy-seven mutations of the *TITF1* gene have subsequently been identified in BHC patients, including large and small deletions, missense and nonsense mutations. *TITF1* alias *NKX2-1* encodes thyroid-specific transcription factor-1 (TTF-1), a thyroid-specific enhancer-binding protein (T/EBP). The protein was originally identified because it binds to the thyroglobulin promoter and regulates the expression of thyroid-specific genes involved in the production of thyroglobulin, thyroid peroxidase and the thyrotropin receptor. It has also been shown to regulate the expression of genes involved in the secretion of surfactant proteins and Clara cell secretory protein in the lungs [17] and in organogenesis in the thyroid, lung and brain, particularly the ventral forebrain, posterior pituitary and hypothalamus [18–21]. *TITF1* accounts for about 50 % of the mutations associated with BHC suggesting a genetic heterogeneity for this disease [5]. A second BHC locus has been identified in two Japanese families with adult-onset disease which maps to chromosome 8q22.2-q22.3 [22].

Methods

Patients

This research was approved by the London (Queen Square) NHS Research Ethics Committee (reference 04/N034) at the

National Hospital for Neurology and Neurosurgery, London, UK. The patients were identified through the Ataxia Centre of the National Hospital for Neurology and Neurosurgery. Affected family members provided fully informed signed consent. Patients underwent clinical neurological examination including the scale for the assessment and rating of ataxia (SARA) as well as MR imaging.

Mutational Analysis

Genomic DNA was amplified by PCR using primer pairs as described by Breedveld and colleagues [5]. The DNA fragments obtained were sequenced by Eurofins MWG Operon Sequencing Service. Paternity was confirmed by using DNA polymorphisms.

Population Study

A sample of 160 control subjects was screened for the mutation found in our patient through single-strand conformation polymorphism (SSCP) analysis. A 516-bps DNA fragment was amplified by polymerase chain reaction (PCR) with the following primer pair: TITF-3AFN/TITF-3AR [23]. The PCR product was digested with restriction endonuclease BanI. The three fragments obtained (87, 139 and 290 bps) were analysed by SSCP on a GenePhor Electrophoresis Unit (Pharmacia Biotech), using non-denaturing precast acrylamide gels (GeneGelExcel 12.5, Pharmacia Biotech).

Results

Proband History

The proband is a 49-year old lady born via spontaneous vaginal delivery after a normal pregnancy. Her mother described her as a ‘floppy’ baby. She began to walk late and with difficulty, holding on to furniture while walking. There were no abnormalities in speech development, but she was diagnosed with cerebellar ataxia at age 2 years. She received intensive physiotherapy and attended a school for disabled children until 16 years old and then completed further education. She has been working and living independently since 18 years of age.

She experienced lifelong balance problems. At around 16 years of age, the balance worsened because of sudden jerky or choreic movements and was started on benzotropine at age 17. This improved her symptoms, but she stopped taking this drug at the beginning of her first pregnancy and did not restart it. There have never been any problems relating to swallowing, double vision, bowel or bladder function. She remained well until 40 years of age when she was investigated

for weight gain. Hypothyroidism was diagnosed and treated successfully with levothyroxine. The remainder of the pituitary hormonal profile was normal. Respiratory function tests were also normal. Other than this, she was stable between 17 and 40 years of age. Since age 40, she has experienced more jerky involuntary movements and also falls.

On examination, her gait was mildly ataxic, but she was able to walk in tandem and hop on one foot. She had clear choreic jerks and dystonic movements of her head and shoulders and dystonic posturing of the hands while walking. Romberg's test was negative. Extraocular movements were full, but she had ocular apraxia with difficulty initiating saccades, broken pursuit movements, hypometric saccades and gaze impersistence. The cranial nerve examination was otherwise normal. Mild dysarthria was present. Upper and lower limb tone and power were normal, but there was some dysdiadochokinesia due to intrusion of involuntary movements. There were choreic movements in both feet. The tendon reflexes were present and symmetrical, with flexor plantar reactions and normal sensation throughout. The scale for the assessment and rating of ataxia (SARA) showed gait 2, stance 1, sitting 1, speech 1, finger chase 1–1, nose-finger test 1–1, fast alternating hand movements 1–0, heel-shin slide 1–1.

MR imaging at age 45 showed a cystic structure within an expanded pituitary fossa, abutting but not compromising the anterior visual pathways (see Fig. 1). This was felt to represent an old macroadenoma which had undergone degeneration. The remainder of the brain and brainstem, including the posterior fossa structures, was normal. Subsequent computerized tomography (CT) scan showed a well-defined, rounded, homogeneous lesion of fluid attenuation with erosion and thinning of the sellar walls but without internal calcification, in keeping with a slowly growing cystic lesion.

Family History

The proband's daughter is aged 26 and was born via a normal pregnancy and spontaneous vaginal delivery. When she was 3–4 months old, her grandmother noticed she was floppy. She started crawling at 8 months, had problems standing up until well over a year old and did not walk independently until she was 2 years old, due to ataxia. She received intensive physiotherapy that helped her walk more steadily but always had problems maintaining balance on standing. She has had recurrent abnormal jerky movements of all four limbs since childhood, after improvement of her ataxia, which subsequently improved in adulthood. There are no speech problems, but swallowing can be 'slow', as she described. She has had recurrent chest infections over many years. There is no formal respiratory diagnosis.

On examination, she had normal gait and tandem walk and was able to hop on one foot. Romberg's test was negative

although there were some choreic movements of the head and legs on standing. There were choreic movements in the upper limbs but no impersistence of the tongue or 'milking sign' (alternating contraction and relaxation of the hand). There was no dysarthria. Extraocular movements and speech were unremarkable. Tone, power and coordination were normal. Deep tendon reflexes were present and symmetrical with flexor plantar reflexes and normal sensation. SARA score was 0/40.

MR imaging showed a mildly expanded pituitary fossa with a cyst lying in the posterior aspect of the fossa displacing the infundibulum and adenohypophysis anteriorly (see Fig. 1). The intracranial appearances were otherwise normal with no cerebellar, cerebral or basal ganglia volume loss or abnormal signal change. The only abnormalities on the biochemical pituitary profile were slightly low prolactin level and slightly raised thyroid-stimulating hormone (with normal free T4 level).

There is no family history of similar disorders (see Fig. 2). One of the proband's brothers has clinically confirmed relapsing remitting multiple sclerosis which responds to steroids. He had normal development and no choreic movements. There are four other siblings and seven nieces and nephews, all of whom are unaffected. A paternal aunt had Alzheimer's disease. The proband's father had colon cancer. Her mother and siblings were otherwise unaffected. The proband's mother and one sister were both examined and found to be neurologically normal.

Genetic Analysis

Sequencing of exons 1, 2 and 3 of the *TITF1* gene of the proband's DNA revealed a heterozygous A > T variation at nucleotide 727 [GenBank: NM_001079668.2], resulting in a substitution of a lysine residue at codon 211 for a stop codon [K211X, GenePept: NP_001073136.1]. The mutated lysine is an evolutionarily highly conserved amino acid in the protein HD where most of the point mutations associated with BHC are located. The same mutation was identified in her daughter, but not found in her parents, brothers and sisters. The population study excluded the presence of this variation in 160 control European subjects (320 chromosomes).

Discussion

We describe a novel mutation p.K211X in exon 3 of the *TITF1* gene encoding TTF-1 found in one patient and her child. The mutated protein is predicted to be truncated in the protein HD, located between the amino acids 190 and 249 [24], where the majority of the missense and nonsense mutations associated to BHC are located. This variation is the first de novo nonsense mutation described in *TITF1*, the others being large or small

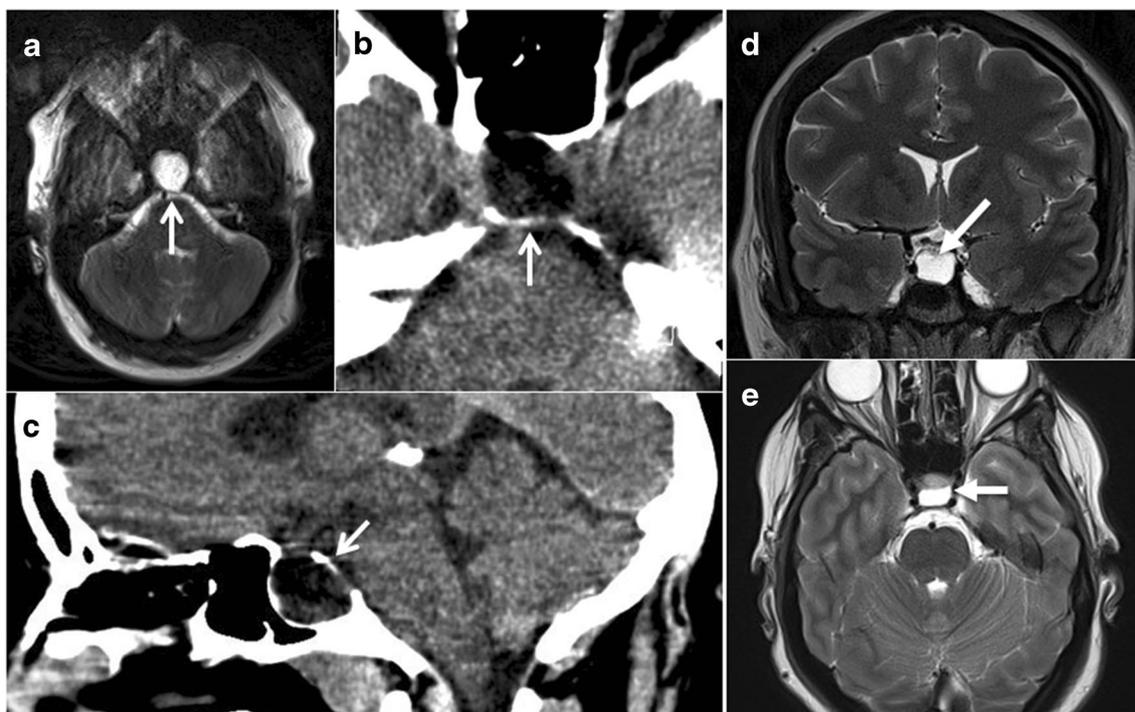

Fig. 1 MR imaging. Imaging of proband showing cystic pituitary mass (*open arrow*) **a** T2-weighted axial MRI, **b** axial CT, **c** sagittal CT; imaging of proband’s daughter showing cystic pituitary mass (*solid arrow*) **d** T2-weighted coronal MRI, **e** T2-weighted axial MRI

deletions, insertions and missense or splice-site mutations. This mutation segregates in a family with an early onset ataxia followed later with choreic movements.

To date, 78 mutations associated with BHC have been reported in the *TITF1* gene including the present paper (see Table 1). Thirty-four are de novo (43.6%), 29 (37.2%) showed an autosomal dominant transmission and, for 15, the transmission was not defined (19.2%). In one case, the same mutation V235P reported by Krude and colleagues [25] and Uematsu and colleagues [26] is described as a de novo mutation in the first paper and with autosomal dominant transmission in the second. The two patients likely belong to different populations, the first of German origin and the second of Japanese origin. The reason for such a high rate of de novo mutations in this

gene is not clear. A reduction of fecundity or fitness conferred by some *TITF1* mutations could be possible. The wide spectrum of symptoms related to *TITF1* mutations may support this hypothesis, including severe respiratory distress leading to an early death [27] and atypical features such as developmental delay [28] and microcephaly [29].

The high rate of de novo mutations and incomplete penetrance has significant implications for clinical diagnosis and genetic counselling. Since evidence of autosomal dominant inheritance is absent in many cases of BHC, mutational screening of *TITF1* is important not only in cases of juvenile-onset chorea but also in early onset ataxia where no other cause is found, as was the case with our case when she first presented. Importantly, the risk of transmission to

Fig. 2 Family tree. Affected individuals II 05 and III 01 carry the K211X mutation. II 03 has clinically confirmed relapsing remitting multiple sclerosis. For I 01, paternity was confirmed via DNA polymorphisms

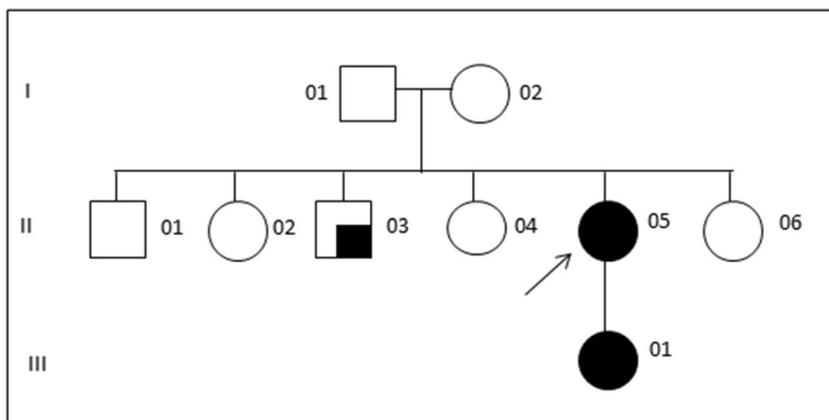

Table 1 Mutations in *TITF1* with neurological, thyroid, lung or pituitary involvement

Mutation	Exon	Mutation	Transmission	Pituitary	Brain	Thyroid	Lung	Origin	Reference
Stop	2	p.Y98X	AD	–	+	+	+	Japan	[39]
Stop	2	p.Q107X	AD	–	+	–	–	Spain	[40]
I	2	p.Y116fsX323	De novo	–	+	+	+	NR	[41]
I	2	p.Y116X	AD	NR	+	–	–	NR	[42]
Stop	2	p.C117X	?	NR	+	+	+	NR	[25]
D	2	p.P129fsX307	De novo	NR	+	–	+	US	[43]
Stop	2	p.Y144X	?	NR	+	+	–	France	[44]
Stop	2	p.Y144X	?	NR	+	+	+	US	[43]
SP	2-3	c.463 + 1_463 + 4del	AD	NR	+	+	–	NR	[42]
SP	2-3	c.463 + 1G > A	De novo	–	+	+	+	Spain	[45]
SP	2-3	c.464-9C > A	AD	–	+	+	–	Japan	[46]
SP	2-3	c.464-1G > A	De novo	–	+	+	+	Spain	[47]
SP	2-3	c.464-2A > C	AD	–	+	–	–	UK	[1]
SP	2-3	c.464-2A > T	AD	–	+	–	NR	Canada	[31]
SP	2-3	c.464-2A > G	AD	–	+	+	+	US	[48]
SP	2-3	c.464-2A > G	De novo	–	+	+	+	France	[49]
D	3	p.S163fsX2	De novo	NR	+	+	+	NR	[42]
Stop	3	p.S175X	AD	Empty sella	+	+	+	Italy	[28, 34]
D	3	p.P185fsX250	De novo	NR	+	+	+	US	[43]
I/D	3	p.P187fsX196	De novo	–	+	+	+	Japan	[50]
D	3	p.R195fsX32	AD	NR	+	+	+	Brazil	[51]
MS	3	p.R195W	De novo	NR	+	+	+	US	[43]
MS	3	p.L197P	?	NR	+	–	+	US	[43]
MS	3	p.F198L	AD	NR	–	–	+	US	[43]
MS	3	p.F198L	?	NR	–	–	+	US	[43]
MS	3	p.F198L	?	NR	–	–	+	US	[43]
Stop	3	p.S199X	?	NR	+	+	–	NR	[25]
Stop	3	p.E205X	AD	–	+	–	–	Germany	[8]
MS	3	p.L206V	De novo	–	+	–	–	France	[42, 49]
Stop	3	p.R208X	AD	–	+	–	–	UK	[23]
Stop	3	p.K211X	De novo	Cystic mass	+	+	–	UK	Present study
MS	3	p.Y215D	De novo	NR	+	+	–	NR	[42]
Stop	3	p.S217X	AD	–	+	+	–	Ashkenazi Jewish	[52]
MS	3	p.L224R	AD	NR	+	+	–	NR	[42]
I	3	p.A225fsX228	De novo	NR	+	–	–	NR	[25]
MS	3	p.P233L	De novo	NR	+	+	–	France	[49]
MS	3	p.V235P	De novo	Cystic mass	+	+	+	NR	[25]
MS	3	p.V235P	AD	–	+	+	–	Japan	[26]
MS	3	p.I237F	De novo	NR	NR	+	+	French Canadian	[27]
MS	3	p.I237M	De novo	NR	–	+	+	US	[53]
MS	3	p.W238L	AD	–	+	NR	NR	US	[5]
MS	3	p.Q240P	De novo	–	+	+	–	France	[42, 49]
MS	3	p.R243S	AD	–	+	NR	NR	Netherlands	[5]
MS	3	p.R243P	AD	NR	+	–	–	NR	[42]
Stop	3	p.Y244X	AD	NR	+	+	–	NR	[42]
Stop	3	p.Q249X	AD	–	+	–	–	Portugal	[54]
D	3	p.G266del	AD	–	+	NR	+	Italy	[55]
I	3	p.G269_271dupGGG ^a	?	NR	+	–	+	US	[43]
I/D	3	p.274_280del7aa and p.G273fsX152	?	NR	+	+	+	US	[43]

Table 1 (continued)

Mutation	Exon	Mutation	Transmission	Pituitary	Brain	Thyroid	Lung	Origin	Reference
D		p.A280fsX161	AD	NR	+	+	+	France	[44]
D	3	p.L293del	De novo	NR	+	+	+	NR	[42]
D	3	p.G303fsX77	AD	–	+	NR	NR	UK	[5]
D	3	p.A306fsX350	AD	–	+	+	–	Spain	[56]
D	3	p.Q327fsX121	De novo	–	+	+	+	Netherlands	[3]
I	3	p.H349fsX90	De novo	NR	+	+	+	US	[43]
D	3	p.Q357fsX24	AD	–	+	–	–	NR	[57]
D	3	p.S366fsX67	?	NR	–	+	+	US	[43]
I	3	p.T389fsX52	?	NR	+	+	+	US	[43]
LD		del 14q13-q21	De novo	–	NR	+	+	Belgium	[58]
LD		del 14q12-q13.3	De novo	– ^b	+	+	+	NR	[29]
LD		del 14 1.2 MB	De novo	–	+	NR	NR	Italy	[5]
LD		del 14 1.2 MB	AD	Stalk duplication	+	+	NR	Italy	[35]
LD		del 14q11.2-q13.3	?	Cystic mass	+	+	+	NR	[25]
LD		del 14q13	De novo	–	+	+	+	France	[49]
LD		del 14 0.9 MB	AD	–	+	+	+	France	[59]
LD		del 14q12-q13	De novo	–	+	+	+	Japan	[26]
LD		del 14q13.2-q22.1	De novo	NR	+	–	–	NR	[42]
LD		del 14q13.2-q21.2	De novo	NR	+	+	–	NR	[42]
LD		del 14q13.3	De novo	NR	+	+	–	NR	[42]
LD		del 14q13.1-q21.1	De novo	NR	+	+	+	US	[43]
LD		del 14q13.3	?	NR	+	+	+	US	[43]
LD		del 14q13.3-q21.1	De novo	NR	+	+	+	US	[43]
LD		del 14q13.1-q21.1	De novo	NR	+	+	+	US	[43]
LD		DEL ex1-2	?	NR	+	+	+	US	[43]
LD		del 14q13.2-q21.1	De novo	–	+	+	–	Australia	[60]
LD		del 14q13.3	AD	NR	+	+	+	France	[44]
LD		del 14q13.3	De novo	NR	+	+	–	France	[44]

SP splicing mutation, *LD* large deletion, *M* missense, *AD* autosomal dominant, *NR* not recorded, ? unknown

^a Two unrelated patients

^b No pituitary abnormality but cystic mass of cavum septum pellucidum

subsequent generations remains 50 % even in such seemingly sporadic cases. Mutational screening should also be considered in cases of autosomal dominant early onset ataxia with extracerebellar signs—the so-called ADCA type I according to the Harding classification—if other more common causes have been excluded and particularly if chorea is present [30].

The cause of the proband's ataxia is not clear as there was no evidence of cerebellar or frontal atrophy on imaging and no clinical evidence of sensory neuropathy. Histopathological studies in BHC are few and associated with sparse changes. Kleiner-Fisman et al. [31] found no gross or microscopic abnormalities apart from some mild frontal-parietal-temporal atrophy and non-specific astrocytosis of the globus pallidus, thalamus, hippocampus and periaqueductal grey matter. Subsequent re-examination of the same brain showed a reduced density of striatal met-enkephalin- and substance-P-

immunoreactive nerve fibres [32]. Of note, this patient did not show cerebellar ataxia. Therefore, in our case, we hypothesize that there may be a dysfunction of the basal ganglia-cerebellar loops [33] responsible for the cerebellar syndrome.

The distribution of point mutations in the *TITF1* gene causing BHC is uneven. No mutations are described in exon 1, whereas the acceptor splice site at exon 3 appears to be a mutational hot-spot with six mutations affecting this site reported. Mutations truncating the protein span the whole gene affecting all protein domains. Missense mutations associated with BHC are exclusively located in the HD and not in other protein regulatory domains, presumably impairing the binding activity of the transcription factor with DNA.

Cystic pituitary masses and abnormalities of the *sella turcica* are reported in just a few cases: five out of the 78

cases hitherto published (6.4 %) (see Table 1) associated with missense and nonsense mutations and large deletions [25, 28, 34, 35]. Silberschmidt and colleagues [36] defined in vivo the role of two different *TITF1* transcriptional activation domains flanking the nuclear localization signal (NLS) and the HD, namely the N-terminal (N-AD) and the C-terminal (C-AD) activation domains. These portions of the protein have different developmental functions. In particular, the N-AD seems to be essential for pituitary morphogenesis whereas both are essential for thyroid morphogenesis. None of the reported mutations associated with pituitary defects is located in the N-AD. However, this is not necessarily surprising, since truncated proteins are unable to translocate into the nucleus, notwithstanding the presence of the NLS in many cases [28], probably impairing the function of N-AD. Furthermore, the remarkable phenotypic heterogeneity observed in BHC families showing pituitary abnormalities suggests that other factors may modify *TITF1* activity in pituitary development. These may include other genes, transcription factor haploinsufficiency of various causes [37] and epigenetic mechanisms [38]. Much further work remains to elucidate this problem.

Acknowledgments We would like to thank the study family for agreeing to publication of their case history. PG receives funding from the European Friedreich's Ataxia Consortium for Translational Studies (EFACTS; HEALTH-F2-2010-242193; FP7 Grant). PG and MHP work at University College London Hospitals/University College London which receives a proportion of its funding from the Department of Health's National Institute for Health Research Biomedical Research Centres funding scheme. PG is also supported by NIHR.

Competing Interests The authors report no conflicts of interest.

Open Access This article is distributed under the terms of the Creative Commons Attribution License which permits any use, distribution, and reproduction in any medium, provided the original author(s) and the source are credited.

References

- Asmus F, Devlin A, Munz M, Zimprich A, Gasser T, Chinnery PF. Clinical differentiation of genetically proven benign hereditary chorea and myoclonus-dystonia. *Mov Disord.* 2007;22(14):2104–9.
- Harper PS. Benign hereditary chorea. Clinical and genetic aspects. *Clin Genet.* 1978;13(1):85–95.
- Willemsen MA, Breedveld GJ, Wouda S, Otten BJ, Yntema JL, Lammens M, et al. Brain-Thyroid-Lung syndrome: a patient with a severe multi-system disorder due to a de novo mutation in the thyroid transcription factor 1 gene. *Eur J Pediatr.* 2005;164(1):28–30.
- Haerer AF, Currier RD, Jackson JF. Hereditary nonprogressive chorea of early onset. *N Engl J Med.* 1967;276(22):1220–4.
- Breedveld GJ, van Dongen JW, Danesino C, Guala A, Percy AK, Dure LS, et al. Mutations in *TITF-1* are associated with benign hereditary chorea. *Hum Mol Genet.* 2002;11(8):971–9.
- Kleiner-Fisman G. Benign hereditary chorea. *Hand Clin Neurol.* 2011;100:199–212.
- Fernandez M, Raskind W, Matsushita M, Wolff J, Lipe H, Bird T. Hereditary benign chorea: clinical and genetic features of a distinct disease. *Neurology.* 2001;57:106–10.
- Asmus F, Horber V, Pohlenz J, Schwabe D, Zimprich A, Munz M, Schöning M, Gasser T. A novel *TITF-1* mutation causes benign hereditary chorea with response to levodopa. *Neurol.* 2005;64(11):1952–4.
- Robinson RO, Thornett CE. Benign hereditary chorea—response to steroids. *Dev Med Child Neurol.* 1985;27(6):814–6.
- Friederich RL. Benign hereditary chorea improved on stimulant therapy. *Pediatr Neurol.* 1996;14(4):326–7.
- Chun RW, Daly RF, Mansheim Jr BJ, Wolcott GJ. Benign familial chorea with onset in childhood. *JAMA.* 1973;225(13):1603–7.
- Leli DA, Furlow Jr TW, Falgout JC. Benign familial chorea: an association with intellectual impairment. *J Neurol Neurosurg Psychiatry.* 1984;47(5):471–4.
- Schady W, Meara RJ. Hereditary progressive chorea without dementia. *J Neurol Neurosurg Psychiatry.* 1988;51(2):295–7.
- Schrag A, Quinn NP, Bhatia KP, Marsden CD. Benign hereditary chorea—entity or syndrome? *Mov Disord.* 2000;15(2):280–8.
- Asmus F, Langseth A, Doherty E, Nestor T, Munz M, Gasser T, et al. “Jerky” dystonia in children: spectrum of phenotypes and genetic testing. *Mov Disord.* 2009;24(5):702–9.
- Inzelberg R, Weinberger M, Gak E. Benign hereditary chorea: an update. *Parkinsonism Relat Disord.* 2011;17(5):301–7.
- Bingle CD. Thyroid transcription factor-1. *Int J Biochem Cell Biol.* 1997;29(12):1471–3.
- Lazzaro D, Price M, de Felice M, di Lauro R. The transcription factor TTF-1 is expressed at the onset of thyroid and lung morphogenesis and in restricted regions of the foetal brain. *Development.* 1991;113:1093–104.
- Kimura S, Hara Y, Pineau T, Fernandez-Salguero P, Fox CH, Ward JM, et al. The T/ebp null mouse: thyroid-specific enhancer-binding protein is essential for the organogenesis of the thyroid, lung, ventral forebrain, and pituitary. *Genes Dev.* 1996;10:60–9.
- Sussel L, Marin O, Kimura S, Rubenstein JLR. Loss of *Nkx2.1* homeobox gene function results in a ventral to dorsal molecular respecification within the basal telencephalon: evidence for a transformation of the pallidum into the striatum. *Development.* 1999;126:3359–70.
- Ju Lee B, Cho GJ, Norgren RB, Junier MP, Hill DF, Tapia V, et al. *TTF-1*, a homeodomain gene required for diencephalic morphogenesis, is postnatally expressed in the neuroendocrine brain in a developmentally regulated and cell-specific fashion. *Mol Cell Neurosci.* 2001;17:107–26.
- Shimohata T, Hara K, Sanpei K, Nunomura J, Maeda T, Kawachi I, et al. Novel locus for benign hereditary chorea with adult onset maps to chromosome 8q21.3 q23.3. *Brain.* 2007;130(9):2302–9.
- Provenzano C, Veneziano L, Appleton R, Frontali M, Civitareale D. Functional characterization of a novel mutation in *TITF-1* in a patient with benign hereditary chorea. *J Neurol Sci.* 2008;264(1–2):56–62.
- Guazzi S, Price M, De Felice M, Damante G, Mattei MG, Di Lauro R. Thyroid nuclear factor 1 (*TTF-1*) contains a homeodomain and displays a novel DNA binding specificity. *EMBO J.* 1990;9(11):3631–9.
- Krude H, Schütz B, Biebermann H, von Moers A, Schnabel D, Neitzel H, et al. Choreoathetosis, hypothyroidism, and pulmonary alterations due to human *NKX2-1* haploinsufficiency. *J Clin Invest.* 2002;109(4):475–80.
- Uematsu M, Haginoya K, Kikuchi A, Nakayama T, Kakisaka Y, Numata Y, et al. Hypoperfusion in caudate nuclei in patients with brain-lung-thyroid syndrome. *J Neurol Sci.* 2012;315(1–2):77–81.
- Maquet E, Costagliola S, Parma J, Christophe-Hobertus C, Oligny LL, Fournet JC, et al. Lethal respiratory failure and mild primary

- hypothyroidism in a term girl with a de novo heterozygous mutation in the TITF1/NKX2.1 gene. *J Clin Endocrinol Metab.* 2009;94(1):197–203.
28. Ferrara AM, De Michele G, Salvatore E, Di Maio L, Zampella E, Capuano S, et al. A novel NKX2.1 mutation in a family with hypothyroidism and benign hereditary chorea. *Thyroid.* 2008;18(9):1005–9.
 29. Iwatani N, Mabe H, Devriendt K, Kodama M, Mücke T. Deletion of NKX2.1 gene encoding thyroid transcription factor-1 in two siblings with hypothyroidism and respiratory failure. *J Pediatr.* 2000;137(2):272–6.
 30. Matilla Dueñas A, Goold R and Giunti P. Molecular pathogenesis of spinocerebellar ataxias. *Brain.* 2006;129:1357–1370
 31. Kleiner-Fisman G, Rogaeva E, Halliday W, Houle S, Kawarai T, Sato C, Medeiros H, St. George-Hyslop PH & Lang AE. Benign Hereditary Chorea: Clinical, Genetic, and Pathological Findings. *Ann. Neurol.* 2003;54:244–247.
 32. Kleiner-Fisman G, Calingasan NY, Putt M, Chen J, Flint Beal M & Lang AE. Alterations of Striatal Neurons in Benign Hereditary Chorea. *Mov. Dis.* 2005;20(10):1353–57
 33. Middleton FA & Strick PL. Basal ganglia and cerebellar loops: motor and cognitive circuits. *Brain Res. Rev.* 2000;31:236–250.
 34. Salvatore E, Di Maio L, Filla A, Ferrara AM, Rinaldi C, Sacca F, et al. Benign hereditary chorea: clinical and neuroimaging features in an Italian family. *Mov Dis.* 2010;25(10):1491–96.
 35. Accornero S, Danesino C, Bastianello S, D'Errico I, Guala A, Chiovato L. Duplication of the pituitary stalk in a patient with a heterozygous deletion of chromosome 14 harboring the thyroid transcription factor-1 gene. *J Clin Endocrinol Metab.* 2010;95(8):3595–3596
 36. Silberschmidt D, Rodriguez-Mallon A, Mithboakar P, Cali G, Amendola E, Sanges R, et al. In vivo role of different domains and of phosphorylation in the transcription factor Nkx2-1. *BMC Dev Biol.* 2011;11:9.
 37. Seidman JG & Seidman C. Transcription factor haploinsufficiency : when half a loaf is not enough. *J Clin Invest.* 2002;109(4):451–455.
 38. Coa Y, Vo T, Millian G, T J-B, Kotton D, Mason RJ, Williams MC, et al. Epigenetic mechanisms modulate thyroid transcription factor 1-mediated transcription of the surfactant protein B gene. *J Biol Chem.* 2010;285(3):2152–2164.
 39. Nakamura K, Sekijima Y, Nagamatsu K, Yoshida K, Ikeda S. A novel nonsense mutation in the TITF-1 gene in a Japanese family with benign hereditary chorea. *J Neurol Sci.* 2012;313(1-2):189–92.
 40. Sempere AP, Aparicio S, Mola S, Pérez-Tur J. Benign hereditary chorea: clinical features and long-term follow-up in a Spanish family. *Parkinsonism Relat Disord.* 2013;19(3):394–6.
 41. Pohlentz J, Dumitrescu A, Zundel D, Martiné U, Schönberger W, Koo E, et al. Partial deficiency of thyroid transcription factor 1 produces predominantly neurological defects in humans and mice. *J Clin Invest.* 2002;109:469–473.
 42. Gras D, Jonard L, Roze E, Chantot-Bastaraud S, Koht J, Motte J, et al. Benign hereditary chorea: phenotype, prognosis, therapeutic outcome and long term follow-up in a large series with new mutations in the TITF1/NKX2-1 gene. *J Neurol Neurosurg Psych.* 2012;83(10):956–62.
 43. Hamvas A, Deterding RR, Wert SE, White FV, Dishop MK, Alfano DN, et al. Heterogeneous pulmonary phenotypes associated with mutations in the thyroid transcription factor gene NKX2-1. *Chest.* 2013 Feb 21. doi:10.1378/chest.12-2502. [Epub ahead of print] PubMed PMID: 23430038.
 44. Teissier R, Guillot L, Carré A, Morandini M, Stuckens C, Ythier H, et al. Multiplex Ligation-dependent Probe Amplification improves the detection rate of NKX2.1 mutations in patients affected by brain-lung-thyroid syndrome. *Horm Res Paediatr.* 2012;77(3):146–51.
 45. Fons C, Rizzu P, Garcia-Cazorla A, Martorell L, Ormazabal A, Artuch R, et al. TITF-1 gene mutation in a case of sporadic non-progressive chorea. Response to levodopa treatment. *Brain Dev.* 2012;34(3):255–7.
 46. Konishi T, Kono S, Fujimoto M, Terada T, Matsushita K, Ouchi Y, et al. Benign hereditary chorea: dopaminergic brain imaging in patients with a novel intronic NKX2.1 gene mutation. *J Neurol.* 2013;260(1):207–13.
 47. Barreiro J, Alonso-Fernández JR, Castro-Feijoo L, Colón C, Cabanas P, Heredia C, et al. Congenital hypothyroidism with neurological and respiratory alterations: a case detected using a variable diagnostic threshold for TSH. *J Clin Res Pediatr Endocrinol.* 2011;3(4):208–11.
 48. Doyle DA, Gonzalez I, Thomas B, Scavina M. Autosomal dominant transmission of congenital hypothyroidism, neonatal respiratory distress, and ataxia caused by a mutation of NKX2-1. *J Pediatr.* 2004;145(2):190–3.
 49. Carré A, Szinnai G, Castanet M, Sura-Trueba S, Tron E, Broutin-L'Hermite I, et al. Five new TTF1/NKX2.1 mutations in brain-lung-thyroid syndrome: rescue by PAX8 synergism in one case. *Hum Mol Genet.* 2009;18(12):2266–76.
 50. Nagasaki K, Narumi S, Asami T, Kikuchi T, Hasegawa T, Uchiyama M. Mutation of a gene for thyroid transcription factor-1 (TITF1) in a patient with clinical features of resistance to thyrotropin. *Endocrinol J.* 2008;55(5):875–8.
 51. Nettore IC, Ferrara AM, Mirra P, Sibilio A, Pagliara V, Kamoi Kay CS, et al. Identification and functional characterization of a novel mutation in the NKX2-1 gene: comparison with the data in the literature. *Thyroid.* 2013;23(6):675–82.
 52. Glik A, Vuillaume I, Devos D, Inzelberg R. Psychosis, short stature in benign hereditary chorea: a novel thyroid transcription factor-1 mutation. *Mov Disord.* 2008;23(12):1744–7.
 53. Gillett ES, Deutsch GH, Bamshad MJ, McAdams RM, Mann PC. Novel NKX2.1 mutation associated with hypothyroidism and lethal respiratory failure in a full-term neonate. *J Perinatol.* 2013;33(2):157–60.
 54. Costa MC, Costa C, Silva AP, Evangelista P, Santos L, Ferro A, et al. Nonsense mutation in TITF1 in a Portuguese family with benign hereditary chorea. *Neurogenetics.* 2005;6(4):209–15.
 55. Zorzi G, Invernizzi F, Zibordi F, Costa C, Ciano C, Garavaglia B, et al. Clinical features of a new family with benign hereditary chorea carrying a novel TITF-1 mutation. *Mov Dis.* 2008;23:S224.
 56. Moya CM, Perez de Nanclares G, Castaño L, Potau N, Bilbao JR, Carrascosa A, et al. Functional study of a novel single deletion in the TITF1/NKX2.1 homeobox gene that produces congenital hypothyroidism and benign chorea but not pulmonary distress. *J Clin Endocrinol Metab.* 2006;91(5):1832–41.
 57. Mahajnah M, Inbar D, Steinmetz A, Heutink P, Breedveld GJ, Straussberg R. Benign hereditary chorea: clinical, neuroimaging, and genetic findings. *J Child Neurol.* 2007;22(10):1231–4.
 58. Devriendt K, Vanhole C, Matthijs G, de Zegher F. Deletion of thyroid transcription factor-1 gene in an infant with neonatal thyroid dysfunction and respiratory failure. *N Engl J Med.* 1998;338(18):1317–8.
 59. Devos D, Vuillaume I, de Beccdelievre A, de Martinville B, Dhaenens CM, Cuvellier JC, et al. New syndromic form of benign hereditary chorea is associated with a deletion of TITF-1 and PAX-9 contiguous genes. *Mov Dis.* 2006;21(12):2237–40.
 60. Dale RC, Grattan-Smith P, Nicholson M, Peters GB. Microdeletions detected using chromosome microarray in children with suspected genetic movement disorders: a single-centre study. *Dev Med Child Neurol.* 2012;54(7):618–23.