

Erratum to: Review Article: Retropharyngeal Abscess—Mimickers and Masqueraders

Paresh Pramod Naik¹ · Jayita Poduval¹ · Shilpa Divakaran¹

Published online: 21 April 2017
© Association of Otolaryngologists of India 2017

Erratum to: Indian J Otolaryngol Head Neck Surg DOI 10.1007/s12070-017-1105-6

Unfortunately, in the published article, Figures 4 and 5 were interchanged. The correct versions are given below (Figs. 4, 5).



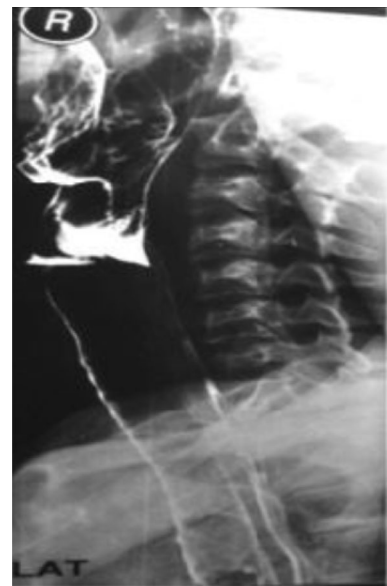

Fig. 4 Barium swallow

The online version of the original article can be found under
doi:[10.1007/s12070-017-1105-6](https://doi.org/10.1007/s12070-017-1105-6).

✉ Paresh Pramod Naik
pareshnaikp@gmail.com

¹ Department of ENT, Pondicherry Institute of Medical Sciences, Kalapet, Ganapathyetikulam, Puducherry 605014, India



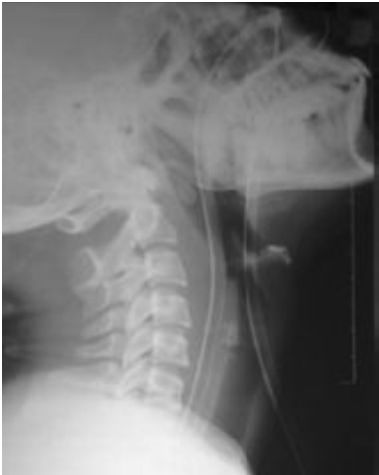

Fig. 5 X-ray post-nasogastric tube insertion