

## Erratum to: Tumor burden evaluation in NF1 patients with plexiform neurofibromas in daily clinical practice

L. Pratt<sup>1</sup> · D. Helfer<sup>2</sup> · L. Weizman<sup>2</sup> · B. Shofty<sup>3</sup> · S. Constantini<sup>3,4</sup> ·  
L. Joskowicz<sup>2</sup> · D. Ben Bashat<sup>4,5</sup> · L. Ben-Sira<sup>1,4</sup>

Published online: 12 April 2015  
© Springer-Verlag Wien 2015

**Erratum to: Acta Neurochir**

**DOI 10.1007/s00701-015-2366-z**

The original version of this paper unfortunately contained error. Figure 1c is incorrect and should be replaced by the following Fig. 1c:



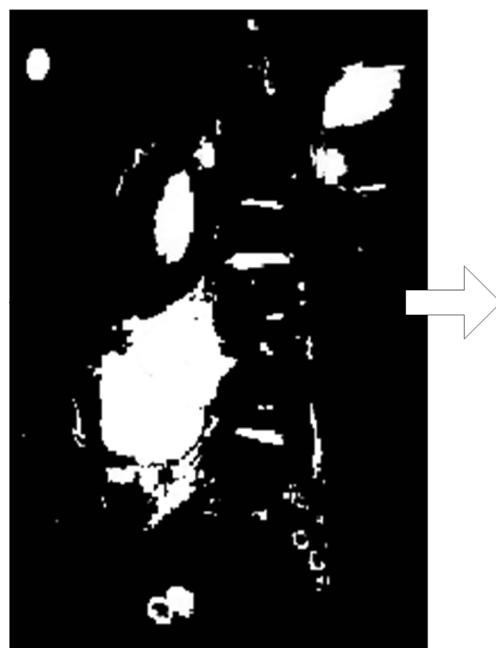

(c)

The online version of the original article can be found at <http://dx.doi.org/10.1007/s00701-015-2366-z>.

✉ L. Pratt  
litalpratt@gmail.com

<sup>1</sup> Imaging Division, Tel Aviv Sourasky Medical Center, 6 Weizmann Street, Tel Aviv 64239, Israel

<sup>2</sup> School of Engineering and Computer Science, The Hebrew University of Jerusalem, Jerusalem, Israel

<sup>3</sup> Department of Pediatric Neurosurgery, and the Gilbert International Neurofibromatosis Center, Tel Aviv Sourasky Medical Center, Tel Aviv, Israel

<sup>4</sup> Sackler Faculty of Medicine, Tel Aviv University, Tel Aviv, Israel

<sup>5</sup> Functional Brain Center, Tel Aviv Sourasky Medical Center, Tel Aviv, Israel