

Erratum to: Yttrium-90 Radioembolization for Unresectable Combined Hepatocellular-Cholangiocarcinoma

Lauren S. Chan¹ · Daniel Y. Sze¹ · George A. Poultsides² · John D. Louie¹ · Mohammed A. Abdelrazek Mohammed¹ · David S. Wang¹

Published online: 22 May 2017

© Springer Science+Business Media New York and the Cardiovascular and Interventional Radiological Society of Europe (CIRSE) 2017

Erratum to: *Cardiovasc Intervent Radiol* DOI 10.1007/s00270-017-1648-7

In the original article, Fig. 2B was incorrect. The correct version of Fig. 2B is as follows:

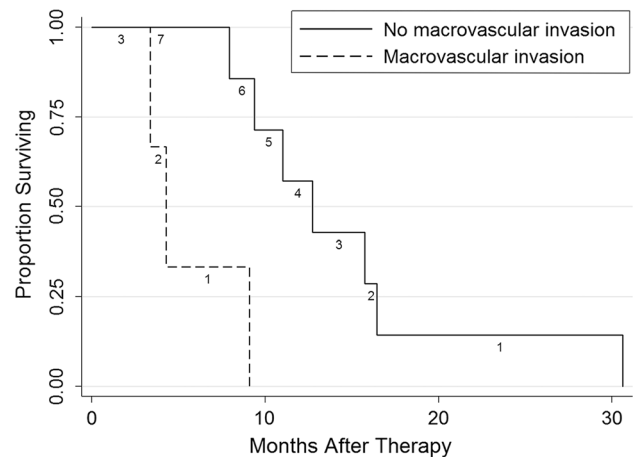

Fig. 2 Overall survival after radioembolization for cHCC-CC, **A** stratified by ECOG performance status ($P = 0.032$) and **B** by macrovascular invasion ($P = 0.001$)

The online version of the original article can be found under doi:[10.1007/s00270-017-1648-7](https://doi.org/10.1007/s00270-017-1648-7).

✉ David S. Wang
davidwang@stanford.edu

¹ Division of Interventional Radiology, Stanford University School of Medicine, 300 Pasteur Drive, H3630, Stanford, CA 94305-5642, USA

² Department of Surgery, Stanford University School of Medicine, Stanford, CA, USA