ORIGINAL ARTICLE



Multiparametric PET and MRI of myocardial damage after myocardial infarction: correlation of integrin $\alpha v\beta 3$ expression and myocardial blood flow

Marcus R. Makowski^{1,2} • Christoph Rischpler^{1,3} • Ullrich Ebersberger⁴ • Alexandra Keithahn¹ • Markus Kasel⁴ • Ellen Hoffmann⁴ • Tienush Rassaf⁵ • Horst Kessler⁶ • Hans-Jürgen Wester⁷ • Stephan G. Nekolla¹ • Markus Schwaiger¹ • Ambros J. Beer^{1,8}

Received: 18 June 2020 / Accepted: 8 September 2020 / Published online: 24 September 2020 $\hfill \hfill \$

Abstract

Purpose Increased angiogenesis after myocardial infarction is considered an important favorable prognostic parameter. The $\alpha\nu\beta3$ integrin is a key mediator of cell-cell and cell-matrix interactions and an important molecular target for imaging of neovasculature and repair processes after MI. Thus, imaging of $\alpha\nu\beta3$ expression might provide a novel biomarker for assessment of myocardial angiogenesis as a prognostic marker of left ventricular remodeling after MI. Currently, there is limited data available regarding the association of myocardial blood flow and $\alpha\nu\beta3$ integrin expression after myocardial infarction in humans.

Methods Twelve patients were examined 31 ± 14 days after MI with PET/CT using [18 F]Galacto-RGD and [13 N]NH₃ and with cardiac MRI including late enhancement on the same day. Normal myocardium (remote) and areas of infarction (lesion) were identified on the [18 F]Galacto-RGD PET/CT images by correlation with [13 N]NH₃ PET and cardiac MRI. Lesion/liver-, lesion/blood-, and lesion/remote ratios were calculated. Blood flow and [18 F]Galacto-RGD uptake were quantified and correlated for each myocardial segment (AHA 17-segment model).

Results In 5 patients, increased [18 F]Galacto-RGD uptake was notable within or adjacent to the infarction areas with a lesion/remote ratio of 46% (26–83%; lesion/blood 1.15 ± 0.06; lesion/liver 0.61 ± 0.18). [18 F]Galacto-RGD uptake correlated significantly with infarct size (R = 0.73; p = 0.016). Moreover, it correlated significantly with restricted blood flow for all myocardial segments (R = -0.39; p < 0.0001) and even stronger in severely hypoperfused areas (R = -0.75; p < 0.0001).

Conclusion [18 F]Galacto-RGD PET/CT allows the visualization and quantification of myocardial $\alpha v \beta 3$ expression as a key player in angiogenesis in a subset of patients after MI. $\alpha v \beta 3$ expression was more pronounced in patients with larger infarcts and was generally more intense but not restricted to areas with more impaired blood flow, proving that tracer uptake was largely independent of unspecific perfusion effects. Based on these promising results, larger prospective studies are warranted to evaluate the potential of $\alpha v \beta 3$ imaging for assessment of myocardial angiogenesis and prediction of ventricular remodeling.

Marcus R. Makowski, Christoph Rischpler, Markus Schwaiger and Ambros J. Beer contributed equally to this work.

This article is part of the Topical Collection on Cardiology

- Christoph Rischpler Christoph.Rischpler@uk-essen.de
- Department of Nuclear Medicine, School of Medicine, Technical University of Munich, Munich, Germany
- Department of Diagnostic and Interventional Radiology, School of Medicine, Technical University of Munich, Munich, Germany
- Olinic for Nuclear Medicine, University Hospital Essen, University of Duisburg-Essen, Hufelandstrasse 55, 45147 Essen, Germany
- Department of Cardiology, Klinikum Bogenhausen, Munich, Germany

- Department of Cardiology and Vascular Medicine, West German Heart and Vascular Center, University Hospital Essen, University of Duisburg-Essen, Essen, Germany
- Department of Chemistry, Institute for Advanced Study and Center of Integrated Protein Science, Technical University of Munich, Garching, Germany
- Pharmaceutical Radiochemistry, Technical University of Munich, Klinikum rechts der Isar, Munich, Germany
- B Department of Nuclear Medicine, University Ulm, Ulm, Germany



Keywords Molecular imaging · PET/CT · Integrin ανβ3 · Angiogenesis · Myocardial infarction

Introduction

Myocardial infarction (MI) and subsequent left ventricular (LV) remodeling is the most frequent underlying cause for the development of chronic heart failure [1, 2]. LV remodeling is characterized by complex cellular and structural processes leading to progressive LV dilatation and deterioration of cardiac function [3]. The extent of myocardial damage is an important determinant of both prognosis and the risk of remodeling after MI [4, 5]. After initial cell death, myocardial tissue in infarcted areas undergoes a healing process associated with inflammation, angiogenesis, fibroblast proliferation, and collagen expression resulting in scar formation [1]. Poor infarct healing and infarct expansion during this phase can influence LV geometry and contribute to progressive remodeling [1, 6]. Modifications of the angiogenic response to ischemia have been investigated as potential treatment strategies to limit infarct size and prevent LV remodeling [7, 8]. The efficacy of these therapies is usually assessed by measurement of perfusion or functional parameters [9, 10]. However, results have been variable and sometimes inconclusive, indicating the need for specific imaging tools for monitoring of angiogenesis and ventricular remodeling. Therefore, novel biomarkers for the assessment of LV remodeling are needed. One of the key players in these processes is the integrin $\alpha v \beta 3$. It is a heterodimeric glycoprotein receptor that is highly expressed on endothelial cells during angiogenesis and also on other cells like myofibroblasts [11, 12]. Its expression is upregulated after ischemic myocardial injury in infarcted and border zone regions as part of the early infarct healing process [13-15]. Increased angiogenesis after myocardial infarction is generally considered a favorable prognostic parameter [8, 13, 16–18]. The integrin $\alpha v \beta 3$ could therefore represent a novel biomarker after MI to predict adverse LV remodeling processes. Radiolabeled antagonists containing a cyclic Arg-Gly-Asp (RGD) peptide have been used for molecular imaging of $\alpha v \beta 3$ integrin expression in oncology and after experimental and human MI using radionuclide imaging [13–15, 17–26]. The first PET tracer used clinically for αvβ3 imaging was [18F]Galacto-RGD [27, 28]. This radiotracer is based on the highly $\alpha v \beta 3$ specific cyclic pentapeptide cRGDfK, developed by the group of Kessler et al. [29, 30]. There is evidence suggesting that indeed imaging of $\alpha v \beta 3$ integrin expression with [18F]Galacto-RGD after MI is feasible and associated with post-MI LV remodeling [16]. Imaging of $\alpha v \beta 3$ after MI therefore seems promising and $\alpha v \beta 3$ could represent a novel imaging biomarker for the assessment of LV remodeling in clinical practice. It has been shown that imaging of $\alpha\nu\beta3$ expression in patients after MI is feasible using SPECT [12, 13, 31, 32]. Compared with PET, SPECT imaging has several limitations in the clinical setting. Its sensitivity and spatial resolution are lower and quantification of tracer uptake can be challenging. Furthermore, data on $\alpha\nu\beta3$ imaging after myocardial infarction using PET is limited, and in particular little is known about the relationship of myocardial blood flow and $\alpha\nu\beta3$ expression in this scenario.

Thus, the purpose of this study was to evaluate the feasibility of [18 F]Galacto-RGD PET in patients after acute MI for $\alpha v \beta 3$ expression assessment. In particular, we examined the correlation of $\alpha v \beta 3$ expression with myocardial blood flow and infarct extent as quantified by PET.

Materials and methods

Patients

Patient characteristics are summarized in Table 1. Twelve patients, all male, with acute MI were examined with [18 F]Galacto-RGD PET/CT (mean age 53 ± 12 years, range 35–78 years). Inclusion criteria were history of acute myocardial infarction with successful revascularization within 7 weeks before scanning. Seven (58%) patients suffered a ST-elevation myocardial infarction (STEMI), while 5 patients (42%) suffered a Non-ST-elevation myocardial infarction (NSTEMI). Further inclusion criteria were age over 18 years, and the ability to give written and informed consent. Exclusion criteria were pregnancy, lactation period, and impaired renal function (serum creatinine level > 1.2 mg/dl). The vast majority of patients were not on typical cardiological medication such as ASA, statins, beta blockers, diuretics, or ACE inhibitors/AT II antagonists at the time of the infarction. Only one patient received a drug of the group ACE inhibitors/ AT II antagonists due to hypertension. Further patient characteristics including cardiovascular risk factors, number of diseased vessel, and medication taken prior to and after myocardial infarction are summarized in Table 1.

All patients underwent PET/CT with [¹⁸F]Galacto-RGD and [¹³N]NH₃ within the same imaging session. On the same day cardiac magnetic resonance imaging (MRI) was performed, including CINE sequences for assessment of LV function and volume, as well as late enhancement images after administration of i.v. contrast to evaluate scar formation.



Table 1 Patient characteristics and details on infarct characteristics

	Included patients	
Age	53 ± 12	
Male	12 (100%)	
Cardiovascular risk factors		
Smoking	7 (58%)	
Hypertension	5 (42%)	
Dyslipidemia	7 (58%)	
Diabetes mellitus	3 (25%)	
Family history	3 (25%)	
Infarct location		
Anterior	7 (58%)	
Inferior	3 (25%)	
Lateral	2 (17%)	
No. of diseased vessels		
1-vessel disease	8 (67%)	
2-vessel disease	2 (17%)	
3-vessel disease	2 (17%)	
ECG		
STEMI	7 (58%)	
NSTEMI	5 (42%)	
Previous myocardial infarction	0 (0%)	
S/p CABG	0 (0%)	
Medication	Prior to infraction	After infraction
ASS	0 (0%)	12 (100%)
Statin	0 (0%)	12 (100%)
Beta blocker	0 (0%)	12 (100%)
Diuretics	0 (0%)	6 (50%)
ACE inhibitors/AT II antagonists	1 (8%)	12 (100%)

Informed written consent was obtained from all patients. The ethics committee of our university approved the study protocol.

Radiopharmaceuticals

Synthesis of the precursor and subsequent [¹⁸F]-labeling of Galacto-RGD and synthesis of [¹³N]NH₃ were carried out as described previously [33].

[18F]Galacto-RGD PET/CT imaging

Imaging was performed with a Biograph Sensation 16 PET/CT scanner (Siemens, Forchheim, Germany). One hundred twenty minutes after injection of [¹⁸F]Galacto-RGD (188 ± 19 MBq), an emission scan was performed in the 3D mode covering the area of the heart (three-dimensional mode; 1 bed position, 15 min acquisition time). This time of imaging was chosen to achieve an optimal signal-to-noise ratio based on previous work [28, 34]. Subsequently, an unenhanced low-

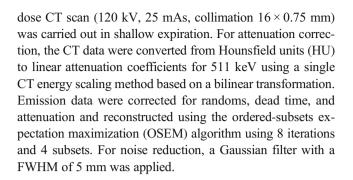

[13N]NH₃ PET/CT

For perfusion quantification, [13 N]NH $_3$ (740 MBq) was administered. Each acquisition consisted of 21 frames (12×10 s, 6×30 s, 3×300 s). Using an analysis program developed at our institution (MunichHeart/NM), the absolute flow was calculated based on a validated three-compartment tracer kinetic model [35].

Magnetic resonance imaging

MRI was performed on a 1.5 T imaging system (Achieva; Philips Healthcare, Best, Netherlands) with a dedicated fivechannel cardiac coil. After acquisition of scout views, a longaxis view, two- and four-chamber views and short-axis views of the left ventricle were obtained. Gadopentetate dimeglumine (Magnevist; Bayer Schering Pharma AG, Berlin, Germany) was administered at 0.2 mmol per kilogram of body weight via an antecubital venous access. The administration of gadopentetate dimeglumine was followed by a 20ml saline injection. Delayed enhancement imaging was started 15–20 min after injection of gadopentetate dimeglumine. Optimization of inversion time (TI) was performed using a standard Look-Locker (turbo field echo-echo planar imaging (EPI)) sequence. This pulse sequence is used to determine the correct TI to null the signal intensity (SI) of normal myocardium. Sequence parameters of the Look-Locker sequence include field of view (FOV), 270×270 mm; matrix, 128×99 ; slice thickness, 10 mm; in-plane resolution, 2.1×2.2 mm; repetition time (TR)/echo time (TE), 40/5.7 ms; flip angle, 15°; and EPI factor 9. The k-space was read out with a centrically reordered technique. All delayed enhancement imaging was performed using prospective ECG-triggering in the breath-hold technique. Data acquisition was performed during the mid-diastole, which was estimated by a time window of minimal cardiac motion. 15-20 min after injection of gadopentetate dimeglumine, a segmented 2D IR-GE (inversion-recovery gradient echo) sequence was started. For both IR sequences, a T1 GE technique was applied. The sequence has the following parameters: TR/TE, 3.6/1.2 ms; bandwidth, 382 Hz per pixel; flip angle: 25°, a typical FOV of 320×320 mm (individually adapted); matrix, 160×160 ;



and number of signal averages 52. The acquired voxel size was $2.0 \times 2.0 \times 8$ mm, reconstructed as $1.25 \times 1.25 \times 8$ mm.

Image analysis

The corrected emission scans were calibrated to standardized uptake values (SUVs; measured activity concentration [Bq/ml] × body weight [g]/injected activity [Bq]). Images were analyzed on a multimodality workplace (MMWP) workstation (Siemens, Erlangen, Germany) (see also Fig. 1 for an example of definition of infarct area and area of [18F]Galacto-RGD uptake).

For measurement of tracer uptake in $[^{13}N]NH_3$ PET, the area of infarction was defined by comparison of $[^{13}N]NH_3$ PET with the normal database.

The ROI for the quantification of the [¹⁸F]Galacto-RGD uptake was manually drawn into the polar map of the [¹⁸F]Galacto-RGD PET data. The goal was to reflect the post-ischemic infarct area in this polar map. To achieve

this, not only the [¹⁸F]Galacto-RGD PET itself but also the [¹³N]NH3 PET images and the MRI images were used as reference. In the case of a low [¹⁸F]Galacto-RGD uptake or an uptake below the remote myocardium, the ROI was based mainly on the [¹³N]NH3 PET and MRI images. To quantify the [¹⁸F]-Galacto-RGD uptake in the remote myocardium, a ROI map was drawn in the opposite myocardial areas without [¹⁸F]-Galacto-RGD uptake, which were clearly not affected by the infarction, i.e., in areas without blood flow impairment in [¹³N]NH3 PET or late gadolinium enhancement in cardiac MRI.

Uptake ratios were calculated as follows: (Uptake [Lesion]/ Uptake [Remote OR Blood OR Liver], where "Lesion", "Remote," "Blood," and "Liver" refer to the tracer uptake in the infarct area, the healthy remote myocardium, the blood, or the liver, respectively. Lesion/remote ratio was expressed as percentage in order to better illustrate the difference between infarcted and remote myocardium (e.g., a lesion/remote ratio

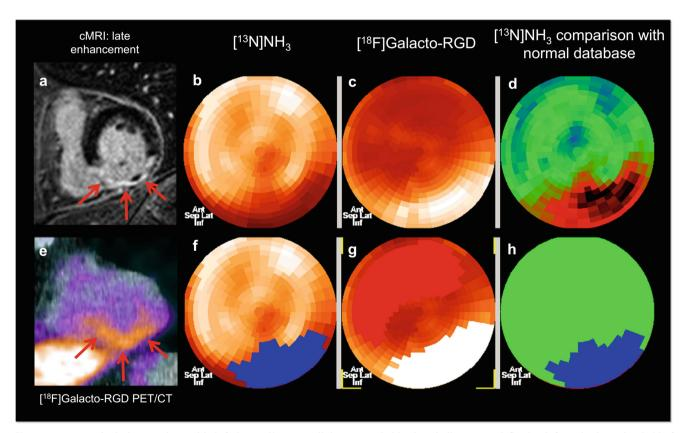

Fig. 1 Image analysis in a patient with inferior wall myocardial infarction. Cardiac MRI (A: short axis late enhancement images) shows intense contrast enhancement in the inferior wall with central no reflow phenomenon indicative of a severe transmural infarction (red arrows). [\begin{align*} \text{13N]NH}_3 PET (B, F: polar maps; D, H: comparison with normal database) shows severely impaired blood flow in the inferior wall, the areas coded in red in D indicate areas with substantially lower flow compared with normal myocardium in a reference population, and the

areas in blue in H indicate areas defined as infarcted using a threshold of 0.5 ml/min/g. [¹⁸F]Galacto-RGD PET/CT (C: polar map without ROIs, G: polar map after manual delineation of the ROI for the infarct area (white) and the remote myocardium without increased [¹⁸F]Galacto-RGD uptake, with normal perfusion and without late gadolinium enhancement (red); E: short axis PET/CT fusion image) shows pronounced tracer uptake in the area of infarction in the inferior wall with no tracer uptake in normal remote myocardium



of 20% indicates that the uptake in the infarct area is 20% above the remote myocardium).

Additionally, for all myocardial segments according to the American Heart Association (AHA) 17-segment model, SUVs for [¹⁸F]Galacto-RGD PET and flow in [¹³N]NH₃ were calculated and correlated. Definition of infarcted segments was flow of less than 0.5 ml/min/g.

All data sets for the assessment of late enhancement MR imaging of the left and right ventricle were viewed on Totoku monitors (ME 203L, Totoku, Japan). The transmural extent and patterns were evaluated based on the segmentation model of the American Heart Association Guidelines. LE was defined as present only when detectable in two orthogonal planes.

Statistical analysis

Signal intensities determined for the different regions are expressed as mean \pm standard error of the mean (SEM) or in box-and-whisker plots with median, 25th-75th percentile and lowest to highest value. Differences between the different subgroups were evaluated by using a Mann-Whitney test. For comparison of unmatched, continuous variables, the 2tailed unpaired Student t test was used. For linear regression analysis, Spearman's rank correlation coefficient r and the pvalue derived from a two-tailed Student t-distribution were computed. Spearman's correlation coefficient r is a measure for the size of the effect. To determine how strong the correlation found is, the classification of Cohen can be used [36]: r = .10 corresponds to a weak effect, r = .30 corresponds to a medium effect, r = .50 corresponds to a strong effect. Statistical significance was assigned for p < 0.05. Computations were performed using MedCalc (MedCalc Software, Mariakerke, Belgium).

Results

[18F]Galacto-RGD uptake after MI

In vivo PET/CT imaging demonstrated clear [18 F]Galacto-RGD uptake in 5 (42%) patients within the area of infarction as determined by cardiac MRI and [13 N]NH₃ PET (Fig. 1). Note that in some patients, areas of uptake also extended to areas of myocardium adjacent to infarct zones (Fig. 2). The corresponding lesion/remote, lesion/blood, and lesion/liver ratios are reported in Fig. 3. Note also that in some patients, there was even slightly lower uptake in the infarct zone compared with normal myocardium resulting in negative lesion/remote ratios. There was no correlation between lesion/remote ratio and infarct-to-scan time (lesion/remote: r = -0.31, p = 0.33, Fig. 3D). As [18 F]Galacto-RGD shows a relatively high physiological uptake in the liver, lesion/liver ratios were low.

Correlation of [¹⁸F]Galacto-RGD uptake with infarct type and infarct size

The area of [18 F]Galacto-RGD uptake correlated significantly with the infarct size as determined by [13 N]NH $_3$ perfusion PET. Moreover, the intensity of [18 F]Galacto-RGD uptake measured as lesion/remote ratio correlated significantly with the infarct size as determined by [13 N]NH $_3$ PET. Note, however, that the correlation was only moderate, as in some patients an intense [18 F]Galacto-RGD uptake could be seen despite a relatively small infarct zone. No difference regarding [18 F]Galacto-RGD uptake was observed in STEMI vs. NSTEMI cases ($18.7 \pm 34.6\%$ vs. $19.4 \pm 43.0\%$, p = .97). Results are summarized in Fig. 4.

Correlation of [¹⁸F]Galacto-RGD uptake and blood flow

Based on the AHA 17-segment model, tracer uptake of [¹⁸F]Galacto-RGD and blood flow, as measured by [¹³N]NH₃, were correlated for each segment. A weak to moderate, but significant, inverse correlation of blood flow and [¹⁸F]Galacto-RGD uptake for all segments was measured (Fig. 5A). Note that areas of high [¹⁸F]Galacto-RGD uptake were also seen in areas with relatively normal or only slightly impaired blood flow as well. This is in line with the visual observation mentioned above, confirming that [¹⁸F]Galacto-RGD uptake could be measured not only within infarcted areas but also adjacent to infarcted areas in the border zone.

In a subgroup analysis, only areas of infarcted myocardium using a threshold of blood flow less than 0.5 ml/min/g were evaluated. In these areas, a substantially stronger and highly significant inverse correlation of blood flow and [¹⁸F]Galacto-RGD uptake (Fig. 5B) was found. This shows that [¹⁸F]Galacto-RGD uptake is not substantially biased by unspecific perfusion effects, as good uptake was notable also in segments with very little perfusion.

Discussion

This is the first study investigating the association between myocardial blood flow and $\alpha\nu\beta3$ integrin expression in patients after MI using [^{18}F]Galacto-RGD and [^{13}N]NH $_3$ PET, respectively. [^{18}F]Galacto-RGD uptake in and adjacent to areas of MI could be visualized and quantified in a subset of patients and significantly correlated with infarct size and impairment of myocardial blood flow. Thus, PET/CT imaging of $\alpha\nu\beta3$ integrin expression could represent a novel promising imaging approach for the evaluation of myocardial angiogenesis, which is potentially affecting left ventricular remodeling.



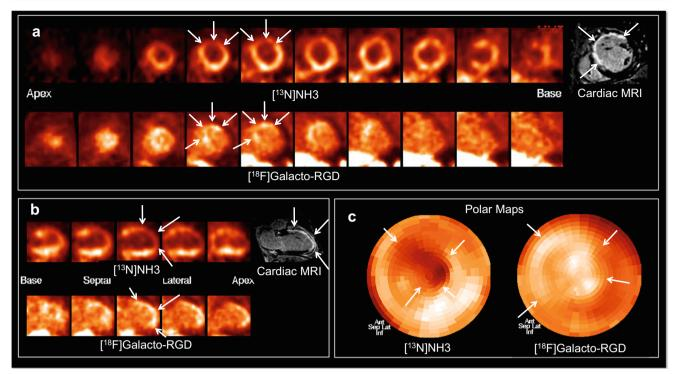

Fig. 2 Patterns of [¹⁸F]Galacto-RGD uptake in myocardial infarction. [¹³N]NH₃ and [¹⁸F]Galacto-RGD PET as well as late enhancement cardiac MRI is shown (A: short axis; B: vertical long axis; C: polar maps). A large area of infarction with predominantly transmural contrast enhancement is shown in cardiac MRI in the anterior and anteroseptal wall with severely impaired blood flow in [¹³N]NH₃ PET

(arrows). [18F]Galacto-RGD PET shows tracer uptake in the area of infarction; however, note that the tracer uptake also extends to areas adjacent to the infarcted areas into myocardium with normal or only slightly impaired blood flow (arrows), which is especially well demonstrated in the polar maps (C)

Patterns and intensity of [18F]Galacto-RGD uptake

While [18 F]Galacto-RGD has already extensively been evaluated for imaging $\alpha\nu\beta3$ expression in malignant lesions, studies with [18 F]Galacto-RGD and PET also indicated sufficient signal intensity for visualizing increased $\alpha\nu\beta3$ integrin expression in benign lesions such as chronic skin inflammation and

infarcted myocardium [20, 37]. Up to now, data on imaging of $\alpha v \beta 3$ after myocardial infarction is limited [18, 23].

This study demonstrates that $\alpha v \beta 3$ expression can be visualized and quantified by [18 F]Galacto-RGD PET in or adjacent to areas of myocardial infarction in humans. Previous preclinical data in a rat model of ischemia-reperfusion strongly suggest that the signal from [18 F]Galacto-RGD is specific

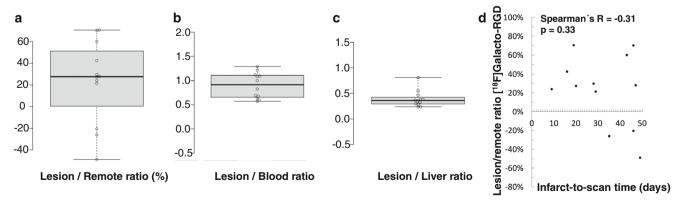

Fig. 3 Quantitative analysis of [¹⁸F]Galacto-RGD uptake. Box-and-whisker plots of [¹⁸F]Galacto-RGD uptake in infarct areas of all patients, depicted as lesion/remote-ratio (A), lesion/blood-ratio (B), and lesion/liver ratio (C). In 5 patients there was clear tracer uptake visible with a lesion/blood ratio of 1 or more. In the other patients, there was only little

tracer uptake, which in 3 patients was even lower than in normal myocardium. Note that lesion/liver ratios were relatively low due to physiologically pronounced liver uptake of [¹⁸F]Galacto-RGD. There was no correlation between [¹⁸F]Galacto-RGD lesion/remote-ration and infarctto-scan time (D)



Fig. 4 Correlation of [¹⁸F]Galacto-RGD uptake and infarct type/size. No difference in [18F]Galacto-RGD uptake depending on infarct type (STEMI vs. NSTEMI) was observed (A). Also, the correlations of the extent of [18F]Galacto-RGD uptake (B) and of the intensity of [¹⁸F]Galacto-RGD uptake (C) with the infarct area as determined by [13N]NH₃ perfusion PET are displayed. A significant correlation of both area and intensity of [18F]Galacto-RGD uptake with infarct size was found. However, the correlation was only moderate with single patients showing intense and/or extensive [18F]Galacto-RGD uptake despite a relatively small infarct size (arrow)

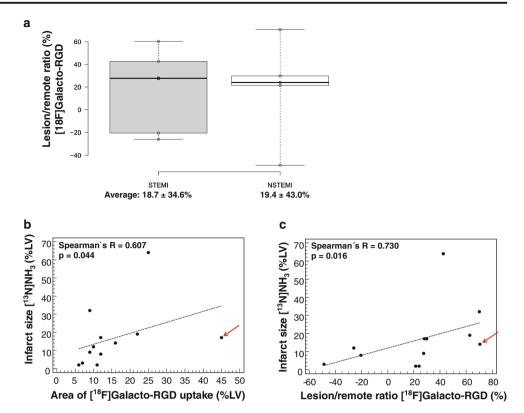

for $\alpha\nu\beta3$ expression and correlated with myocardial angiogenesis on a immunohistochemical level [20]. Moreover, it has been shown that [^{18}F]Galacto-RGD has a high affinity and selectivity for the $\alpha_{\nu}\beta_3$ integrin in vitro as well as receptor-type specific accumulation in vivo in $\alpha\nu\beta3$ integrin positive tumors preclinically and clinically [19, 27]. In

summary, these data suggest that the PET signal measured with [18 F]Galacto-RGD in our study represents myocardial $\alpha\nu\beta3$ expression. However, from the PET signal alone, it cannot be differentiated whether the signal derives predominantly from $\alpha\nu\beta3$ expressed on endothelial cells or from other structures involved in myocardial repair processes after acute

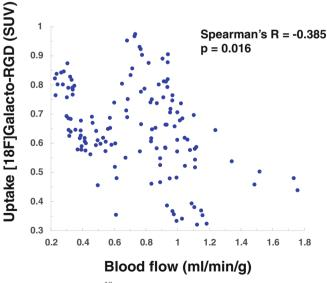

Fig. 5 Correlation of [¹⁸F]Galacto-RGD uptake and myocardial blood flow. Results are shown for all myocardial segments (17-segment model; A) and for the infarcted segments only (B, threshold below 0.5 ml/min/g). A significant but moderate inverse correlation of [¹⁸F]Galacto-RGD uptake and blood flow for all segments was measured. Note, however, that some segments showed intense [¹⁸F]Galacto-RGD

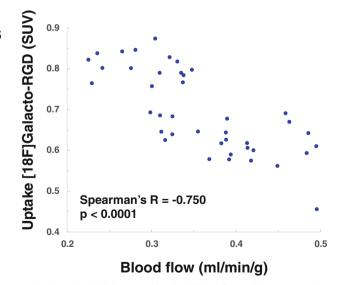

uptake but only slightly or no impaired blood flow. This corresponds to the visual analysis where [18F]Galacto-RGD uptake was seen not only within but also adjacent to areas of infarction in the border zone. When only looking at segments with infarction (B), the inverse correlation was more pronounced, which shows that uptake of [18F]Galacto-RGD was not dominated by unspecific perfusion effects



MI including macrophages or myocardial myofibroblasts. One study using the integrin $\alpha v \beta 3/\alpha v \beta 5$ specific SPECT tracer RIP has reported a predominant association of tracer uptake and myocardial myofibroblasts [38]. However, in a study using [¹⁸F]Galacto-RGD in a rat model of ischemia-reperfusion, tracer uptake was predominantly associated with endothelial cells and therefore myocardial angiogenesis [14]. In another study by Dobrucki et al., it has been demonstrated that angiogenesis in a rat model of infarction may not only be visualized by performing SPECT after the administration of a [^{99m}Tc]-labeled chelate-peptide conjugate containing an RGD motif; it has also been shown that the angiogenic response may be altered by the application of insulin-like growth factor-1 and then monitored using this imaging approach [31].

Furthermore, we observed an increased [18 F]Galacto-RGD uptake both in the center of the infarct and in the border zone. It has already been shown that there is an increased neoangiogenesis in the border zone of the infarct, which is associated with an increased $\alpha v \beta 3$ expression. This has been demonstrated in a study on a rat infarct model, where an increased CD31 expression in the infarct periphery was found together with an increased uptake of a [68 Ga]-labeled RGD PET tracer as a sign of increased $\alpha v \beta 3$ expression 4 weeks after infarct induction [21]. Furthermore, it has recently been shown that increased neoangiogenesis also occurs in the infarct center through the formation of new vessels sprouting from the endocardium [39].

These preclinical data support that also in the clinical setting, targeting of $\alpha v \beta 3$ expression by [^{18}F]Galacto-RGD might be an interesting surrogate parameter of ventricular angiogenesis and subsequent remodeling and could also be used for the evaluation or monitoring of new therapeutic approaches.

Correlation of [18F]Galacto-RGD uptake, blood flow, and infarct size

The relationship between ανβ3 expression and myocardial perfusion after myocardial infarction has not yet been sufficiently investigated. In this study, the tracer uptake of [18F]Galacto-RGD correlated moderately with infarct size and was more pronounced in areas with more restricted blood flow as quantified by [13N]NH₃ PET. Although the correlations found are only moderate, it should be noted that it was determined using Spearman's rank correlation coefficient, a test that is insensitive to outliers, and that a strong effect of this correlation can be assumed, which means that the correlation is highly likely to be relevant [36]. Therefore, these data suggest that the severity of MI is interconnected to the intensity of integrin αvβ3 expression about 3-4 weeks after MI. Moreover, [18F]Galacto-RGD uptake could also be seen adjacent to the infarcted areas in myocardial segments with no or only little impairment of blood flow. This suggests that myocardial $\alpha v\beta 3$ expression is not limited to the infarct zone itself but can also be found adjacent to it in the border zone. This supports the hypothesis that tracer uptake correlates with myocardial angiogenesis, which should be most pronounced in the border zone.

The finding that [18 F]Galacto-RGD uptake was even stronger inversely correlated to blood flow within the infarct zones themselves indicates that tracer uptake is not dominated by unspecific perfusion effects and strongly suggests specific tracer uptake. There is first evidence that increased $\alpha v \beta 3$ expression after MI is a favorable prognostic factor regarding LV remodeling [18], which we could not show in this feasibility study due to the small sample size.

We observed that the mean uptake of \$\int_1^{18}F\$\$ Galacto-RGD was several times lower than reported for αvβ3 integrin expressing tumors [28, 40, 41]. This can on the one hand be explained by biological phenomena, as preclinical data suggest that [18F]Galacto-RGD predominantly binds to endothelial cells after MI, which are of relatively low density, when compared with a tumor with integrin expression both on endothelial and tumor cells. On the other hand, physical factors might play a role as the volume of MI zones was smaller compared with most tumor lesions in the reported studies, which usually were larger than 20 mm in diameter. As the spatial resolution of PET is limited, spill-out to adjacent tissue with low tracer uptake artificially reduces the measured uptake in lesions smaller than $\sim 20-25$ mm, the so-called partial-volume effect. To improve uptake and target-to-background ratios, a potential solution might be tracer optimization by multimerization, which has been shown to increase signal intensity from $\alpha v \beta 3$ integrin expressing tissues [42, 43]. However, a comparison of various monomeric and multimeric integrin $\alpha v \beta 3$ imaging tracers from our group showed no significant differences concerning image contrast in a preclinical model of myocardial infarction [22].

Comparison to existing studies in humans

To date, there are only a limited number of studies on PET imaging of the $\alpha\nu\beta3$ integrin after myocardial infarction. In one study 27 patients (21 patients after STEMI and 7 patients with chronic coronary artery occlusion (CTO)) and 9 healthy subjects were examined using [18 F]-fluciclatide (another $\alpha\nu\beta3$ targeting tracer) PET/CT and MRI [18]. In line with our study, it was demonstrated that there is an increased $\alpha\nu\beta3$ integrin expression in the infarct area. Interestingly, an increased $\alpha\nu\beta3$ expression was associated with an improvement of wall motion. It was also shown that in patients with CTO no uptake was visible in old infarction scars and in healthy volunteers no myocardial uptake was detectable. A major difference to our study is that no information on perfusion was provided. Accordingly, the findings that integrin expression correlated inversely with blood flow and that



integrin expression was elevated in the perfused border zone are particularly new. In another study, 23 patients after myocardial infarction were examined with [68 Ga]-PRGD2, another $\alpha\nu\beta3$ integrin tracer, using PET/CT [23]. Similar to our study, an increased $\alpha\nu\beta3$ expression was found in the infarct area and integrin expression was elevated in the patient population up to 2.5 months after infarction.

Comparison to other imaging modalities

Concerning alternative modalities for molecular imaging of αvβ3 expression, SPECT imaging has already been used clinically in patients after MI, however has a lower sensitivity and limited resolution [32]. Concerning MRI, several preclinical studies reported the successful imaging of $\alpha v \beta 3$ integrin expression in atherosclerosis [44, 45]. The higher resolution of MRI combined with excellent soft tissue contrast surely is an advantage compared with PET. However, in MRI significantly higher amounts of contrast agents and probes have to be used compared with PET, which requires only the administration of probes in the microgram range. Therefore, side effects of most PET tracers are limited or not present at all. This facilitates translation of results of PET tracers into the clinical setting, as demonstrated for [18F]Galacto-RGD.

Study limitations

The main limitation of our study is the small patient population. However, this study was primarily focused on the aim to investigate the association of myocardial blood flow with ανβ3 expression in patients after MI and we were the first to describe the inverse relationship. Another general limitation is that the radiotracer [18F]Galacto-RGD exhibits a relatively high liver uptake. This may complicate the assessment of integrin expression in case of inferior wall infarctions. However, it has to be stressed that this uptake has to be classified as specific, because the comparison of different αvβ3-targeting tracers with different chemical structure, size, and also polarity showed that they all had an intensive liver uptake, which could be blocked effectively [42]. Finally, the variable timepoint of scanning after MI represents a limitation, which was mainly due to logistic reasons, as depending on the general state of the patients, the quite extensive imaging protocol could not be performed in all patients to the exactly same time after MI. On the other hand, in our patient cohort, which is concordant with the other $\alpha v \beta 3$ integrin PET imaging studies in patients after myocardial infarction [18, 23], there was no correlation between the time period of image acquisition after MI and [¹⁸F]Galacto-RGD uptake, so that timing seems to have only a minor impact at least in the first couple of weeks after infarction.

Conclusion

We demonstrate that [18 F]Galacto-RGD PET/CT allows the visualization and quantification of integrin $\alpha\nu\beta3$ expression in a subset of patients after MI and that $\alpha\nu\beta3$ expression is inversely correlated with myocardial blood flow in this scenario. Based on these promising results, further prospective studies are justified and warranted to test the clinical value of PET-based $\alpha\nu\beta3$ expression assessment as a prognostic marker for left ventricular remodeling and prognosis after MI. Combining the high sensitivity of PET with the excellent anatomical detail provided by CT or MRI in hybrid systems, this approach has the potential to map specific molecular signals of the myocardium with high accuracy [46].

Acknowledgments We thank Gitti Mackert, Coletta Kruschke, and Annemarie Aigner as well as the whole PET/CT team for assistance in PET and PET/CT imaging. We want to thank the radiopharmacy unit and cyclotron crew, especially Petra Watzlowik and Michael Herz for tracer preparation.

Funding Open Access funding enabled and organized by Projekt DEAL. This work was supported by EC-FP6-project DiMI (LSHBCT-2005-512146).

Compliance with ethical standards

Conflict of interest The authors declare that they have no conflict of interest.

Ethical approval All procedures performed in studies involving human participants were in accordance with the ethical standards of the institutional and/or national research committee and with the 1964 Helsinki declaration and its later amendments or comparable ethical standards.

Informed consent Informed consent was obtained from all individual participants included in the study.

Abbreviations PET, Positron emission tomography; SPECT, Single photon emission computed tomography; RGD, Arginine glycine aspartate; MI, Myocardial infarction; MRI, Magnetic resonance imaging; CT, Computed tomography; 3D, 3 dimensional; SUV, Standardized uptake value; ROI, Region of interest; TB, Target-to-background; SEM, Standard error of the mean

Open Access This article is licensed under a Creative Commons Attribution 4.0 International License, which permits use, sharing, adaptation, distribution and reproduction in any medium or format, as long as you give appropriate credit to the original author(s) and the source, provide a link to the Creative Commons licence, and indicate if changes were made. The images or other third party material in this article are included in the article's Creative Commons licence, unless indicated otherwise in a credit line to the material. If material is not included in the article's Creative Commons licence and your intended use is not permitted by



statutory regulation or exceeds the permitted use, you will need to obtain permission directly from the copyright holder. To view a copy of this licence, visit http://creativecommons.org/licenses/by/4.0/.

References

- Virmani R, Kolodgie FD, Burke AP, Farb A, Schwartz SM. Lessons from sudden coronary death: a comprehensive morphological classification scheme for atherosclerotic lesions. Arterioscler Thromb Vasc Biol. 2000;20:1262–75.
- Naghavi M, Libby P, Falk E, et al. From vulnerable plaque to vulnerable patient: a call for new definitions and risk assessment strategies: part I. Circulation. 2003;108:1664–72.
- Libby P. Inflammation in atherosclerosis. Nature. 2002;420:868– 74
- MacNeill BD, Jang IK, Bouma BE, et al. Focal and multi-focal plaque macrophage distributions in patients with acute and stable presentations of coronary artery disease. J Am Coll Cardiol. 2004;44:972–9.
- Mauriello A, Sangiorgi G, Fratoni S, et al. Diffuse and active inflammation occurs in both vulnerable and stable plaques of the entire coronary tree: a histopathologic study of patients dying of acute myocardial infarction. J Am Coll Cardiol. 2005;45:1585–93.
- Kolodgie FD, Gold HK, Burke AP, et al. Intraplaque hemorrhage and progression of coronary atheroma. N Engl J Med. 2003;349: 2316–25.
- Losordo DW, Dimmeler S. Therapeutic angiogenesis and vasculogenesis for ischemic disease: part II: cell-based therapies. Circulation. 2004;109:2692–7.
- Meloni M, Marchetti M, Garner K, et al. Local inhibition of microRNA-24 improves reparative angiogenesis and left ventricle remodeling and function in mice with myocardial infarction. Mol Ther. 2013;21:1390–402.
- Simons M, Annex BH, Laham RJ, et al. Pharmacological treatment of coronary artery disease with recombinant fibroblast growth factor-2: double-blind, randomized, controlled clinical trial. Circulation. 2002;105:788–93.
- Henry TD, Annex BH, McKendall GR, et al. The VIVA trial: vascular endothelial growth factor in ischemia for vascular angiogenesis. Circulation. 2003;107:1359

 –65.
- Varner JA, Cheresh DA. Tumor angiogenesis and the role of vascular cell integrin alphavbeta3. Important Adv Oncol. 1996:69–87.
- Verjans J, Wolters S, Laufer W, et al. Early molecular imaging of interstitial changes in patients after myocardial infarction: comparison with delayed contrast-enhanced magnetic resonance imaging. J Nucl Cardiol. 2010;17:1065–72.
- Meoli DF, Sadeghi MM, Krassilnikova S, et al. Noninvasive imaging of myocardial angiogenesis following experimental myocardial infarction. J Clin Invest. 2004;113:1684

 –91.
- Higuchi T, Bengel FM, Seidl S, et al. Assessment of alphavbeta3 integrin expression after myocardial infarction by positron emission tomography. Cardiovasc Res. 2008;78:395

 –403.
- Rasmussen T, Follin B, Kastrup J, et al. Angiogenesis PET tracer uptake ((68)Ga-NODAGA-E[(cRGDyK)](2)) in induced myocardial infarction and stromal cell treatment in Minipigs. Diagnostics (Basel). 2018;8.
- Sherif HM, Saraste A, Nekolla SG, et al. Molecular imaging of early alphaybeta3 integrin expression predicts long-term left-ventricle remodeling after myocardial infarction in rats. J Nucl Med. 2012;53:318–23.
- Cai M, Ren L, Yin X, et al. PET monitoring angiogenesis of infarcted myocardium after treatment with vascular endothelial growth factor and bone marrow mesenchymal stem cells. Amino Acids. 2016;48:811–20.

- Jenkins WS, Vesey AT, Stirrat C, et al. Cardiac alphaVbeta3 integrin expression following acute myocardial infarction in humans. Heart. 2017;103:607–15.
- Beer AJ, Haubner R, Sarbia M, et al. Positron emission tomography using [18F]Galacto-RGD identifies the level of integrin alpha(v)beta3 expression in man. Clin Cancer Res. 2006;12: 3942-9
- Makowski MR, Ebersberger U, Nekolla S, Schwaiger M. In vivo molecular imaging of angiogenesis, targeting alphavbeta3 integrin expression, in a patient after acute myocardial infarction. Eur Heart J. 2008;29:2201.
- Menichetti L, Kusmic C, Panetta D, et al. MicroPET/CT imaging of alphavbeta(3) integrin via a novel (6)(8)Ga-NOTA-RGD peptidomimetic conjugate in rat myocardial infarction. Eur J Nucl Med Mol Imaging. 2013;40:1265–74.
- Laitinen I, Notni J, Pohle K, et al. Comparison of cyclic RGD peptides for alphavbeta3 integrin detection in a rat model of myocardial infarction. EJNMMI Res. 2013;3:38.
- Sun Y, Zeng Y, Zhu Y, et al. Application of (68)Ga-PRGD2 PET/ CT for alphavbeta3-integrin imaging of myocardial infarction and stroke. Theranostics. 2014;4:778–86.
- Huang CC, Wei HJ, Lin KJ, et al. Multimodality noninvasive imaging for assessing therapeutic effects of exogenously transplanted cell aggregates capable of angiogenesis on acute myocardial infarction. Biomaterials. 2015;73:12–22.
- Hendrikx G, De Saint-Hubert M, Dijkgraaf I, et al. Molecular imaging of angiogenesis after myocardial infarction by (111)In-DTPA-cNGR and (99m)Tc-sestamibi dual-isotope myocardial SPECT. EJNMMI Res. 2015;5:2.
- Gronman M, Tarkia M, Kiviniemi T, et al. Imaging of alphavbeta3 integrin expression in experimental myocardial ischemia with [(68)Ga]NODAGA-RGD positron emission tomography. J Transl Med. 2017;15:144.
- Haubner R, Weber WA, Beer AJ, et al. Noninvasive visualization of the activated alphavbeta3 integrin in cancer patients by positron emission tomography and [18F]Galacto-RGD. PLoS Med. 2005;2: e70
- Beer AJ, Haubner R, Goebel M, et al. Biodistribution and pharmacokinetics of the alphavbeta3-selective tracer 18F-galacto-RGD in cancer patients. J Nucl Med. 2005;46:1333–41.
- Haubner R, Gratias R, Diefenbach B, Goodman SL, Jonczyk A, Kessler H. Structural and functional aspects of RGD-containing cyclic pentapeptides as highly potent and selective integrin alpha(v)beta(3) antagonists. J Am Chem Soc. 1996;118:7461–72.
- Beer AJ, Kessler H, Wester HJ, Schwaiger M. PET imaging of integrin alphaVbeta3 expression. Theranostics. 2011;1:48–57.
- Dobrucki LW, Tsutsumi Y, Kalinowski L, et al. Analysis of angiogenesis induced by local IGF-1 expression after myocardial infarction using microSPECT-CT imaging. J Mol Cell Cardiol. 2010;48: 1071–9.
- 32. Lee MS, Park HS, Lee BC, Jung JH, Yoo JS, Kim SE. Identification of angiogenesis rich-viable myocardium using RGD dimer based SPECT after myocardial infarction. Sci Rep. 2016;6:27520.
- Haubner R, Kuhnast B, Mang C, et al. [18F]Galacto-RGD: synthesis, radiolabeling, metabolic stability, and radiation dose estimates. Bioconjug Chem. 2004;15:61–9.
- Beer AJ, Haubner R, Wolf I, et al. PET-based human dosimetry of 18F-galacto-RGD, a new radiotracer for imaging alpha v beta3 expression. J Nucl Med. 2006;47:763–9.
- Nekolla SG, Miethaner C, Nguyen N, Ziegler SI, Schwaiger M. Reproducibility of polar map generation and assessment of defect severity and extent assessment in myocardial perfusion imaging using positron emission tomography. Eur J Nucl Med. 1998;25: 1313–21.
- 36. Cohen J. A power primer. Psychol Bull. 1992;112:155–9.



- Pichler BJ, Kneilling M, Haubner R, et al. Imaging of delayed-type hypersensitivity reaction by PET and 18F-galacto-RGD. J Nucl Med. 2005;46:184–9.
- van den Borne SW, Isobe S, Verjans JW, et al. Molecular imaging of interstitial alterations in remodeling myocardium after myocardial infarction. J Am Coll Cardiol. 2008;52:2017–28.
- Kobayashi K, Maeda K, Takefuji M, et al. Dynamics of angiogenesis in ischemic areas of the infarcted heart. Sci Rep. 2017;7:7156.
- Beer AJ, Niemeyer M, Carlsen J, et al. Patterns of alphavbeta3 expression in primary and metastatic human breast cancer as shown by 18F-Galacto-RGD PET. J Nucl Med. 2008;49:255–9.
- Beer AJ, Grosu AL, Carlsen J, et al. [18F]galacto-RGD positron emission tomography for imaging of alphavbeta3 expression on the neovasculature in patients with squamous cell carcinoma of the head and neck. Clin Cancer Res. 2007;13:6610–6.
- Notni J, Pohle K, Wester HJ. Be spoilt for choice with radiolabelled RGD peptides: preclinical evaluation of (6)(8)Ga-TRAP(RGD)(3). Nucl Med Biol. 2013;40:33–41.

- Thumshirn G, Hersel U, Goodman SL, Kessler H. Multimeric cyclic RGD peptides as potential tools for tumor targeting: solid-phase peptide synthesis and chemoselective oxime ligation. Chemistry. 2003;9:2717–25.
- Winter PM, Morawski AM, Caruthers SD, et al. Molecular imaging of angiogenesis in early-stage atherosclerosis with alpha(v)beta3integrin-targeted nanoparticles. Circulation. 2003;108:2270–4.
- Winter PM, Caruthers SD, Zhang H, Williams TA, Wickline SA, Lanza GM. Antiangiogenic synergism of integrin-targeted fumagillin nanoparticles and atorvastatin in atherosclerosis. J Am Coll Cardiol Img. 2008;1:624

 –34.
- Rischpler C, Nekolla SG, Dregely I, Schwaiger M. Hybrid PET/ MR imaging of the heart: potential, initial experiences, and future prospects. J Nucl Med. 2013;54:402–15.

Publisher's note Springer Nature remains neutral with regard to jurisdictional claims in published maps and institutional affiliations.

