TEST YOURSELF: QUESTION

Test yourself question: routine follow up after revision right total hip arthroplasty

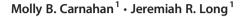

Published online: 13 April 2020 © ISS 2020

Question: Routine follow up after revision right total hip arthroplasty.

68-year-old female seen in the orthopedic clinic for routine follow up 6 weeks following a revision right total hip arthroplasty for polyethylene liner wear induced osteolysis. The patient was asymptomatic at time of her 6 week postoperative follow-up (Figs. 1, 2 and 3).

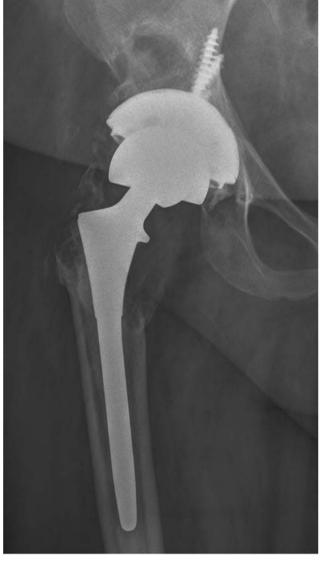

Fig. 1 AP radiograph of the right hip 6 weeks following revision total hip arthroplasty



- Molly B. Carnahan carnahan.molly@mayo.edu
- ¹ Department of Radiology, Mayo Clinic Arizona, 5777 E. Mayo Clinic Boulevard, Phoenix, AZ 85054, USA



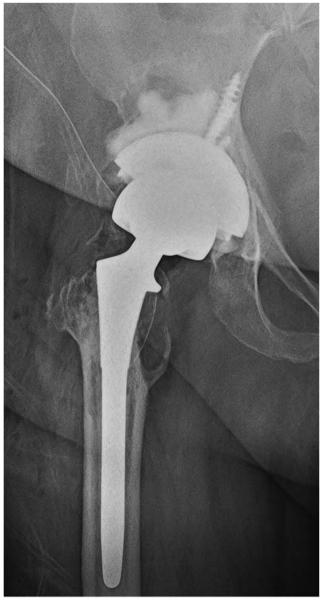

Fig. 2 AP radiograph of the right hip from 6 weeks earlier, immediately following revision total hip arthroplasty

Publisher's note Springer Nature remains neutral with regard to jurisdictional claims in published maps and institutional affiliations.

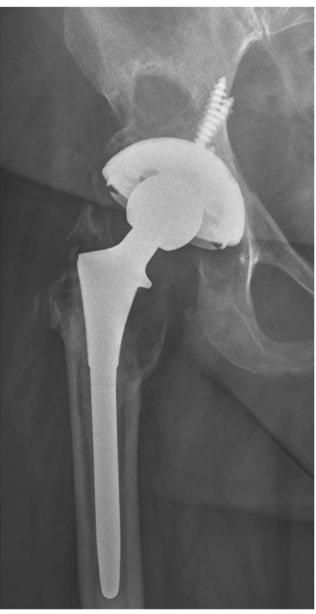

Fig. 3 AP radiograph of the right hip, pre-operatively