

## Acute posterior thigh pain in an athlete

Timothy Dickson<sup>1</sup>  · George Koulouris<sup>1</sup>

Published online: 1 October 2016  
© ISS 2016

### Question

40-year-old male athlete with left posterior thigh pain following running (Figs. 1, 2 and 3).

---

The diagnosis can be found at doi: [10.1007/s00256-016-2500-x](https://doi.org/10.1007/s00256-016-2500-x)

---

✉ Timothy Dickson  
timd@melbournradiology.com.au

<sup>1</sup> Melbourne Radiology Clinic, 3-6/100 Victoria Pde East,  
Melbourne, VIC 3002, Australia



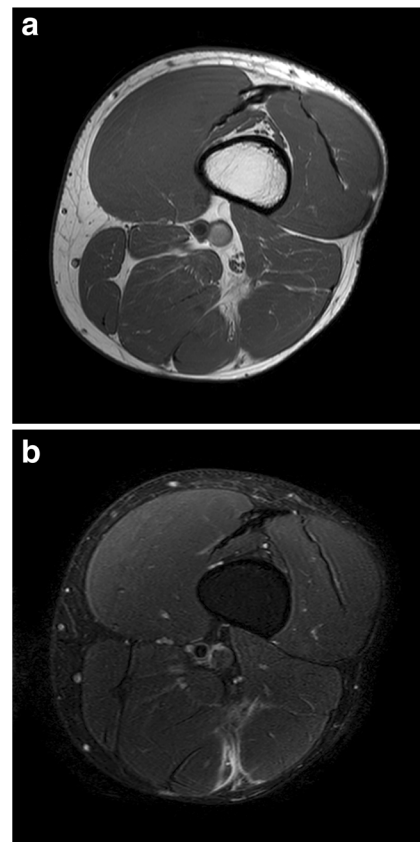

**Fig. 1** a Axial proton density (PD) images non-fat saturated and (b) fat saturated PD images through the distal third of the thigh/proximal popliteal fossa region



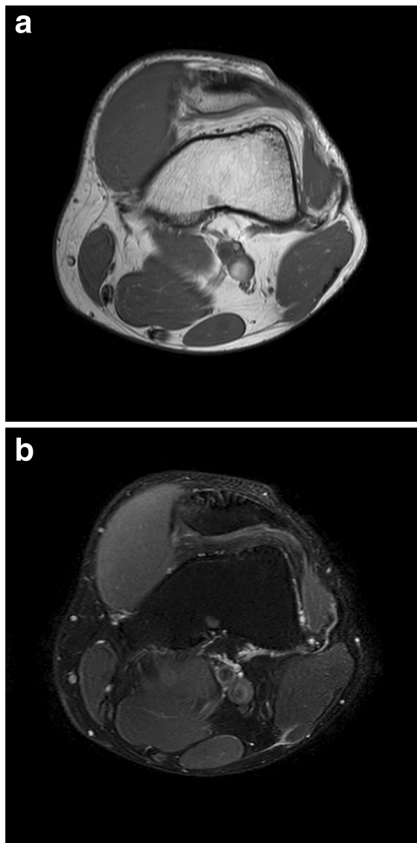

**Fig. 2** **a** Axial PD and **b** PD fat saturated through the distal third of the thigh/proximal popliteal fossa region



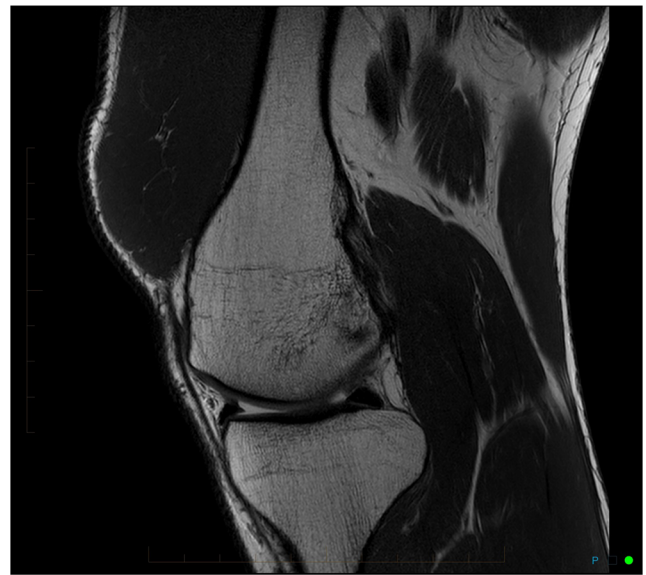

**Fig. 3** Sagittal proton density sequences through the popliteal fossa