

## Lateral Foot Pain

Hatice Tuba Sanal<sup>1</sup> · Lina Chen<sup>2</sup>

Published online: 3 June 2015  
© ISS 2015

### Question

11-year-old boy, playing football, lateral foot pain (Figs. 1, 2, 3 and 4).



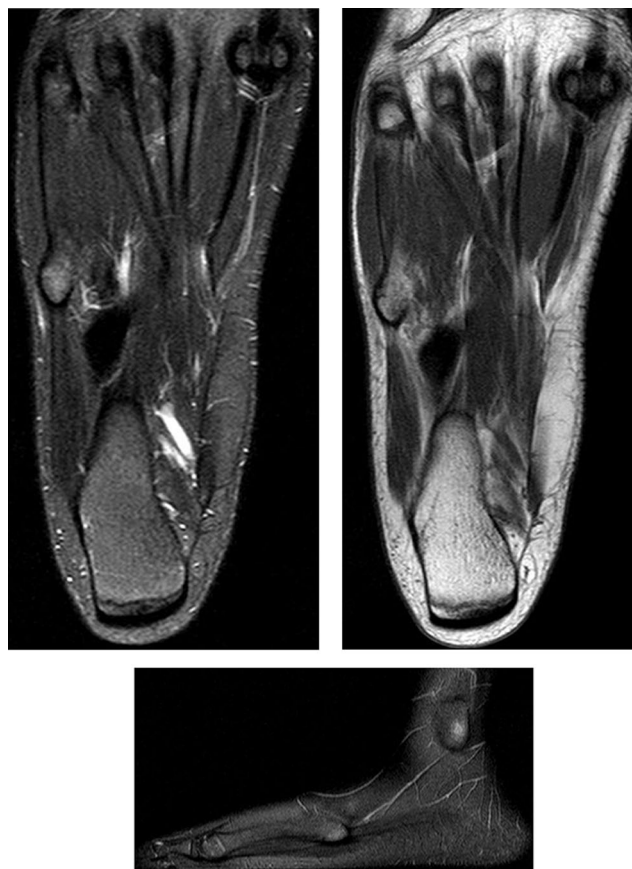

**Fig. 1-3** Axial and sagittal images of foot on FST2 and T1-weighted sequences

The diagnosis can be found at doi: [10.1007/s00256-015-2181-x](https://doi.org/10.1007/s00256-015-2181-x)

✉ Hatice Tuba Sanal  
tubasanal@gmail.com

<sup>1</sup> Department of Radiology, Gulhane Military Medical Academy, Ankara, Turkey

<sup>2</sup> Department of Radiology, University of Maryland School of Medicine, Baltimore, MD, USA



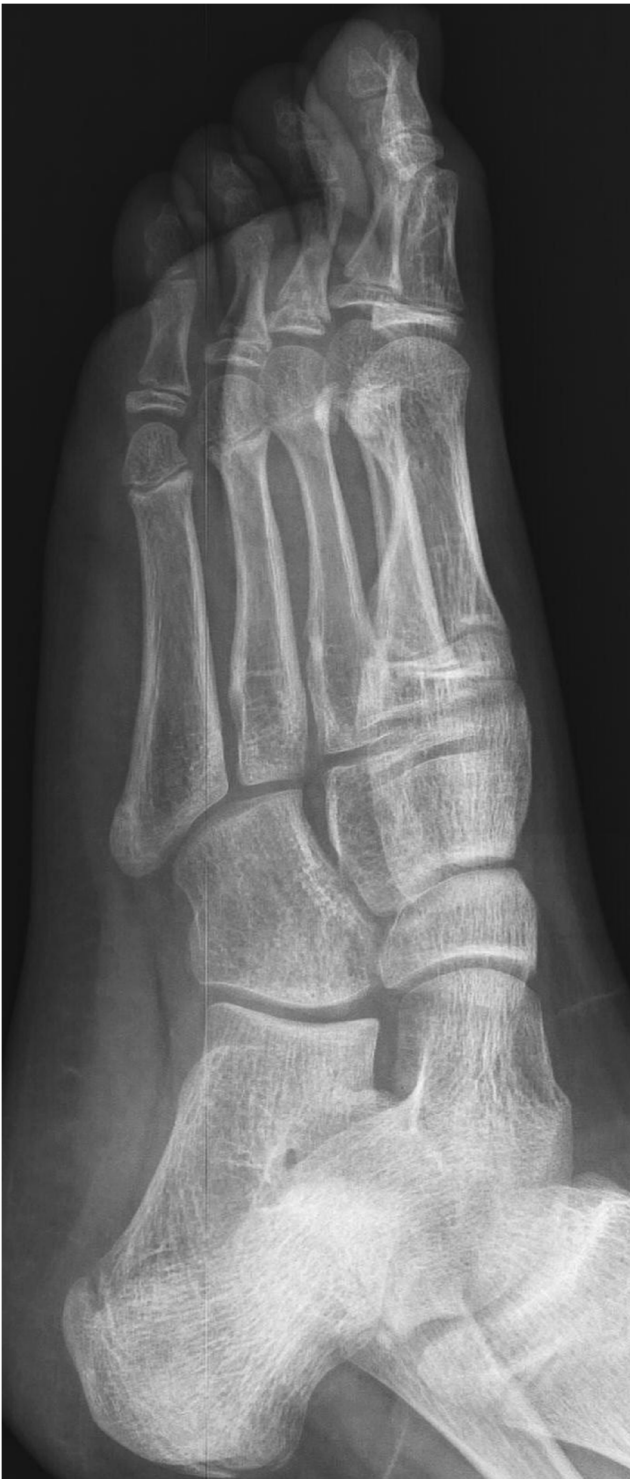

**Fig. 4** Lateral radiograph of the foot

**Conflict of interest** No conflict of interest.