

## Right thigh pain

J. Huynh · H. Obaid

Published online: 30 December 2014  
© ISS 2014

### Right thigh pain

#### History:

Seventy-one year old female presenting with long-standing non-traumatic mid-right thigh pain (Figs. 1 and 2).

**Fig. 1** Frontal radiographs of right hip and femur



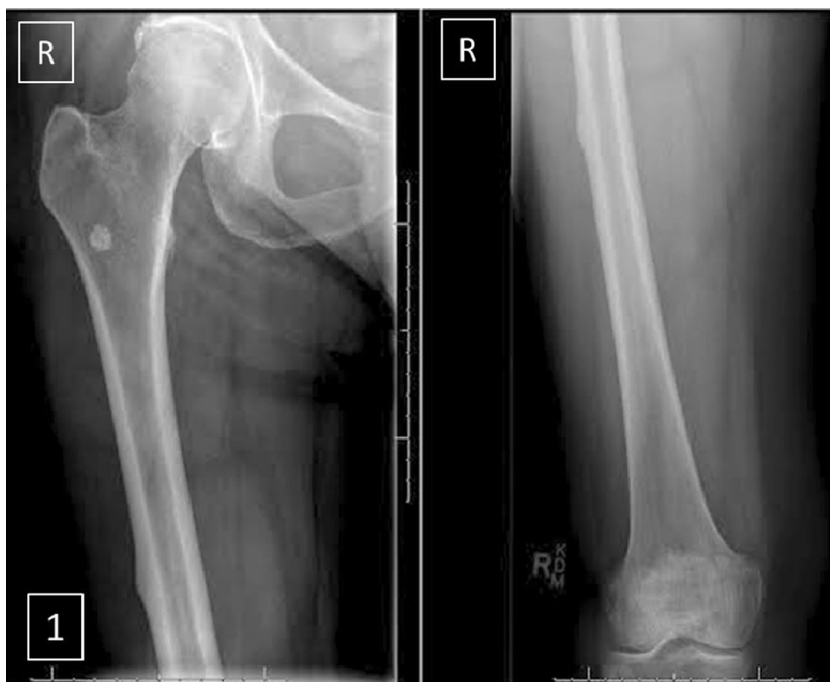

The diagnosis can be found at doi: [10.1007/s00256-014-2088-y](https://doi.org/10.1007/s00256-014-2088-y)

J. Huynh · H. Obaid  
Royal University Hospital, College of Medicine, University of  
Saskatchewan, 103 Hospital Drive, Saskatoon, SK, Canada

J. Huynh (✉)  
Royal University Hospital, 103 Hospital Drive, Saskatoon, SK,  
Canada  
e-mail: jah354@mail.usask.ca



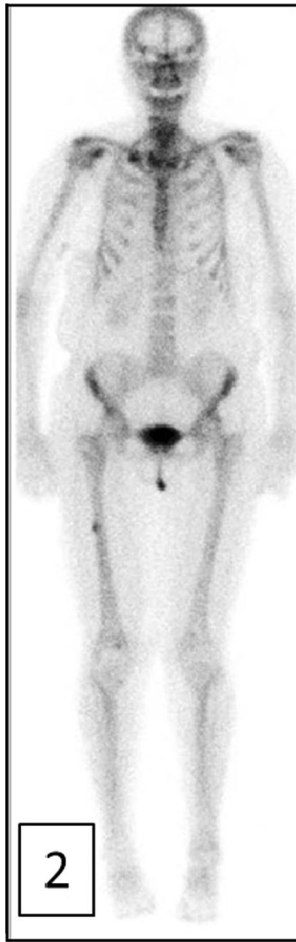

**Fig. 2** Anterior projection of patient's radioisotope bone scan